

Cavitary Lung Lesion in a Patient with Systemic Lupus Erythematosus: An Unusual Manifestation of Cytomegalovirus Pneumonia

Sihyung Park¹, Hang Jea Jang¹, Yang Wook Kim¹, Bong Soo Park¹, Hyun Kuk Kim¹, Jong Woon Song²,
Yeon Mi Kim³, Kyubok Jin¹

Departments of ¹Internal Medicine, ²Radiology, and ³Pathology, Inje University Haeundae Paik Hospital, Inje University College of Medicine, Busan, Korea

Cytomegalovirus (CMV), a member of the human herpesvirus group, causes severe disease in immunocompromised patients. In particular, CMV pneumonia can be a life-threatening disease to patients taking immunosuppressive drugs. The radiographic manifestations of CMV are variable and may consist of reticular or reticulonodular patterns, ground-glass opacities, air-space consolidations, or mixed patterns. A cavitary lesion in pneumonia associated with CMV infection is extremely rare. Herein we report on a case of CMV pneumonia which presented with a cavitary lesion and was treated successfully in a systemic lupus erythematosus patient who was taking immunosuppressive drugs. (*J Rheum Dis* 2015;22:387-390)

Key Words. Pneumonia, Cytomegalovirus, Systemic lupus erythematosus

INTRODUCTION

In connective tissue disease such as systemic lupus erythematosus (SLE) [1], infections are important causes of morbidity and mortality. These infections are related to the result of immune abnormalities, organ system manifestations associated with primary diseases, and its treatment [1]. Cytomegalovirus (CMV) infection is a kind of opportunistic infection in immunocompromised patients. CMV infection is defined as detection of virus by CMV antigenemia test or quantitative polymerase chain reaction (PCR) and intranuclear inclusions by histologic examination [2]. Among the CMV infection, CMV pneumonia is a life-threatening opportunistic infection which have the radiologic manifestations of various patterns. It is hard to distinguish such infections from other diseases by pulmonary symptoms. Therefore, the mortality of CMV pneumonia is still high due to delayed treatment. Herein, we report a case of SLE patient with cavitary CMV pneu-

monia and its successful treatment.

CASE REPORT

A 34-year-old woman visited our out-patients clinic with complaints of febrile sensation, cough and blood tinged sputum for four days. Three months ago, she had been diagnosed as having SLE complicated by lupus nephritis (World Health Organization class IV). Before her visit, she had been in stable conditions with taking low dose oral prednisolone and 1 g of mycophenolate mofetil for every day.

On her admission, her blood pressure was 90/60 mmHg, body temperature was 38.2°C, heart rate was 90 beats per minute; and respiratory rate was 22 breaths per minute. Physical examination revealed coarse breath sound on right upper lung field, and pale conjunctivae. Laboratory data showed a white blood cell count of 1,000/mm³ (neutrophil 80%), hemoglobin of 7.2 g/dL,

Received : January 22, 2015, **Revised :** (1st) February 26, 2015, (2nd) March 20, 2015, (3rd) March 23, 2015, **Accepted :** March 23, 2015

Corresponding to : Kyubok Jin, Department of Internal Medicine, Inje University Haeundae Paik Hospital, Inje University College of Medicine, 875 Haeun-daero, Haeundae-gu, Busan 48108, Korea. E-mail : mdjin922@gmail.com

pISSN: 2093-940X, eISSN: 2233-4718

Copyright © 2015 by The Korean College of Rheumatology. All rights reserved.

This is a Free Access article, which permits unrestricted non-commercial use, distribution, and reproduction in any medium, provided the original work is properly cited.

hematocrit of 21.9%, platelet count of 103,000/mm³, blood urea nitrogen of 28.0 mg/dL, serum creatinine of 1.66 mg/dL, and serum albumin of 2.6 g/dL. The level of C-reactive protein (CRP) was 0.3 mg/dL. The titers of lupus activity factors had improved (37.9 to 103.5 mg/dL for C3, 8.9 to 24.4 mg/dL for C4 and 126.30 to 0.60 IU/mL for anti-dsDNA antibody by immunoradiometric assay [reference range <5.30 IU/mL]), and proteinuria also improved from 11.6 to 1.2 using by spot urine protein to creatinine ratio. A chest X-ray showed a new cavitary lesion in right upper lung field compared to her prior chest X-ray done 2 weeks earlier (Figure 1). Computed tomography (CT) of the chest revealed a cavitary lesion

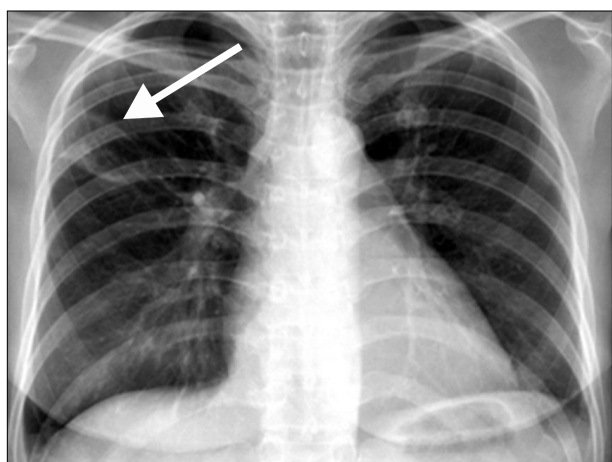

Figure 1. Chest plain radiography shows a large cavitary mass like lesion in the right upper lung field (arrow).

with 40×30×40 mm in sized and 7 mm in thickness (Figure 2). Blood, urine, and sputum cultures for bacteria were negative. Tests for *Mycobacterium tuberculosis* were negative including QuantiFERON-TB (Cellestis Limited, Chadstone, Vic, Australia) test. Fungal tests and anti-neutrophil cytoplasm antibody were also negative. Viral tests were negative including CMV immunoglobulin (Ig)M. However, CMV antigenemia test (pp65Ag) and serum CMV PCR were positive (above 100 cells/200,000 leukocytes and 657,641 copies/mL, respectively). CT-guided transthoracic needle biopsy (TNB) was performed to obtain tissue confirmation. Histopathologic findings revealed multiple intranuclear inclusions in the pneumo-

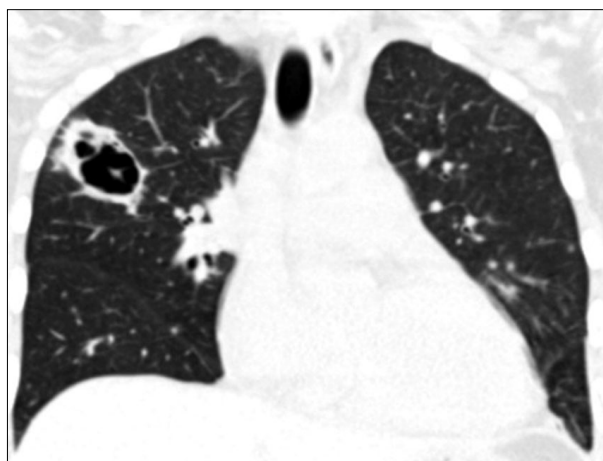

Figure 2. Chest computed tomography with coronal re-formatted image shows a large cavitary mass like lesion in the right upper lobe.

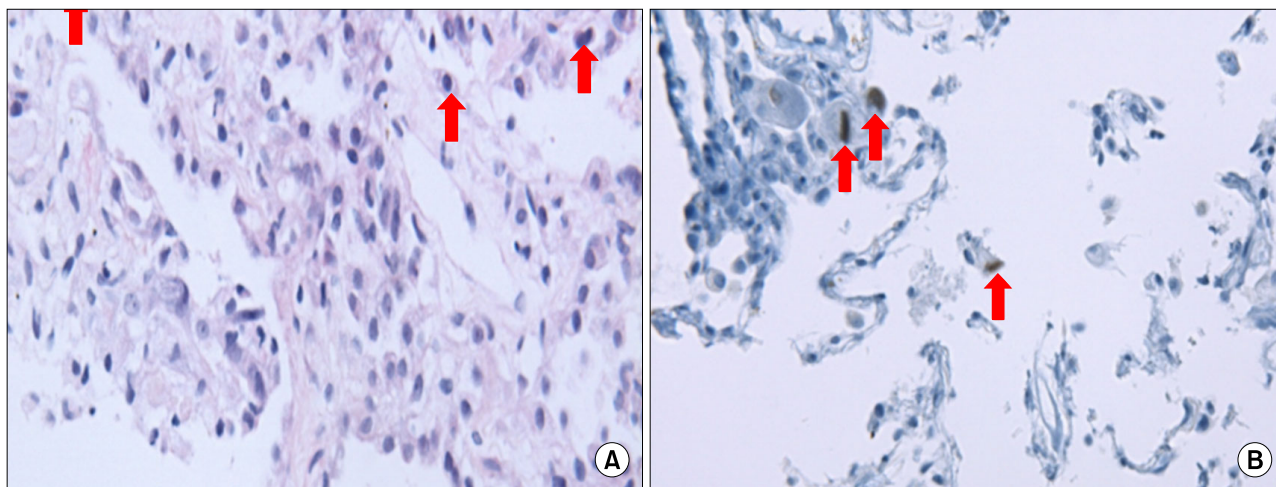

Figure 3. (A) The irregularly dilated alveoli showed mononuclear inflammatory cell infiltration in the interstitium and multiple intranuclear cytomegalovirus inclusions in the alveolar pneumonocytes (arrows) (H&E, ×400). (B) Immunohistochemistry (IHC) with anti-cytomegalovirus (CMV) confirmed the CMV infected pneumonocytes with intranuclear inclusions (arrows) (IHC, ×400).

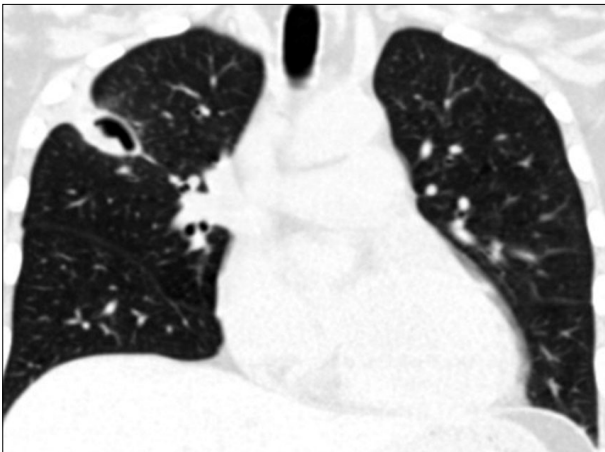

Figure 4. After treatment of cytomegalovirus pneumonia, the size of cavitary lung lesion was decreased.

nocytes (Figure 3A), and these inclusions showed positive reactions for CMV by immunohistochemistry (Figure 3B). Her treatment with reduction immunosuppressive drugs and administration of ganciclovir resulted in clinical improvement. Thereafter, cavitary lung lesion and pneumonia gradually subsided (Figure 4).

DISCUSSION

A major biological characteristic of CMV is its ability to become latent in the human host, with the potential for reactivation when a human is in an immunocompromised state, such as occurs with AIDS, immunosuppressive medication. Commonly, CMV is not thought to be the underlying cause of the cavitary lung lesions. Most of CMV pneumonias have ground-glass opacities, dense consolidation, and poorly defined nodular patterns on chest CT [3]. Cavitary lesions are more common in lung cancer, tuberculosis, pulmonary abscess, fungus and Wegener's granulomatosis than CMV pneumonia. One traditional method used to classify cavitary lesions is wall thickness. Cavities with a maximum wall thickness of 4 mm or less are usually nonmalignant and more than 15 mm are usually malignant [4]. In this case, the patient had weak evidences of inflammatory reactions in terms of CRP level and lupus disease activity despite fever. Other tests for infection were all negative. The radiologic finding was not correlated to usual manifestation of CMV pneumonia even though CMV infection was confirmed. Also, malignancy should be excluded. There are only few reports about cavitary CMV pneumonia. In USA, there were two

case reports of cavitary pneumonia caused by acute CMV infection (positive CMV IgM) in SLE patients which presented with typical radiologic manifestation of CMV pneumonia and confirmed by wedge resection [5]. A case showed single cavitary lesion without fever and diagnosed by transbronchial lung biopsy (TBLB) [6]. In Japan, a SLE patient with single cavitary lesion was diagnosed by CMV antigenemia only [7]. Another SLE patient combined usual manifestation image was diagnosed by TBLB and CMV antigenemia and treated with additional γ -globulin [8]. In Korea, a SLE patient had usual image patterns and confirmed by open lung biopsy with positive CMV IgM [9]. Another SLE patient had also usual image patterns and confirmed by CMV PCR, TBLB and bronchoalveolar lavage [10]. When comparing with others, this SLE patient was confirmed by CT guided TNB and showed single cavitary lesion without other usual manifestations. She had improved by reduction of immunosuppressive drug and injection of ganciclovir without γ -globulin. Serologic confirmation is crucial to the diagnosis of CMV infection. Pathologic confirmation is much important to the diagnosis of CMV pneumonia. The radiographic appearance can sometimes be useful to differentiate among a broad spectrum of etiologies but should be combined with other data to obtain an accurate diagnosis. In that point, our patient got a final diagnosis properly by serologic and pathologic methods. By doing this, she could have a good prognosis with CMV pneumonia.

SUMMARY

We think this case is very rare case report in SLE patient with CMV pneumonia with cavitary lesions in Korea. We wish to share our experience which cavitary lung lesion as an unusual presentation with CMV pneumonia confirmed by CT guided lung biopsy and treated promptly and properly showing good prognosis. It should be recognized that CMV pneumonia can presented with cavitary lesions in the lungs of immunocompromised hosts such as patients who are taking immunosuppressive drugs.

CONFLICT OF INTEREST

No potential conflict of interest relevant to this article was reported.

REFERENCES

1. Juárez M, Mischia R, Alarcón GS. Infections in systemic connective tissue diseases: systemic lupus erythematosus, scleroderma, and polymyositis/dermatomyositis. *Rheum Dis Clin North Am* 2003;29:163-84.
2. Leland DS, Emanuel D. Laboratory diagnosis of viral infections of the lung. *Semin Respir Infect* 1995;10:189-98.
3. Kang EY, Patz EF Jr, Müller NL. Cytomegalovirus pneumonia in transplant patients: CT findings. *J Comput Assist Tomogr* 1996;20:295-9.
4. Gadkowski LB, Stout JE. Cavitory pulmonary disease. *Clin Microbiol Rev* 2008;21:305-33.
5. Najjar M, Siddiqui AK, Rossoff L, Cohen RI. Cavitory lung masses in SLE patients: an unusual manifestation of CMV infection. *Eur Respir J* 2004;24:182-4.
6. Karakelides H, Aubry MC, Ryu JH. Cytomegalovirus pneumonia mimicking lung cancer in an immunocompetent host. *Mayo Clin Proc* 2003;78:488-90.
7. Katagiri A, Ando T, Kon T, Yamada M, Iida N, Takasaki Y. Cavitory lung lesion in a patient with systemic lupus erythematosus: an unusual manifestation of cytomegalovirus pneumonitis. *Mod Rheumatol* 2008;18:285-9.
8. Azuma N, Hashimoto N, Yasumitsu A, Fukuoka K, Yokoyama K, Sawada H, et al. CMV infection presenting as a cavitory lung lesion in a patient with systemic lupus erythematosus receiving immunosuppressive therapy. *Intern Med* 2009;48:2145-9.
9. Lee DH, Kim JW, Shin DH, Oh MD, Song YW, Choi KW, et al. A case of cytomegalovirus pneumonitis in a patient with systemic lupus erythematosus. *Korean J Med* 1999;56:103-7.
10. Han SH, Sohn YJ, Park MA, Lee S, Ryu SH, Lim TH, et al. A case of cytomegalovirus pneumonia and retinitis in a patient with systemic lupus erythematosus. *J Korean Rheum Assoc* 2003;10:456-61.