ORIGINAL ARTICLE

# Prospective, Randomized Study of Ropivacaine Wound Infusion Versus Intrathecal Morphine With Intravenous Fentanyl for Analgesia in Living Donors for Liver Transplantation

Sang Hyun Lee,<sup>1,3</sup> Mi Sook Gwak,<sup>1</sup> Soo Joo Choi,<sup>1</sup> Hui Gyeong Park,<sup>1</sup> Gaab Soo Kim,<sup>1</sup> Myung Hee Kim,<sup>1</sup> Hyun Joo Ahn,<sup>1</sup> Jieae Kim,<sup>1</sup> Choon Hyuck Kwon,<sup>2</sup> and Tae Seok Kim<sup>4</sup> Departments of <sup>1</sup>Anesthesiology and Pain Medicine and <sup>2</sup>Surgery, Samsung Medical Center, Sungkyunkwan University School of Medicine, Seoul, Republic of Korea; <sup>3</sup>Department of Anesthesiology and Pain Medicine, Dongtan Sacred Heart Hospital, Hallym University College of Medicine, Hwasung City, Republic of Korea; and <sup>4</sup>Department of Surgery, Uljeongbu St. Mary's Hospital, Catholic University of Korea, Seoul, Republic of Korea

Postoperative analgesia and care for living liver donors have become particular interests for clinicians as the use of living donor liver transplantation has increased. Local anesthetic-based analgesia has been known to provide effective pain control. In this prospective, randomized study, we compared the postoperative analgesic efficacy of local anesthetic-based analgesia (PainBuster) with the efficacy of opioid-based analgesia [intrathecal morphine (ITM) with intravenous (IV) fentanyl] in liver donors. Forty adult donors were randomly allocated to 1 of 2 groups: an ITM/IV fentanyl group (n = 21) and a Pain-Buster group (n = 19). Donors in the PainBuster group received 0.5% ropivacaine via a multi-orifice catheter (ON-Q Pain-Buster) placed at the wound. Donors in the ITM/IV fentanyl group received ITM sulfate (400 µg) preoperatively and a continuous IV fentanyl infusion postoperatively. A visual analogue scale (VAS) at rest and with coughing and rescue IV fentanyl and meperidine consumption were assessed for 72 hours after the operation. Side effects, including sedation, dizziness, nausea, vomiting, pruritus, respiratory depression, wound seroma or hematoma, and the first time to flatus, were recorded. The VAS score at rest during the first 12 postoperative hours was significantly lower for the ITM/IV fentanyl group. At other times, the VAS scores were comparable between the groups. In the PainBuster group, rescue IV fentanyl and meperidine use was significantly reduced 24 to 48 hours and 48 to 72 hours after surgery in comparison with the first 24 postoperative hours. The time to first flatus was significantly reduced in the PainBuster group. There were no differences in side effects. In conclusion, analgesia was more satisfactory with ITM/IV fentanyl versus PainBuster during the first 12 hours after surgery, but they became comparable thereafter, with a shortened bowel recovery time in the PainBuster group. The concurrent use of ITM with PainBuster may be considered in a future investigation. Liver Transpl 19:1036-1045, 2013. © 2013 AASLD.

Received March 24, 2013; accepted May 30, 2013.

Substantial advances in the medical and surgical management of living donors for liver transplantation have provided an alternative source of livers to meet the increasing demand for liver transplantation.<sup>1-5</sup> In

some Asian countries such as South Korea, living donor liver transplantation predominates over deceased donor liver transplantation.<sup>6-9</sup> Donors are previously healthy individuals who have volunteered

Abbreviations: CONSORT, Consolidated Standards of Reporting Trials; ERAS, enhanced recovery after surgery; ITM, intrathecal morphine; IV, intravenous; PCA, patient-controlled analgesia; VAS, visual analogue scale.

This study received no grant or financial support, and the authors have no conflict of interests to disclose.

Address reprint requests to Soo Joo Choi, M.D., Ph.D., Department of Anesthesiology and Pain Medicine, Samsung Medical Center, Sungkyunkwan University School of Medicine, Seoul, Republic of Korea. Telephone: +82-2-3410-2470; FAX: +82-2-3410-0361; E-mail: sjoo.choi@samsung.com

DOI 10.1002/lt.23691

View this article online at wileyonlinelibrary.com.

LIVER TRANSPLANTATION.DOI 10.1002/It. Published on behalf of the American Association for the Study of Liver Diseases

to participate in this major surgery out of altruistic motivations. They have high expectations for a fast recovery and are less tolerant of postoperative pain; therefore, their goodwill and spontaneous participation need to be energized throughout the perioperative period by the provision of adequate analgesia, by the achievement of a safe and fast recovery, and by the restoration of normal physiological function and psychological stability. Postoperative pain can disrupt normal physical and psychological activity, so providing effective postoperative analgesia is a major area for the enhanced recovery of donors.<sup>3,10,11</sup>

Postoperative analgesia has been accomplished via several modalities, including epidural analgesia,12,13 a single dose of intrathecal morphine (ITM) with intravenous (IV) patient-controlled analgesia (PCA), and IV PCA alone.<sup>14</sup> However, because the extensive right hepatectomy of the donor surgery can be accompanied by transient postoperative hepatic dysfunction, decreased hepatic metabolism, delayed excretion of drugs, and coagulopathy, an alternative analgesic method that could further ensure patients' safety against potential side effects is desirable.<sup>15</sup> Patientcontrolled epidural analgesia can provide excellent analgesia but requires extreme caution against the possible risk of epidural hematoma because a transient coagulopathy can ensue after the liver resection.<sup>12,13,16</sup> According to Ko et al.,<sup>17</sup> ITM is a safe and potent alternative analgesic method, but caution is required for prolonged respiratory depression, postoperative nausea and vomiting, and pruritus. IV PCA alone can be instituted for pain control but may cause the systemic side effects of opioids if it is used as much as required for adequate analgesia.<sup>18</sup>

A continuous wound infusion of local anesthetics has been investigated as a potential alternative to regional or systemic analgesia in colorectal surgery and orthostatic spine and joint replacement surgery.<sup>19-21</sup> Local anesthetics exert analgesia via a reversible block of action potential propagation in axons by preventing the entry of sodium or via a block of the postsynaptic ionotropic receptor function in the spinal cord by extracellular receptor-activated kinase.<sup>22</sup> A continuous infusion of local anesthetics can be used to treat acute postoperative pain and prevent the development of nociceptive or neuropathic pain.<sup>22</sup> Some previous studies did not convey consistency in the analgesic effect, partly because the catheter was not placed at the target plane of nocireceptors and innervations.<sup>23</sup> However, with the successful target placement of the catheter, continuous local anesthetics at the wound have been reported to provide effective analgesia with less systemic opioid consumption and fewer side effects.<sup>19</sup> The use of this technique in open hepatic surgery was studied in 2 randomized controlled trials, and it was considered an effective analgesic method (diminishing the need for opioids) and a clinically acceptable alternative to epidural analgesia.<sup>24,25</sup>

We hypothesized that a continuous infusion of a local anesthetic might also be considered as an alter-

native way of managing postoperative pain in liver donors. In the face of altered hepatic function, this local anesthetic-based analgesia method might facilitate safe and effective analgesia at the wound and reduce systemic drug administration.

In this prospective, randomized study, we compared the efficacy and safety of 2 different analgesic regimens: a continuous wound infusion of 0.5% ropivacaine (local anesthetic-based analgesia) and singledose ITM with IV fentanyl (opioid-based analgesia), which is our institution's current pain management protocol.

#### PATIENTS AND METHODS

The institutional review board approved this study, and all donors provided written informed consent. This randomized controlled trial conformed to the Consolidated Standards of Reporting Trials (CONSORT) guidelines with a CONSORT checklist and a diagram (Fig. 1). It was registered with the Australian New Zealand Clinical Trial Registry (ACTRN12612000530820). Forty-five adults, 18 to 60 years old, who were undergoing right hepatectomy were enrolled and randomly allocated via computer-generated randomization (Research Randomizer) to 1 of 2 groups: an ITM/IV fentanyl group or a PainBuster group. The ITM/IV fentanyl group received a single preoperative dose of ITM (400  $\mu$ g) and a continuous postoperative infusion of IV fentanyl. The PainBuster group received ropivacaine wound infusion at the end of surgery.

The exclusion criteria were bleeding diathesis, neurological dysfunction (a preexisting lower limb neurological deficit), recent systemic or local infections, a history of drug use, and treatment with opioids due to chronic pain.

Anesthesia monitoring included electrocardiography; radial arterial and central pressure monitoring (via an internal jugular catheter); pulse oximetry; capnography; urine output, neuromuscular blockade, and esophageal core temperature measurements. Premedications were not given to the donors. Anesthesia was induced with thiopental sodium (5 mg/kg), remifentanil (0.1 µg/kg/minute), sevoflurane, and vecuronium (0.15 mg/kg). Anesthesia was maintained with isoflurane (1 MAC) in oxygen (inspired oxygen fraction = 0.5) and with remifertanil (0.02-0.2  $\mu$ g/kg/minute) through an infusion pump. Additional vecuronium was administered as appropriate. Ventilation was controlled with a tidal volume of 6 to 8 mL/kg, and the respiratory rate (8-10/minute) was adjusted to maintain an end tidal carbon dioxide pressure of 35 to 40 mm Hg. Intraoperative normothermia was maintained by means of a warm blanket, a humidifier, and warm IV fluids. Anesthetic drugs were titrated to maintain the intraoperative blood pressure and heart rate within 20% of the preoperative values. Hypotension was defined as a decrease in the systolic arterial blood pressure > 30% of the baseline value and was treated with volume replacement or IV ephedrine (5 mg) as necessary. Bradycardia (<50 bpm) was treated with

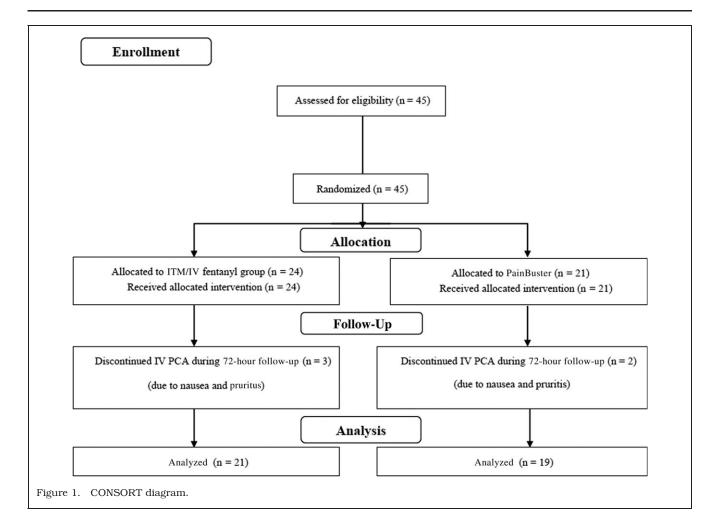

0.5 mg of atropine if it was needed. All operations were performed by the same surgical team. The surgical incision was made along the right subcostal area with a medial extension to the xiphoid process (a J-shaped or hockey stick–shaped incision; Fig. 2).<sup>26,27</sup>

In the ITM/IV fentanyl group, before the induction of anesthesia, an intrathecal injection of morphine sulfate (400  $\mu$ g in 4 mL of a preservative-free 0.9% saline solution) was made at the L3-L4 or L4-L5 level with a 27-gauge Whitacre spinal needle. At the end of surgery, a continuous IV fentanyl infusion (1500  $\mu$ g of fentanyl in 100 mL of normal saline) was side-connected to the donor's IV line to deliver fentanyl at 1 mL/hour.

In the PainBuster group, 2 soaker catheters [10-in., 20-gauge, multiholed ON-Q PainBuster (PS12507), I-Flow Corp., Lake Forest, CA] were inserted just before the closure of the peritoneal membrane. The catheters were inserted via the Seldinger method with introducing needles and were located in the space along 2 surgical margins (subcostal and midline); the catheters were placed between the internal oblique and transversalis fascia on the lateral side of the abdomen and in the preperitoneal plane at the midline (Fig. 2). An anesthesiologist prepared the elastomeric pump [ON-Q PainBuster (PS12507I), I-Flow], which was preset to

deliver 300 mL of 0.5% ropivacaine at a constant rate of 4 mL/hour for 72 hours [infusion pressure = 10 psi (corresponding to 517 mm Hg)]. After the placement of the catheter, a bolus dose of 0.75% ropivacaine (10 mL) was given, and the prefilled elastomeric pump was connected. Thereafter, the surgeon closed the fascia layer and skin, secured the infusion catheters to the skin, and fixed them with a transparent dressing.

After the operation, all donors were transferred to the postanesthesia care unit. They were monitored for the assessment of pain, nausea or vomiting, and surgical bleeding. Oxygen (5 L/minute) was provided to all donors via a facial mask for at least 24 hours after surgery. A visual analogue scale (VAS; 0-100) at rest and with coughing was used for donor pain assessment 4, 8, 12, 24, 48, and 72 hours after surgery. The respiratory rate, saturation of peripheral oxygen, sedation, dizziness, nausea, vomiting, and pruritus were assessed.

In both groups, for rescue analgesic purposes, a 15- $\mu$ g bolus of IV fentanyl was set to be delivered with a 15-minute lockout time for all donors. Rescue IV demerol (0.5 mg/kg) was administered if the VAS score was >50 despite rescue IV fentanyl administration. Rescue IV opioid consumption was assessed 24, 48, and 72 hours after surgery.

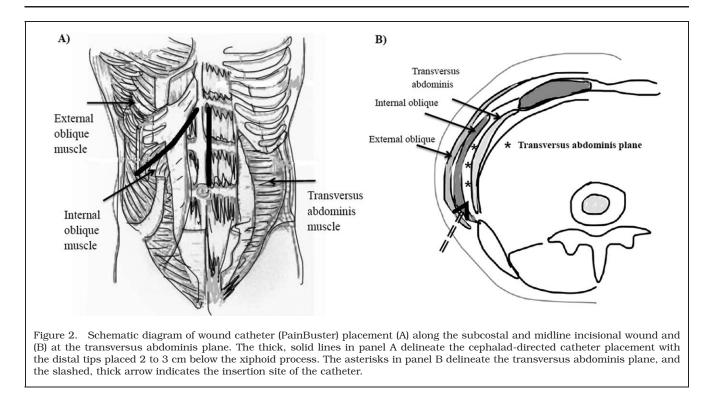

The functional vital capacity and the forced expiratory volume in 1 second were measured with a portable spirometer (Micro, Micro Medical, Ltd., Rochester, United Kingdom) before surgery and on the first 3 postoperative days.

Wound complications, including hematoma, seroma, and wound discharge, were assessed. Occurrences of nausea and vomiting requiring IV ondansetron (4 mg), dizziness, headache, pruritus, atelectasis, backache, and postoperative ileus were counted. Sedation was assessed on a 5-point scale [(1) completely awake with eyes open, (2) drowsy, (3) dozing, (4) mostly sleeping, and (5) not responding]. The rescue medications were IV diphenhydramine (25 mg) every 8 hours on pruritus and IV ondansetron (4 mg) every 8 hours for nausea.

The total liver volume, graft volume, remnant liver volume, surgical and anesthetic times, time to extubation from the end of surgery, first time to flatus, amounts of administered fluids, estimated blood loss, urine output, infused doses of remifentanil, postoperative hospital stay, and donor satisfaction scores were investigated. Aspartate aminotransferase, alanine aminotransferase, and total bilirubin levels and prothrombin times (international normalized ratios) were analyzed immediately after the operation and on postoperative days 1 to 3.

The primary outcome was the VAS score at rest and with coughing. The secondary outcome measure was opioid consumption. We did not find any previous studies comparing PainBuster to ITM/IV fentanyl that were suitable for sample size calculations for this study. Therefore, the sample size was analyzed on the basis of a study comparing ITM/IV fentanyl PCA to IV fentanyl PCA alone in living liver donors<sup>17</sup> with a

power of 80% and a type I error of 5%, and the size was calculated to be 16 donors per group to detect a between-group VAS difference of 20 (with a standard deviation of 20) 48 hours after the operation. We decided to enroll at least 19 donors per group in this study in anticipation of a 20% dropout rate during the postoperative follow-up.

The normality of the data was tested with the Shapiro-Wilk test. The results are presented as means and standard deviations for normally distributed parameters and as medians and interquartile ranges for nonnormally distributed parameters. The Student t test or the Mann-Whitney rank-sum test was employed to compare intergroup differences, and the chi-square test was adopted for categorical variables. The paired t test or the Wilcoxon signed-rank test with Bonferroni correction was used to compare IV fentanyl and meperidine consumption according to postoperative days within a group. A difference was regarded to be statistically significant when P < 0.05.

#### RESULTS

In all, 45 donors were enrolled in this study. Five donors were excluded from the study (3 in the ITM/IV fentanyl group and 2 in the PainBuster group) because of nausea and pruritus during follow-up (Fig. 1). All donors had an American Society of Anesthesiologists physical status of I or II, and there were no significant differences in the demographic data (Table 1). The surgical and anesthetic data were similar between the groups except for the surgical time: the duration was significantly longer for the PainBuster group because of the time required for PainBuster catheter insertion

TABLE 1. Demographic, Surgical, and Anesthetic Data				
	ITM/IV Fentanyl	PainBuster		
	Group (n = $21$ )	Group (n = $19$ )	P Value	
Age (years)	$35.6 \pm 11.0$	$30.5\pm8.7$	0.13	
Sex: male/female $(n/n)$	15/6	12/7	0.58	
Weight (kg)	$66.0 \pm 16.1$	$66.3 \pm 12.4$	0.73	
Height (cm)	$166.3 \pm 8.9$	$169.1 \pm 7.7$	0.3	
Body mass index (kg/m <sup>2</sup> )	$23.5 {\pm} 3.9$	$23.1 \pm 3.4$	0.6	
Total liver volume (mL)	$1221.5 \pm 277.7$	$1137.3 \pm 236.8$	0.3	
Graft volume (mL)	$698.9 \pm 229.3$	$721.5 \pm 134.6$	0.3	
Remnant liver volume (%) <sup>†</sup>	$41.9 \pm 13.5$	$35.6 \pm 10.5$	0.2	
Anesthesia duration (minutes)	$422.6 \pm 53.5$	$449.6 \pm 44.8$	0.0	
Surgery duration (minutes)	$368.8 \pm 45.5$	$403.0 \pm 46.1^{*}$	0.0	
Time to extubation (minutes)	$32.8 \pm 15.8$	$27.6 \pm 15.4$	0.2	
Time to first flatus (minutes)	$4874.6 \pm 940.4$	$4308.4 \pm 646.4^*$	0.0	
Crystalloid (mL)	$2547.6 \pm 382.9$	$2463.2 \pm 661.0$	0.4	
Colloid (mL)	$504.8 \pm 224.7$	$526.3 \pm 114.7$	0.9	
Estimated blood loss (mL)	$511.9 \pm 210.9$	$465.8 \pm 190.8$	0.5	
Urine output (mL)	$418.3 \pm 310.1$	$492.7 \pm 270.0^{*}$	0.0	
Total infused dose of remifentanil (mg)	$1.5\pm0.8$	$1.5\pm1.1$	0.6	
Postoperative hospital stay (days)	$15.0 \pm 7.2$	$17.9 \pm 11.6$	0.4	

NOTE: The data are presented as means and standard deviations unless otherwise noted. The P values compare ITM/IV fentanyl to PainBuster.

\*represents P < 0.05

<sup>†</sup>Remnant liver volume = [(Total liver volume – Graft volume)/Total liver volume]  $\times$  100

	ITM/	IV Fentanyl Group	PainBuster Gro			
Postoperative		VAS With			VAS With	
Time (Hours)	VAS at Rest	Coughing	VAS at Rest	P Value	Coughing	P Value
4	20.0 (0.0-30.0)	30.0 (20.0–50.0)	30.0 (20.0–50.0)	0.02*	50.0 (30.0-60.0)	>0.99
8	10.0 (7.5-20.0)	30.0 (10.0-40.0)	30.0 (20.0-47.5)	0.02*	40.0 (30.0-60.0)	0.0
12	20.0 (7.5-30.0)	30.0 (17.5-42.5)	30.0 (20.0-47.5)	0.048*	40.0 (30.0-67.5)	>0.99
24	20.0 (20.0-32.5)	40.0 (30.0-50.0)	30.0 (20.0-37.5)	>0.99	50.0 (40.0-57.5)	>0.99
48	20.0 (10.0-40.0)	40.0 (20.0-50.0)	20.0 (12.5-30.0)	>0.99	40.0 (32.5-57.5)	>0.99
72	10.0 (10.0–22.5)	30.0 (18.8–40.0)	20.0 (12.5–30.0)	>0.99	30.0 (22.5–40.0)	>0.99
					S	atisfaction
Postoperative		ITM/IV	PainBuster			
Time (Hours)		Fentanyl Group		Group		P Valu
24	$6.4\pm2.5$			$6.2 \pm 1.7$		>0.99
48		$6.4\pm2.2$		$6.3 \pm 1.7$		>0.99
72		$6.4 \pm 1.9$		$6.1 \pm 1.6$		>0.9

NOTE: The data are presented as medians and interquartile ranges or as means and standard deviations. The *P* values compare ITM/IV fentanyl to PainBuster.

\*represents P < 0.05.

(P = 0.03). The time to bowel recovery (manifested as the time to first flatus after surgery) was significantly shorter for the PainBuster group (P = 0.03). Urine output during surgery was significantly higher in the PainBuster group (P = 0.02; Table 1).

fentanyl group. The VAS scores at rest thereafter were similar between the groups. The VAS scores with coughing were similar between the groups throughout the study time period (Table 2).

PainBuster group (P = 0.02; Table 1).Rescue IV meperidine consumption was similarDuring the first 12 postoperative hours, the VASbetween the groups, and the number of patientsscore at rest was significantly lower for the ITM/IVrequiring rescue IV meperidine did not differ between

		ITM/IV Fentanyl				
	Postoperative	Group		PainBuster		
	Time (Hours)	(n = 21)	P Value*	Group (n = 19)	P Value <sup>†</sup>	P Value
Meperidine consumption (mg) <sup>‡</sup>	0-24	50 (0-120)		50 (25-170)	>0.99	
	24-48	50 (0-150)	0.59	0 (0–50)	0.08	0.0
	48-72	50 (0-100)	< 0.001	0 (0–50)	0.59	0.0
	Total	185 (50–362.5)		80 (25–235)		
Patients requesting	0–24	14		15	>0.99	
rescue meperidine (n)	24-48	15		7	0.17	
	48-72	11		6	0.65	
Patients not requesting rescue meperidine during 72-hour follow-up [n (%)]	_	3 (14.3)		2 (10.5)		
Fotal (basal infusion and	0-24	549.0 (399.0-678.0)		435.0 (270.0-585.0)	0.48	
rescue) IV fentanyl	24-48	520.5 (433.5-740.2)	0.42	285.0 (165.0-435.0)	< 0.001	0.00
consumption (ug)	48-72	406.5 (266.2-615.0)	0.10	210.0 (30.0-330.0)	0.02	0.00
	Total	1500.0 (1186.1–1971.4)		915.0 (510.0–1335.0)	0.004	
Rescue IV fentanyl	0-24	204 (52.5-337.0)		435.0 (270.0–585.0)	0.04	
consumption (ug)	24-48	160.5 (66–397.5)	0.87	285.0 (165.0-435.0)	>0.99	0.00
-	48-72	46.5 (0-327.0)	0.07	210.0 (30.0–330.0)	0.67	0.00
	Total	474.0 (199.5-927.8)		915.0 (510.0-1335.0)		

\*The P values compare total or rescue IV fentanyl consumption with the initial 24-hour period (0–24 hours) within the group.

<sup>†</sup>The *P* values compare ITM/IV fentanyl to PainBuster.

<sup>‡</sup>The data are presented as medians and interquartile ranges.

Side Effects or Complications	ITM/IV Fentanyl Group (n = 21)	PainBuster Group (n = 19)	P Value
Wound complication: hematoma, seroma, or wound discharge (n)	5	6	0.58
Nausea (n)	4	5	0.58
Vomiting (n)	0	1	>0.99
Dizziness (n)	3	1	0.61
Headache (n)	1	0	>0.99
Pruritus (n)	10	5	0.17
Atelectasis (n)	1	0	>0.99
Backache (n)	1	4	0.17
Postoperative ileus (n)	1	0	>0.99
Sedation score at 6 hours*	2.0 (1.0-2.0)	2.0 (1.0-2.0)	>0.99
Sedation score at 24 hours*	1.0 (1.0–1.0)	1.0 (1.0–1.0)	0.85
Sedation score at 48 hours*	1.0(1.0-1.3)	1.0 (1.0–1.0)	>0.99

the groups. Rescue IV fentanyl requirements were significantly higher in the PainBuster group during the first 24 hours after surgery, but they became similar to the requirements in the ITM/IV fentanyl group 24 to 48 and 48 to 72 hours after surgery (Table 3).

With respect to IV opioid requirements and postoperative times, the PainBuster group showed significantly reduced rescue IV fentanyl and meperidine consumption at 24 to 48 and 48 to 72 hours after surgery versus 0 to 24 hours after surgery. In the ITM/IV fentanyl group, rescue IV fentanyl and meperidine consumption 24 to 48 hours after surgery was not reduced significantly in comparison with their consumption 0 to 24 hours after surgery (Table 3).

The rates of wound complications, nausea and vomiting requiring IV ondansetron, dizziness, and headache were not different for the 2 groups. Pruritus was more pronounced in the ITM/IV fentanyl group, although this difference was without statistical significance. One donor in the ITM/IV fentanyl group showed atelectasis on a chest X-ray but recovered without complications. Backache due to prolonged bed rest was noticed in 1 donor in the ITM/IV fentanyl group and in 4 donors in the PainBuster group. One patient in the ITM/IV fentanyl group showed postoperative ileus. The sedation scores were similar for the 2 groups (Table 4).

Serial changes in the perioperative aspartate aminotransferase and alanine aminotransferase levels, international normalized ratios, and total bilirubin levels were between the groups, and the median values of these parameters reached a maximum on postoperative day 1 and showed gradual reductions thereafter (data not shown).

Pulmonary function tests were carried out for 16 donors in the ITM/IV fentanyl group and for 14 donors in the PainBuster group, and no significant intergroup differences were found in the forced expiratory volume in 1 second or the functional vital capacity before surgery or on postoperative days 1, 2, and 3 (data not shown).

None of the donors in this study experienced sustained hepatic dysfunction or hepatic failure, renal failure, thromboembolism, sepsis, or death.

### DISCUSSION

The clinical significance of this study lies in the fact that we evaluated whether PainBuster (local anesthetic-based analgesia) could facilitate effective analgesia and be a substitute for ITM/IV fentanyl (an opioid-based analgesic method). A fast postoperative recovery and effective analgesia are crucial to living liver donors because they are previously healthy individuals undergoing hepatectomy out of altruistic motivations.<sup>3,10,11</sup> In a recent meta-analysis,<sup>28</sup> multimodal enhanced recovery after surgery (ERAS) or fast-track pathways are reported to have been successfully implemented for hepatic surgery. Because severe postoperative pain can cause physically and psychologically significant distress in donors and impair the early recovery of normal daily activities, adequate pain control should be an imperative part of ERAS or fast-track pathways for liver donors. In a systematic review of 7 select studies using ERAS for hepatic surgery, epidural analgesia was used for pain control.28 However, we believe that other safe and effective postoperative analgesic techniques may be used as part of future ERAS in liver donors.

Local anesthetic-based analgesia, if effective, can be beneficial because of fewer opioid side effects and fast postoperative bowel movement recovery. Postoperative bowel recovery is clinically important because prolonged bowel immobility or postoperative ileus can contribute to complications such as delayed surgical wound healing, delayed ambulation, atelectasis, pneumonia, and deep vein thrombosis, which increase postoperative morbidities and lengthen the hospital stay.<sup>29</sup> Among several factors affecting postoperative ileus, opioids contribute to its pathogenesis by depressing gastrointestinal transit.<sup>29,30</sup> Therefore, in addition to adequate postoperative pain management, the time to first flatus and the bowel recovery time are major concerns for liver donor surgery.

This study shows that PainBuster was less effective for analgesia during the first 12 postoperative hours, but it was comparable 12 to 72 hours after the operation as manifested by VAS scores.

With respect to rescue analgesic use, PainBuster did not reduce rescue IV fentanyl or meperidine consumption significantly in comparison with the ITM/IV fentanyl regimen. Rescue IV opioid requirements with respect to postoperative times were also compared within each group. The PainBuster group demanded significantly less rescue IV fentanyl and meperidine at 24 to 48 and 48 to 72 hours after surgery versus 0 to 24 hours after surgery. In the ITM/IV fentanyl group, rescue fentanyl use was not reduced significantly at 24 to 48 or 48 to 72 hours after the operation in comparison with 0 to 24 hours after surgery, and rescue IV meperidine consumption was significantly reduced only at 48 to 72 hours after the operation in comparison with 0 to 24 hours after the operation. The ITM/ IV fentanyl regimen used IV fentanyl as the main supply of analgesia because the effect of ITM faded beyond the first 12 to 24 postoperative hours; therefore, the rescue analgesic requirements were not reduced with the postoperative time. In the Pain-Buster group, local anesthetics were provided throughout the first 72 hours after the operation, and the rescue IV opioid requirements were reduced in comparison with those for the initial 24 hours.

Therefore, total opioid use was significantly higher in the ITM/IV fentanyl group versus the PainBuster group (Table 3). In the local anesthetic-based regimen, the donors who were administered PainBuster received less total systemic opioid during the study period than the donors in the ITM/IV fentanyl group. Therefore, the PainBuster group showed a significantly reduced first time to flatus in comparison with the ITM/IV fentanyl group.<sup>31-34</sup> However, the shortened time to first flatus in the, the assignment of the values for the time to first flatus are reversed for the 2 groups. please make reassignments of the values. The clinical significance of this briefly reduced time to first flatus in the PainBuster group may be downsized if the analgesic efficacy of PainBuster does not prove to be as potent as that of ITM/IV fentanyl.

In the ITM/IV fentanyl regimen, neuraxial morphine can provide excellent and prolonged analgesia for up to 24 hours<sup>35</sup> because morphine is poorly lipophilic and tends to stay in the cerebrospinal fluid; therefore, it can spread to spinal cord dorsal horn opioid receptors and produce excellent selective spinal analgesia. According to a previous study by Ko et al.,<sup>17</sup> who compared ITM/IV fentanyl to IV fentanyl PCA alone, ITM/IV fentanyl significantly reduced VAS scores at rest and with coughing for up to 30 and 24 hours, respectively. Our study compared ITM/IV fentanyl to PainBuster, and the VAS score at rest was significantly reduced in the ITM/IV fentanyl group up to 12 hours. Despite the superior quality of the analgesia, caution is required because ITM can reach central nervous system centers such as the respiratory center and chemoreceptor trigger zone and cause significant adverse effects such as respiratory depression and postoperative nausea and vomiting. None of the donors presented with respiratory depression, and the rates of postoperative nausea and vomiting were not significantly different between the groups. Pruritus happened more in the ITM/IV fentanyl group, although without statistical significance.

In the PainBuster group, 4 donors complained of back pain, and 2 requested rescue IV fentanyl analgesia mainly for the subsidence of back pain and not for pain at the wound. In contrast to neuraxial analgesia by ITM, local anesthetic wound infusion can provide analgesia to the localized wound only. PainBuster also does not cover visceral pain. This may indicate that although the PainBuster regimen can spare total opioid use, any discomfort or pain caused by a perioperatively prolonged still position and viscerally originating pain may not be well controlled. On the other hand, 2 donors in the PainBuster group were effectively managed with PainBuster (resting VAS scores <30 and coughing VAS scores < 40) with the consumption of only 45 to 75 µg of IV fentanyl throughout the study period. Analgesia via PainBuster showed a wide range of efficacy with variations in rescue IV opioid requirements, and this may be attributed to individual differences in patients' pain thresholds and the position of the catheters.<sup>19</sup> Proper catheter placement is a prerequisite for PainBuster to be effective.<sup>19</sup> Although catheter placement is not a highly demanding skill, it is important for catheters to be positioned at the target innervated site. The donors' body builds may also have affected the analgesic efficacy because two 10-in. catheters may not have been long enough to cover some robust donors' wound incisions. In this study, 2 PainBuster catheters were placed with reference to the intercostal nerve innervations of the anterior abdominal wall. The anterior abdominal wall (skin, muscles, and parietal peritoneum) is innervated by the anterior rami of the lower 6 thoracic nerves (T7-T12) and the first lumbar nerve (L1). The terminal branches of these somatic nerves course through the lateral abdominal wall within a plane between the internal oblique and transversalis abdominis muscles, and they finally approach the preperitoneal space at the anterior abdominal wall. $^{36}$  We deliberately designed the wound catheters to be placed along the subcostal margin within a plane similar to that of a transversus abdominis plane block.37 Therefore, we considered PainBuster to have a regional nerve block component along with wound infiltration by the local anesthetics. We expected one catheter along the subcostal margin to cause the right-side, unilateral analgesia and the other catheter along the midline to control pain at the anterior abdominal wall (T7-T10), caused by the midline extension of the right subcostal incision and the retraction of the wound during surgery. The wound incision in this study was innervated mainly by T7-T10 intercostal nerves, so the 10-in. catheters were inserted at the skin, from which point the distal tips of catheters were located 2 to 3 cm below the xiphoid process. In this way, local anesthetics may spread downward with a gravity effect and provide analgesia from the upper to the lower intercostal nerve branches, should the catheter not be long enough in comparison with the donor's body.

Coagulopathy is a major concern for liver donor analgesia. This is the reason that many clinicians are reluctant to use epidural analgesia, and we also used ITM in our regimen. However, ITM with IV opioidbased analgesia carries the potential risk of respiratory depression, so this alternative regimen of local anesthetic pain control has been sought to reduce systemic opioid consumption and eliminate neuraxial opioid use. Recently, Chan et al.<sup>24</sup> reported that a continuous infusion of ropivacaine at the wound in right hepatectomy for hepatocellular carcinoma, was effective in controlling postoperative pain and sparing opioid consumption. Chan et al. used a continuous infusion of 0.25% ropivacaine at 4 mL/hour and observed a peak plasma ropivacaine concentration at 48 to 68 hours without toxic side effects. The subcostal incision and the plane of catheter insertion were similar to those in our study. They also reported a beneficial effect of PainBuster on respiratory mechanics, but our results did not reveal such. In our study, pulmonary function tests (the forced expiratory volume in 1 second and the functional vital capacity), which required a painful force of exertion, were not affected by the 2 methods of analgesia (data not shown). Our results may be different from those of Chan et al.'s because of individual variations in pain thresholds or the different pain perceptions of the patients with hepatocellular carcinoma and previously healthy liver donors.38

Other alternative approaches to liver donor analgesia without the need for a neuraxial block include a subcostal transversus abdominis plane block performed at the end of surgery or a preoperatively performed thoracic paravertebral block.<sup>37,39,40</sup> These techniques may also be used as a part of a multimodal approach to pain control in future ERAS pathways.

There are a few limitations to this study. First, this study was a randomized, open-label study. Two different regimens were compared, and we considered it unethical to administer saline-filled PainBuster to the ITM/IV fentanyl group to blind this study. Donors in the groups were not aware of the alternative analgesia regimen. Second, the plasma concentration of ropivacaine was not investigated. Ropivacaine is metabolized via the hepatic cytochrome P-450 pathway (cytochrome P450 3A4 and cytochrome P450 1A2); therefore, the concentration of ropivacaine in plasma may accumulate in liver donors.<sup>24</sup> Two recent studies reported local anesthetic plasma concentrations in hepatic resection.<sup>24,41</sup> One study reported a peak concentration of 2.05  $\pm$  0.78 µg/mL 68 hours after the

operation (the termination of instillation) from a bolus administration of 20 mL of 0.25% ropivacaine followed by a 4 mL/hour continuous infusion of 0.25% ropivacaine via PainBuster.24 No one in that study showed signs of toxicity even though 2 patients showed a plasma concentration  $> 3 \mu g/mL$ . Another study of epidural analgesia reported that the plasma concentration was elevated with 0.2% levobupivacaine close to the lower limits of toxic ranges but far below cardiac toxicity and without clinical adversity.41 We administered 555 mg of ropivacaine during the first 24 hours (a bolus administration of 10 mL of 0.75% ropivacaine followed by a continuous infusion of 0.5% ropivacaine at a rate of 4 mL/hour) and 480 mg/24 hours thereafter. This dosage has been chosen for clinical use at our hospital and does not cause any neurological or cardiovascular complications. Local anesthetic dose adjustments for patients with hepatic dysfunction have not been established yet, nor has an exact threshold for the plasma concentration at which local anesthetic intoxication occurs. Many reports of ropivacaine intoxication have been based on inadvertent intravascular injections of ropivacaine.<sup>42-45</sup> Therefore, despite the limitation of not measuring the ropivacaine concentration in plasma, we believe that 0.5% ropivacaine at 4 mL/hour can be safely instituted.

In conclusion, PainBuster may provide postoperative pain control comparable to that of ITM/IV fentanyl with a faster bowel recovery time, but its analgesic efficacy is less satisfactory than that of ITM/IV fentanyl during the first 12 postoperative hours. PainBuster has also shown inter-individual variability in its analgesic quality. Therefore, in future investigations, local anesthetic-based analgesia via PainBuster may be considered not as the sole means of pain control but rather as an analgesic tool bridging the patient to 24-hour-lasting ITM analgesia.

## REFERENCES

- 1. Chhibber A, Dziak J, Kolano J, Norton JR, Lustik S. Anesthesia care for adult live donor hepatectomy: our experiences with 100 cases. Liver Transpl 2007;13:537–542.
- Hashikura Y, Ichida T, Umeshita K, Kawasaki S, Mizokami M, Mochida S, et al.; for Japanese Liver Transplantation Society. Donor complications associated with living donor liver transplantation in Japan. Transplantation 2009;88:110–114.
- 3. Wen TF, Chen ZY, Yan LN, Li B, Zeng Y, Zhao JC, et al. Measures for increasing the safety of donors in living donor liver transplantation using right lobe grafts. Hepatobiliary Pancreatic Dis Int 2007;6:590–595.
- 4. Cammu G, Troisi R, Cuomo O, de Hemptinne B, Di Florio E, Mortier E. Anaesthetic management and outcome in right-lobe living liver-donor surgery. Eur J Anaesthesiol 2002;19:93–98.
- 5. Belghiti J. Will improved donor safety increase liver donations? Transplantation 2009;88:19–20.
- de Villa V, Lo CM. Liver transplantation for hepatocellular carcinoma in Asia. Oncologist 2007;12:1321–1331.
- Lee S, Ahn C, Ha T, Moon D, Choi K, Song G, et al. Liver transplantation for hepatocellular carcinoma: Korean experience. J Hepatobiliary Pancreat Sci 2010;17:539–547.

- 8. Lee SG. Asian contribution to living donor liver transplantation. J Gastroenterol Hepatol 2006;21:572–574.
- 9. Lee SG, Hwang S, Kim KH, Ahn CS, Moon DB, Ha TY, et al. Toward 300 liver transplants a year. Surg Today 2009;39:367–373.
- Sato Y, Kurosaki I, Yamamoto S, Nakatsuka H, Oya H, Shirai Y, et al. Postoperative management for donor safety in living related donor liver transplantation. Hepatogastroenterology 2003;50:196–200.
- 11. Hwang GS, McCluskey SA. Anesthesia and outcome after partial hepatectomy for adult-to-adult donor transplantation. Curr Opin Organ Transplant 2010;15:377–382.
- 12. Choi SJ, Gwak MS, Ko JS, Kim GS, Ahn HJ, Yang M, et al. The changes in coagulation profile and epidural catheter safety for living liver donors: a report on 6 years of our experience. Liver Transpl 2007;13:62–70.
- 13. Clarke H, Chandy T, Srinivas C, Ladak S, Okubo N, Mitsakakis N, et al. Epidural analgesia provides better pain management after live liver donation: a retrospective study. Liver Transpl 2011;17:315–323.
- Callum JL, Karkouti K, Lin Y. Cryoprecipitate: the current state of knowledge. Transfus Med Rev 2009;23:177– 188.
- Schumann R, Zabala L, Angelis M, Bonney I, Tighiouart H, Carr DB. Altered hematologic profiles following donor right hepatectomy and implications for perioperative analgesic management. Liver Transpl 2004;10:363–368.
- 16. Borromeo CJ, Stix MS, Lally A, Pomfret EA. Epidural catheter and increased prothrombin time after right lobe hepatectomy for living donor transplantation. Anesth Analg 2000;91:1139–1141.
- 17. Ko JS, Choi SJ, Gwak MS, Kim GS, Ahn HJ, Kim JA, et al. Intrathecal morphine combined with intravenous patient-controlled analgesia is an effective and safe method for immediate postoperative pain control in live liver donors. Liver Transpl 2009;15:381–389.
- Yong BH, Tsui SL, Leung CC, Lo CM, Liu CL, Fan ST, Young K. Management of postoperative analgesia in living liver donors. Transplant Proc 2000;32:2110.
- Beaussier M, El'Ayoubi H, Schiffer E, Rollin M, Parc Y, Mazoit JX, et al. Continuous preperitoneal infusion of ropivacaine provides effective analgesia and accelerates recovery after colorectal surgery: a randomized, doubleblind, placebo-controlled study. Anesthesiology 2007; 107:461–468.
- 20. Bianconi M, Ferraro L, Ricci R, Zanoli G, Antonelli T, Giulia B, et al. The pharmacokinetics and efficacy of ropivacaine continuous wound instillation after spine fusion surgery. Anesth Analg 2004;98:166–172.
- 21. Bianconi M, Ferraro L, Traina GC, Zanoli G, Antonelli T, Guberti A, et al. Pharmacokinetics and efficacy of ropivacaine continuous wound instillation after joint replacement surgery. Br J Anaesth 2003;91:830–835.
- Heavner JE. Pharmacology of local anesthetics. In: Longnecker DE, Brown DL, Newman MF, Zapol WM, eds. Anesthesiology. 2nd ed. New York, NY: McGraw-Hill Medical; 2012:767.
- 23. Fredman B, Zohar E, Tarabykin A, Shapiro A, Mayo A, Klein E, Jedeikin R. Bupivacaine wound instillation via an electronic patient-controlled analgesia device and a double-catheter system does not decrease postoperative pain or opioid requirements after major abdominal surgery. Anesth Analg 2001;92:189–193.
- 24. Chan SK, Lai PB, Li PT, Wong J, Karmakar MK, Lee KF, Gin T. The analgesic efficacy of continuous wound instillation with ropivacaine after open hepatic surgery. Anaesthesia 2010;65:1180–1186.
- 25. Revie EJ, McKeown DW, Wilson JA, Garden OJ, Wigmore SJ. Randomized clinical trial of local infiltration plus patient-controlled opiate analgesia vs. epidural analgesia

following liver resection surgery. HPB (Oxford) 2012;14: 611–618.

- Heisterkamp J, Kazemier G. A J-shaped subcostal incision reduces the incidence of abdominal wall complications in liver transplantation. Liver Transpl 2009;15:453.
- 27. Heisterkamp J, Marsman HA, Eker H, Metselaar HJ, Tilanus HW, Kazemier G. A J-shaped subcostal incision reduces the incidence of abdominal wall complications in liver transplantation. Liver Transpl 2008;14:1655–1658.
- Coolsen MM, Wong-Lun-Hing EM, van Dam RM, van der Wilt AA, Slim K, Lassen K, Dejong CH. A systematic review of outcomes in patients undergoing liver surgery in an enhanced recovery after surgery pathways. HPB (Oxford) 2013;15:245–251.
- 29. Story SK, Chamberlain RS. A comprehensive review of evidence-based strategies to prevent and treat postoperative ileus. Dig Surg 2009;26:265–275.
- 30. Holte K, Kehlet H. Postoperative ileus: progress towards effective management. Drugs 2002;62:2603–2615.
- 31. Harvey KP, Adair JD, Isho M, Robinson R. Can intravenous lidocaine decrease postsurgical ileus and shorten hospital stay in elective bowel surgery? A pilot study and literature review. Am J Surg 2009;198:231–236.
- Marret E, Rolin M, Beaussier M, Bonnet F. Meta-analysis of intravenous lidocaine and postoperative recovery after abdominal surgery. Br J Surg 2008;95:1331–1338.
- 33. Sun Y, Li T, Wang N, Yun Y, Gan TJ. Perioperative systemic lidocaine for postoperative analgesia and recovery after abdominal surgery: a meta-analysis of randomized controlled trials. Dis Colon Rectum 2012;55:1183–1194.
- 34. Wang LW, Wong SW, Crowe PJ, Khor KE, Jastrzab G, Parasyn AD, Walsh WR. Wound infusion with local anaesthesia after laparotomy: a randomized controlled trial. ANZ J Surg 2010;80:794–801.
- 35. Slevin KA, Ballantyne JC. Management of acute postoperative pain. In: Longnecker DE, Brown DL, Newman

MF, Zapol WM, eds. Anesthesiology. 2nd ed. New York, NY: McGraw-Hill Medical; 2012:1297–1310.

- Moore KL. Clinically Oriented Anatomy. 3rd ed. Philadelphia, PA: Williams & Wilkins; 1992:137–142.
- 37. Niraj G, Kelkar A, Jeyapalan I, Graff-Baker P, Williams O, Darbar A, et al. Comparison of analgesic efficacy of subcostal transversus abdominis plane blocks with epidural analgesia following upper abdominal surgery. Anaesthesia 2011;66:465–471.
- Cywinski JB, Parker BM, Xu M, Irefin SA. A comparison of postoperative pain control in patients after right lobe donor hepatectomy and major hepatic resection for tumor. Anesth Analg 2004;99:1747–1752.
- Ho AM, Karmakar MK, Cheung M, Lam GC. Right thoracic paravertebral analgesia for hepatectomy. Br J Anaesth 2004;93:458–461.
- 40. Moussa AA. Opioid saving strategy: bilateral single-site thoracic paravertebral block in right lobe donor hepatectomy. Middle East J Anesthesiol 2008;19:789–801.
- Lauprecht AE, Wenger FA, El Fadil O, Walz MK, Groeben H. Levobupivacaine plasma concentrations following major liver resection. J Anesth 2011;25:369–375.
- 42. Iwama H. A case of normal ropivacaine concentration causing grand mal seizure after epidural injection. Eur J Anaesthesiol 2005;22:322–323.
- 43. Dernedde M, Furlan D, Verbesselt R, Gepts E, Boogaerts JG. Grand mal convulsion after an accidental intravenous injection of ropivacaine. Anesth Analg 2004;98:521–523.
- 44. Satsumae T, Tanaka M, Saito S, Inomata S. Convulsions after ropivacaine 300 mg for brachial plexus block. Br J Anaesth 2008;101:860–862.
- 45. Müller M, Litz RJ, Hüler M, Albrecht DM. Grand mal convulsion and plasma concentrations after intravascular injection of ropivacaine for axillary brachial plexus blockade. Br J Anaesth 2001;87:784–787.