

# The Practice Pattern of Percutaneous Coronary Intervention in Korea –Based on Year 2014 Cohort of Korean Percutaneous Coronary Intervention (K–PCI) Registry–

Hyeon-Cheol Gwon, MD<sup>1</sup>, Dong Woon Jeon, MD<sup>2</sup>, Hyun-Jae Kang, MD<sup>3</sup>, Jae-Sik Jang, MD<sup>4</sup>, Duk-Woo Park, MD<sup>5</sup>, Dong-Ho Shin, MD<sup>6</sup>, Keon-Woong Moon, MD<sup>7</sup>, Jung-Sun Kim, MD<sup>6</sup>, Juhan Kim, MD<sup>8</sup>, Jang-Whan Bae, MD<sup>9</sup>, Seung-Ho Hur, MD<sup>10</sup>, Byung Ok Kim, MD<sup>11</sup>, Donghoon Choi, MD<sup>6</sup>, Kyoo-Rok Han, MD<sup>12</sup>, and Hyo-Soo Kim, MD<sup>3</sup> 

Heart Vascular and Stroke Institute, Samsung Medical Center, Sungkyunkwan University School of Medicine, Seoul, <sup>2</sup>Division of Cardiology, National Health Insurance Service Ilsan Hospital, Goyang, <sup>3</sup>Department of Internal Medicine, Seoul National University Hospital, Seoul, <sup>4</sup>Division of Cardiology, Busan Paik Hospital, University of Inje College of Medicine, Busan, <sup>5</sup>Division of Cardiology, Severance Cardiovascular Hospital, Yonsei University College of Medicine, Seoul, <sup>7</sup>Division of Cardiology, St. Vincent's Hospital, College of Medicine, The Catholic University of Korea, Suwon, <sup>8</sup>Division of Cardiology, Heart Center of Chonnam National University Hospital, Gwangju, <sup>9</sup>Department of Internal Medicine, Chungbuk National University College of Medicine, Cheongju, <sup>10</sup>Division of Cardiology, Keimyung University Dongsan Medical Center, Daegu, <sup>11</sup>Division of Cardiology, Sanggye-Paik Hospital, University of Inje College of Medicine, Seoul, <sup>12</sup>Department of Internal Medicine, Kangdong Sacred Heart Hospital, Hallym University Medical Center, Seoul, Korea

Korean Circ J 2017;47:320-327 https://doi.org/10.4070/kcj.2017.0070

In the article, "The Practice Pattern of Percutaneous Coronary Intervention in Korea-Based on Year 2014 Cohort of Korean Percutaneous Coronary Intervention (K-PCI) Registry—" in Volume 47(3), page 320-327, indexed color of Class A and Class C has been changed. It should have been changed as follows:

## **Before correction**

# Anjuna No symptom CUS class 1.2 Angina No symptom CUS class 1.2 Cus class 1.2

# **Fig. 1.** The proportion of class A, B and C cases according to clinical and angiographic variables.

## **After correction**

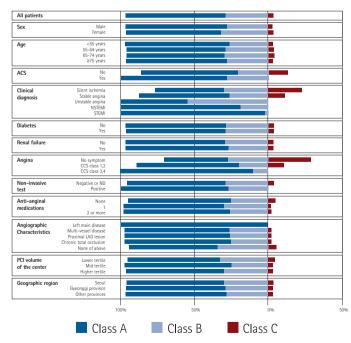

**Fig. 1.** The proportion of class A, B and C cases according to clinical and angiographic variables.

We deeply apologize for any inconvenience it may have caused.