JKMS

Case Report Neuroscience

Check for updates

OPEN ACCESS

Received: Jul 24, 2020 Accepted: Aug 23, 2020

Address for Correspondence:

Jeong-Ho Hong, MD, PhD

Department of Neurology, Keimyung University Dongsan Hospital, Keimyung University School of Medicine, 1035 Dalgubeol-daero, Dalseo-gu, Daegu 42601, Republic of Korea. E-mail: neurohong79@gmail.com

© 2020 The Korean Academy of Medical Sciences.

This is an Open Access article distributed under the terms of the Creative Commons Attribution Non-Commercial License (https:// creativecommons.org/licenses/by-nc/4.0/) which permits unrestricted non-commercial use, distribution, and reproduction in any medium, provided the original work is properly cited.

ORCID iDs

Doo Hyuk Kwon D https://orcid.org/0000-0001-7541-9226 Youngrok Do D https://orcid.org/0000-0001-7204-4991 Mi-Yeon Eun D https://orcid.org/0000-0002-8617-5850 Jun Lee D https://orcid.org/0000-0001-8643-0797 Hyungjong Park D https://orcid.org/0000-0002-6112-2939 Sung-Il Sohn D https://orcid.org/0000-0002-6900-1242 Jeong-Ho Hong D https://orcid.org/0000-0002-8235-9855

Funding

This research was supported by the National Research Foundation of Korea grant funded by the Korea Government (MSIP; No. 2014R1A5A2010008).

Characteristics of Acute Stroke in Patients with Coronavirus Disease 2019 and Challenges in Stroke Management during an Epidemic

Doo Hyuk Kwon ^(b),¹ Youngrok Do ^(b),² Mi-Yeon Eun ^(b),³ Jun Lee ^(b),⁴ Hyungjong Park ^(b),⁵ Sung-Il Sohn ^(b),⁵ and Jeong-Ho Hong ^(b),^{1,5}

¹Department of Neurology, Keimyung University Daegu Dongsan Hospital, Keimyung University School of Medicine, Daegu, Korea

²Department of Neurology, Daegu Catholic University Hospital, Catholic University of Daegu School of Medicine, Daegu, Korea

³Department of Neurology, Kyungpook National University Chilgok Hospital, School of Medicine, Kyungpook National University, Daegu, Korea

⁴Department of Neurology, Yeungnam University Hospital, Yeungnam University School of Medicine, Daegu, Korea

⁵Department of Neurology, Keimyung University Dongsan Hostpial, Keimyung University School of Medicine, Daegu, Korea

ABSTRACT

Coronavirus disease 2019 (COVID-19) is an ongoing pandemic infection associated with high morbidity and mortality. The Korean city of Daegu endured the first large COVID-19 outbreak outside of China. Since the report of the first confirmed case in Daegu on February 18, 2020, a total of 6,880 patients have been reported until May 29, 2020. We experienced five patients with ischemic stroke and COVID-19 during this period in four tertiary hospitals in Daegu. The D-dimer levels were high in all three patients in whom D-dimer blood testing was performed. Multiple embolic infarctions were observed in three patients and suspected in one. The mean time from stroke symptom onset to emergency room arrival was 22 hours. As a result, acute treatment for ischemic stroke was delayed. The present case series report raises the possibility that the coronavirus responsible for COVID-19 causes or worsens stroke, perhaps by inducing inflammation. The control of COVID-19 is very important; however, early and proper management of stroke should not be neglected during the epidemic.

Keywords: Ischemic Stroke; Coronavirus Disease; Korea; Stroke Management; D-dimer

INTRODUCTION

Coronavirus disease 2019 (COVID-19) is an ongoing pandemic characterized by high morbidity and mortality. Severe acute respiratory syndrome coronavirus 2 (SARS-CoV-2), the virus responsible for COVID-19, causes respiratory and intestinal infections in humans and animals.^{1,2} Strokes in patients with COVID-19 have recently been reported, and for neurologists, strokes that occur during pandemics are highly problematic.^{3,4} The mechanisms, phenotype, and optimal management of strokes in COVID-19 patients are unresolved. To determine how COVID-19 might cause or exacerbate ischemic stroke, we

Disclosure

The authors have no potential conflicts of interest to disclose.

Author Contributions

Conceptualization: Kwon DH, Hong JH. Data curation: Kwon DH, Do YR, Eun MY, Lee J, Park HJ. Formal analysis: Do YR, Park HJ, Sohn SI. Methodology: Kwon DH, Eun MY, Park HJ. Funding acquisition: Hong JH. Validation: Eun MY, Hong JH. Investigation: Do YR, Lee J, Sohn SI. Project administration: Sohn SI. Supervision: Sohn SI, Hong JH. Writing original draft: Kwon DH. Writing - review & editing: Kwon DH, Hong JH. describe five patients with both diseases who were treated by us over the course of 3 months. We also discuss the problems associated with stroke management during epidemics.

CASE DESCRIPTION

The Korean city of Daegu endured the first large COVID-19 outbreak outside of China. The first confirmed case in Daegu was reported on February 18, 2020, and 6,880 confirmed cases were reported by May 29, 2020.^{5,6} A search of a retrospectively mainlined database identified five patients who were treated for both COVID-19 and ischemic stroke at four tertiary hospitals in Daegu during this time period. COVID-19 was confirmed via real-time reverse transcription polymerase chain reaction (RT-PCR). Stroke was diagnosed by clinical presentation and neurological examination, and later confirmed by computed tomography (CT) and magnetic resonance imaging (MRI) of the brain. We compiled the demographic, clinical, radiological, and laboratory characteristics of the five patients (**Tables 1-4**).

Patient 1

On March 12th, a 59-year-old man with hypertension, diabetes, chronic kidney disease, and previous ischemic stroke presented with transient dysarthria and right-sided weakness. He arrived at the emergency room 49.8 hours after symptom onset. Brain CT showed normal findings, and a transient ischemic attack was diagnosed. After arrival at the hospital, he complained of fever and diarrhea. RT-PCR confirmed SARS-CoV-2 infection, and antiviral and antimalarial agents were administered. Laboratory tests showed high levels of D-dimer (0.55 mg/L) and fibrinogen (593.5 mg/dL). Owing to chronic kidney disease, the estimated

Parameters	Patient 1	Patient 2	Patient 3	Patient 4	Patient 5
Demographic characteristics					
Age, yr	59	84	65	87	83
Sex	Μ	М	Μ	F	М
Medical history	Hypertension, diabetes, chronic kidney disease, ischemic stroke	Hypertension, hyperlipidemia, pulmonary tuberculosis, benign prostatic hyperplasia	Chronic heart disease	Hypertension, atrial fibrillation, heart failure	Hypertension, chronic kidney disease, subarachnoid hemorrhage with anterior communicating artery aneurysm (coiling state)
Stroke characteristics					
Clinical symptoms	Right-sided weakness, dysarthria	Altered mental status	Right-sided weakness	Right-sided weakness, aphasia	Right arm weakness, dysarthria
Stroke type	Ischemic	Ischemic	Ischemic	Ischemic	Ischemic
Vascular territory	Unknown	Right middle cerebral artery	Left middle, left posterior, right middle cerebral artery	Left middle cerebral artery	Left middle cerebral artery
Diagnostic imaging	СТ	CT, CTA, MRI, MRA	CT, CTA	CT, CTA, MRI, MRA	CT, diffusion-weighted MRI
Treatment	Antiplatelet	Antiplatelet, mannitol	Antiplatelet	Antiplatelet	Anticoagulant → antiplatelet
Time after stroke symptom onset to the following					
ER arrival	49 hr 46 min	10 hr 42 min	ICU care patient	3 hr	24 hr 40 min
1st brain image	50 hr 22min	11 hr 18min	38 hr	3 hr 30 min	25 hr
Treatment	50 hr 22 min	11 hr 18min	39 hr	3 hr 50 min	25 hr 35 min

M = male, F = female, CT = computed tomography, CTA = computed tomography angiography, MRI = magnetic resonance imaging, MRA = magnetic resonance angiography, ASA = acetylsalicylic acid, ER = emergency room, ICU = intensive care unit.

Table 1. Demographics and stroke characteristics

Stroke Management in COVID-19

Table 2. Signs and symptoms related to COVID-19

Symptoms	Patient 1	Patient 2	Patient 3	Patient 4	Patient 5
Symptoms	Patient	Patient 2	Patient 5	Patient 4	Patient 5
Fever	0	х	0	0	0
Chills	Х	Х	Х	Х	0
Cough	Х	Х	0	0	Х
Sputum	Х	Х	Х	0	Х
Rhinorrhea	Х	Х	Х	0	Х
Sore throat	Х	Х	Х	Х	Х
Myalgia or fatigue	Х	Х	Х	Х	0
Headache	Х	Х	Х	Х	Х
Diarrhea	0	Х	Х	Х	Х
Dyspnea	Х	Х	Х	0	0
Chest pain	Х	Х	0	Х	0

The circles indicate the presence of the symptoms, and the crosses indicate the absence of the symptoms. COVID-19 = coronavirus disease 2019.

Table 3. Laboratory findings on the day of the first or only stroke event

Parameters	Patient 1	Patient 2	Patient 3	Patient 4	Patient 5
Hemoglobin, g/dL	11.1↓	10.5↓	8.7↓	11↓	11.2↓
White cells, /mm ³	7,330	8,600	14,860个	4,600	4,600
Neutrophils	5,300	6,940	13,850个	1,812↓	3,703
Lymphocytes	953↓	989↓	401↓	1,932	538↓
Monocytes	1,063个	628	594	612	308
Platelets, /mm ³	118,000↓	247,000	168,000	130,000↓	143,000
Albumin, g/dL	3.2	3.8	2.8↓	3.55	3.3
ALT, U/L	7↓	29	265个	15	107个
Bilirubin, total, mg/dL	0.16	1.07	2.01个	0.63	0.5
LDH, U/L	524	ND	3,900↑	ND	140
Creatinine, mg/dL	3.21↑	0.56	0.97	0.61	3.4个
eGFR, mL/min/1.73 m ²	19.9↓	139.3	77.7↓	61.55↓	16↓
HS cardiac troponin I, ng/mL	0.4	< 0.16	ND	0.18	0.1
Prothrombin time, sec	12.6	11.1	ND	11.9	12.8
INR	1.05	0.92	ND	1.09	0.99
APPT, sec	33.9	24.5	ND	28.5	30.7
Fibrinogen, mg/dL	593.5个	371.8	ND	245	ND
D-dimer, mg/L	0.55个	13.19个	ND	3.64个	ND
HS C reactive protein, mg/dL	ND	6个	ND	0.8	ND

ALT = alanine aminotransferase, LDH = lactate dehydrogenase, ND = no data, eGFR = estimated glomerular filtration rate, HS = high-sensitivity, INR = international normalized ratio, APPT = activated partial-thromboplastin time, .

Table 4. Treatment for coronavirus disease 2019

Treatment	Patient 1	Patient 2	Patient 3	Patient 4	Patient 5
Mechanical ventilation	0	Х	0	Х	Х
High flow nasal cannula	Х	Х	0	0	Х
Extracorporeal membrane oxygenation	0	Х	Х	Х	Х
Continuous renal replacement therapy	0	Х	Х	Х	Х
Antibiotics	0	0	0	0	0
Antiviral agents	0	0	0	Х	0
Antimalarial agents	0	0	0	0	Х
Glucocorticoids	0	0	0	Х	0
Intravenous immunoglobulin therapy	Х	Х	Х	Х	0
Inotropes	0	0	0	Х	Х
Tracheostomy	0	Х	0	Х	Х

The circles indicate that the treatment was administered. The crosses indicate that the treatment was not administered.

glomerular filtration rate (eGFR) was very low (19.9 mL/min/1.73 m²). On day 2, he developed severe respiratory symptoms and was admitted to the intensive care unit for mechanical ventilation and extracorporeal membrane oxygenation (ECMO). On day 3, he developed acute left-sided weakness. Further stroke evaluations could not be performed because of the mechanical ventilation and ECMO treatment.

Patient 2

On March 18th, an 84-year-old man with hypertension, hyperlipidemia, and previous pulmonary tuberculosis presented with an altered mental status. He arrived at the emergency room 10.7 hours after symptom onset. Brain MRI and angiography confirmed acute infarction in the right middle cerebral artery (MCA) territory (**Fig. 1A**) and occlusion of the right MCA M1 segment. Although he had no COVID-19-related symptoms, RT-PCR confirmed SARS-CoV-2 infection. Laboratory tests showed elevated levels of D-dimer (13.19 mg/L) and high-sensitivity C reactive protein (6 mg/dL).

Patient 3

On April 4th, a 65-year-old man presented 7 days after the onset of COVID-19 symptoms (fever, cough, and chest pain), with respiratory failure warranting mechanical ventilation in the intensive care unit. He had chronic heart disease. Pseudomonas aeruginosa infection was treated with piperacillin/tazobactam and levofloxacin. On hospital day 13, he began to recover consciousness. However, upon regaining consciousness, right-sided weakness, which had not documented before, was discovered. Brain CT showed multiple hypodense

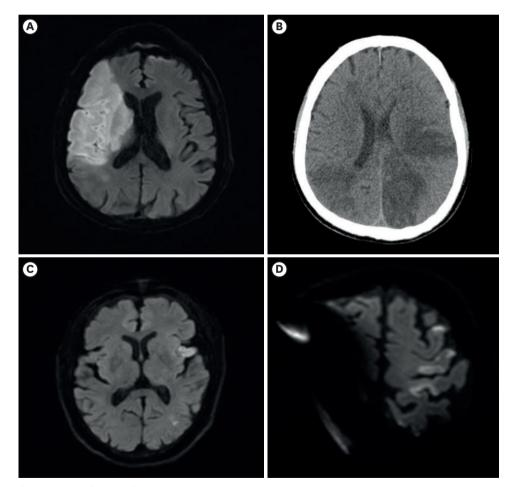

Fig. 1. Radiologic findings of the patients.

(A) Patient 2. Diffusion-weighted brain MRI showed acute infarction in the right MCA territory. (B) Patient 3. Brain computed tomography showed multiple hypodense lesions in both the MCA and left posterior cerebral artery territories. (C) Patient 4. Diffusion-weighted brain MRI showed acute multiple embolic infarction in the left MCA territory. (D) Patient 5. Diffusion-weighted brain MRI showed acute multiple embolic infarction in the left MCA territory along with artifacts.

MRI = magnetic resonance imaging, MCA = middle cerebral artery.

lesions in both the MCA and left posterior cerebral artery territories (**Fig. 1B**). Because CT angiography findings were normal, a cardioembolic stroke was suspected, and a transthoracic echocardiogram (TTE) was performed to assess the cause of the stroke. The TTE revealed a vegetation of about 5 mm in size on the mitral valve, and endocarditis was diagnosed. Laboratory tests showed that the eGFR was low (77.7 mL/min/1.73 m²). Blood coagulation tests including measurement of D-dimer levels were not performed at the time of symptom onset.

Patient 4

On April 17th, an 87-year-old woman with hypertension, atrial fibrillation, and heart failure presented with right-sided weakness and aphasia. She arrived at the emergency room 3 hours after symptom onset. Brain MRI and angiography showed acute multiple infarctions in the left MCA territory without occlusion or stenosis of the intracranial or extracranial arteries (**Fig. 1C**). After arrival at the hospital, she complained of fever, cough, sputum, rhinorrhea, and dyspnea. RT-PCR confirmed SARS-CoV-2 infection, and, laboratory tests showed high D-dimer levels (3.64 mg/L) and a low eGFR (61.55 mL/min/1.73 m²).

Patient 5

On May 20th, an 83-year-old man taking aspirin presented with right arm weakness and dysarthria. He arrived at the emergency room 24.7 hours after symptom onset. He had hypertension and chronic kidney disease and had previously been treated for subarachnoid hemorrhage via endovascular coiling of an aneurysm in the anterior communicating artery. Brain MRI confirmed acute multiple infarctions in the left MCA territory (**Fig. 1D**). After arrival at the hospital, he complained of fever, chills, myalgia, dyspnea, and chest pain. RT-PCR confirmed SARS-CoV-2 infection, and laboratory tests showed that the eGFR was very low (16 mL/min/1.73 m²) because of chronic kidney disease. The D-dimer test was not performed.

DISCUSSION

In our study, D-dimer (reference value: < 0.4 mg/L, turbidimetric immunoassay) levels were high in all three patients (Patients 1, 2, and 4) who underwent D-dimer blood tests. In Patient 1, high D-dimer levels (0.55 mg/L) were accompanied by exceptionally high fibrinogen levels (593.5 mg/dL). Three of the five patients (Patients 2, 4, and 5) had multiple embolic infarctions. Although not confirmed via brain imaging, another patient (Patient 1) was thought to have an embolic infarction because his symptoms changed from right-sided to left-sided.

Several recent studies suggest how SARS-CoV-2 and cerebrovascular disease might be linked.^{1,7-10}

The most influential hypothesis implicates SARS-CoV-2-induced inflammatory responses in the onset or worsening of stroke. These responses activate proinflammatory cytokines, resulting in coagulation and thrombin generation and consequent thromboembolism and D-dimer accumulation.⁸⁻¹⁰ This mechanism may explain the high D-dimer levels and multiple embolic infarctions in most of our patients. However, owing to the presence of multiple vascular risk factors in most stroke patients, our data cannot confirm a causal relationship between SARS-CoV-2 infection and stroke.

Typical symptoms of COVID-19 include fever, cough, sputum, shortness of breath, fatigue, and diarrhea. In particular, it invades the lungs, causing severe acute respiratory distress syndrome (ARDS), respiratory failure, and death.¹¹ Most of the patients included in our

study complained of fever and/or cough, two of whom required mechanical ventilation for ARDS. Notably, in four of the five patients, SARS-CoV-2 infection was confirmed after stroke diagnosis in the emergency room. In other words, despite SARS-CoV-2 positivity, they had no apparent COVID-19-related symptoms and visited the emergency room owing to stroke-related symptoms. In fact, one patient (Patient 3) had no COVID-19 related symptoms even after admission. Hence, the attending medical staff members were quarantined for 2 weeks, and the inspection equipment was disinfected before reusing to prevent the spread of infection. In the emergency room, medical spaces for COVID-19 positive, COVID-19 negative and suspected COVID-19 patients should be highly compartmentalized. Most importantly, patients and medical staffs should wear recommended personal protection equipment such as respirators, eye protection, gowns, and gloves.

Stroke patients are reluctant to go to the hospital for fear of contracting the virus and are ill-served by emergency responses that prioritize the infectious diseases. Because all efforts were concentrated on COVID-19 treatment, stroke evaluation was improperly performed in the cases presented here. Patient 1 did not undergo brain imaging after the relapse of stroke symptoms, and Patient 5 did not undergo brain angiography. Only one of the five patients (Patient 3) underwent TTE. Moreover, the mean time from symptom onset to emergency room arrival was 22 hours in our study. This is far longer than the median time of 6.2 hours reported by the Clinical Research Collaboration for Stroke in Korea statistics in 2018.¹² Hence, acute treatment for ischemic stroke was delayed.

The control of COVID-19 is very important, but at the same time, stroke management should not be neglected. Recently, consensus-reached recommendations for delivering high quality treatments to stroke patients during the COVID-19 pandemic have been proposed.¹³ The main limitation of this study is the small number of patients. Hence, studies with larger sample sizes are needed to confirm our conjectures. However, our findings provide early insights into stroke and stroke care in COVID-19 patients in epidemic conditions.

Ethics statement

This case was reviewed and approved by the Institutional Review Board (IRB) of Keimyung University Dongsan Hostpial (IRB No. 2020-08-044). Requirement for informed consent was waived after review of IRB because it was practically impossible and this study was of retrospective design.

REFERENCES

- Jin H, Hong C, Chen S, Zhou Y, Wang Y, Mao L, et al. Consensus for prevention and management of coronavirus disease 2019 (COVID-19) for neurologists. *Stroke Vasc Neurol* 2020;5(2):146-51.
 PUBMED | CROSSREF
- Kim ES, Chin BS, Kang CK, Kim NJ, Kang YM, Choi JP, et al. Clinical course and outcomes of patients with severe acute respiratory syndrome coronavirus 2 infection: a preliminary report of the first 28 patients from the Korean cohort study on COVID-19. *J Korean Med Sci* 2020;35(13):e142.
- Beyrouti R, Adams ME, Benjamin L, Cohen H, Farmer SF, Goh YY, et al. Characteristics of ischaemic stroke associated with COVID-19. *J Neurol Neurosurg Psychiatry* 2020;91(8):889-91.
 PUBMED | CROSSREF
- Oxley TJ, Mocco J, Majidi S, Kellner CP, Shoirah H, Singh IP, et al. Large-vessel stroke as a presenting feature of Covid-19 in the young. *N Engl J Med* 2020;382(20):e60.
 PUBMED | CROSSREF

- Ministry of the Interior and Safety. Coronavirus Disease-19, Republic of Korea. http://ncov.mohw.go.kr/ en. Updated 2020. Accessed March 3, 2020.
- Sung HK, Kim JY, Heo J, Seo H, Jang YS, Kim H, et al. Clinical course and outcomes of 3,060 patients with coronavirus disease 2019 in Korea, January–May 2020. *J Korean Med Sci* 2020;35(30):e280.
 PUBMED | CROSSREF
- Baig AM, Khaleeq A, Ali U, Syeda H. Evidence of the COVID-19 virus targeting the CNS: tissue distribution, host-virus interaction, and proposed neurotropic mechanisms. *ACS Chem Neurosci* 2020;11(7):995-8.
 PUBMED | CROSSREF
- 8. Hess DC, Eldahshan W, Rutkowski E. COVID-19-related stroke. *Transl Stroke Res* 2020;11(3):322-5. PUBMED | CROSSREF
- Tang N, Bai H, Chen X, Gong J, Li D, Sun Z. Anticoagulant treatment is associated with decreased mortality in severe coronavirus disease 2019 patients with coagulopathy. *J Thromb Haemost* 2020;18(5):1094-9.
 PUBMED | CROSSREF
- Bikdeli B, Madhavan MV, Jimenez D, Chuich T, Dreyfus I, Driggin E, et al. COVID-19 and thrombotic or thromboembolic disease: implications for prevention, antithrombotic therapy, and follow-up: JACC State-of-the-Art Review. J Am Coll Cardiol 2020;75(23):2950-73.
 PUBMED | CROSSREF
- Zu ZY, Jiang MD, Xu PP, Chen W, Ni QQ, Lu GM, et al. Coronavirus disease 2019 (COVID-19): a perspective from China. *Radiology* 2020;296(2):E15-25.
 PUBMED | CROSSREF
- Kim JY, Kang K, Kang J, Koo J, Kim DH, Kim BJ, et al. Executive summary of stroke statistics in Korea 2018: a report from the Epidemiology Research Council of the Korean Stroke Society. *J Stroke* 2019;21(1):42-59.
 PUBMED | CROSSREF
- Kim BJ, Kim ES, Shin MJ, Kim HB, Lee HY, Hong KS, et al. Management of acute stroke patients amid the coronavirus disease 2019 pandemic: scientific statement of the Korean Stroke Society. *J Stroke* 2020;22(2):203-5.
 PUBMED | CROSSREF

https://jkms.org