

G OPEN ACCESS

Citation: Choi SW, Lee CE, Kim YC (2020) Intraocular pressure change with face-down positioning after macular hole surgery. PLoS ONE 15(11): e0242567. https://doi.org/10.1371/journal. pone.0242567

Editor: Michael Mimouni, University of Toronto, CANADA

Received: June 13, 2020

Accepted: November 4, 2020

Published: November 17, 2020

Copyright: © 2020 Choi et al. This is an open access article distributed under the terms of the Creative Commons Attribution License, which permits unrestricted use, distribution, and reproduction in any medium, provided the original author and source are credited.

Data Availability Statement: All relevant data are within the manuscript.

Funding: This work was supported by a National Research Foundation of Korea (NRF) grant funded by the Korean government (MSIP)(No. 2014R1A5A2010008). The sponsor had no role in the design or conduct of this research. <u>https://ernd.</u> <u>nrf.re.kr/index.do www.nrf.re.kr/index fund award:</u> YCK.

Competing interests: The authors have declared that no competing interests exist.

RESEARCH ARTICLE

Intraocular pressure change with face-down positioning after macular hole surgery

Sung Won Choi, Chong Eun Lee, Yu Cheol Kim *

Department of Ophthalmology, Keimyung University School of Medicine, Daegu, Republic of Korea

* eyedr@dsmc.or.kr

Abstract

This study evaluated changes in intraocular pressure (IOP) with face-down positioning (FDP) following surgical treatment of idiopathic macular hole. We retrospectively reviewed the records of 130 patients diagnosed with idiopathic macular hole who underwent pars plana vitrectomy (PPV) with intravitreal gas injection after fluid-gas exchange. We analyzed IOP changes in both eyes following FDP over the course of 7 days. The mean IOP of the operated eyes was 14.98±2.95 mmHg preoperatively and 16.82±3.12 and 15.57±6.10 mmHg on postoperative days 2 and 7, respectively. In contralateral eyes, the mean IOP changed from 14.78±3.15 mmHg preoperatively to 16.27±1.87 and 14.40±4.14 mmHg on postoperative days 2 and 7, respectively. On postoperative day 2, the IOP increased in both eyes compared to the preoperative values, but the increase was significant only in operated eyes (p = 0.039). In contralateral eyes, the IOP on postoperative day 7 was significantly decreased compared with that on postoperative day 2 (p = 0.021) and in eyes with an axial length > 23.0 mm, compared with the preoperative values (p = 0.042). The IOP of the operated eyes on postoperative day 7 was higher than that of the contralateral eyes (p = 0.039). Based on a short-term follow-up, FDP after PPV with intravitreal gas tamponade for the treatment of idiopathic macular hole may cause IOP elevation not only in the operated, but also in the contralateral eyes; the IOP increase in contralateral eyes was not as significant as that in operated eyes and was not maintained over 7 days after surgery; the IOP change seems to be affected by axial length and lens status.

Introduction

Idiopathic macular hole is a full-thickness defect of the retinal neurosensory layer caused by vitreous traction. Pars plana vitrectomy (PPV) combined with intravitreal gas tamponade and internal limiting membrane peeling is considered the standard treatment [1]. Since Kelly and Wendel [2] reported that face-down positioning (FDP) was necessary following macular hole surgery, it has become a routine postoperative procedure. Even though there is increasing evidence that short-term or no FDP may be equally effective, occasional cases were believed to need long-term FDP to close macular holes [3–5]. Regardless, controversy exists concerning its necessity and duration as FDP may induce complications, such as intraocular pressure

(IOP) increase, thrombosis, and embolism [6–9]. In particular, FDP can cause anterior movement of the iris-lens diaphragm, leading to narrowing of the anterior chamber angle, which causes a pupillary block and consequently increasing IOP. It has thus been used as a provocation test for angle-closure glaucoma [10].

Elevated IOP has been previously reported with FDP in operated eyes; however, few studies have investigated IOP changes in the contralateral eye after macular hole surgery. Lee and Kim [11] reported that bilateral acute angle-closure glaucoma developed after macular hole surgery and FDP was the single most important cause of IOP increase in both eyes. Therefore, we evaluated the IOP changes and related influencing factors both in the operated and contralateral eyes after PPV followed by FDP for idiopathic macular hole.

Materials and methods

We retrospectively reviewed the medical records of patients who underwent PPV with gas tamponade for the treatment of idiopathic macular hole from January 2010 to May 2018. This study was approved by Keimyung university Dongsan hospital Institutional Review Board (2018-11-038) and adhered to the tenets of the Declaration of Helsinki. All data were fully anonymized before we accessed them and the Institutional Review Board waived the requirement for informed consent.

Patients who had undergone intraocular surgery (other than uneventful cataract surgery in either eye) before macular hole surgery were excluded. Furthermore, we excluded patients with a history of refractive surgery, intraocular laser procedures, diabetic retinopathy, ocular trauma, a preoperative IOP exceeding 22 mmHg, or diagnosis of glaucoma in either eye.

Both eyes were examined before surgery, including best corrected visual acuity assessment, IOP measurement using a Goldmann applanation tonometer, slit lamp microscopy, and fundus examination. The macular hole was confirmed by optical coherence tomography (OCT) using swept-source OCT (DRI-OCT Triton, Topcon, Japan) or spectral domain OCT/scanning laser ophthalmoscopy (OTI, Ophthalmic Technology, Toronto, Ontario, Canada). Axial length was measured using an Axis II A-scan (Quantel Medical Inc., Bozeman MT, USA).

Macular hole surgery was performed by a single surgeon (YCK) using a standard three-port PPV, internal limiting membrane removal and complete fluid-gas exchange with shaving of the peripheral vitreous, followed by intravitreal gas injection using 20% sulfur hexafluoride gas or 12% perfluoropropane. From postoperative day 1, topical antibiotics (0.5% Moxifloxacin Hydrochloride, Vigamox[®], Alcon, Fort Worth, TX, USA) and topical steroids (1% Prednisolone Acetate, Pred forte[®], Allergan Inc., Irvine, CA, USA) were applied to the operated eye every two hours. All patients were instructed to maintain FDP for 7 days after surgery, and bilateral IOP was measured by Goldman applanation tonometry (GAT) on postoperative days 2 and 7. All patients maintained a sitting position for 5 minutes before measurement. If the IOP of the operated eye exceeded 22 mmHg, topical timolol/brimonidine fixed combination agent (Combigan ®, Allergan Inc., Irvine, CA, USA) was applied.

The IOP changes of the non-operated eye as well as the operated eye at each postoperative follow-up were evaluated because otherwise it would be difficult to rule out that the increase in IOP was related to surgery itself. Continuous variables are expressed as the mean \pm standard deviation. Variables were compared between groups using either an independent samples *t*-test or Mann-Whitney U test. Within-group comparisons were performed using a paired *t*-test, Kruskal-Wallis test, or Wilcoxon's sign rank test. A *p*-value less than 0.05 was considered statistically significant. Statistical analyses were performed using IBM SPSS Statistics version 22 (IBM Corp., Armonk, NY, USA).

		Total	Phakic	Pseudophakic	<i>p</i> -value*
No.	MH eye	130	84	46	
	Contralateral eye	130	78	52	
Mean age (y)	MH eye	67.43±8.15	66.54±7.70	70.68±9.02	0.035
	Contralateral eye	67.43±8.15	66.68±7.82	69.12±8.70	0.182
Axial length (mm)	MH eye	23.23±1.64	23.24±1.66	23.18±1.56	0.695
	Contralateral eye	23.23±3.64	23.26±1.28	23.14±2.46	0.019
IOP (mmHg)	MH eye	14.98±2.95	15.09±2.78	14.61±3.54	0.596
	Contralateral eye	14.78±3.15	14.96±2.71	15.05±3.49	0.696

Table 1. Preoperative patient data.

Values are presented as mean \pm standard deviation, unless otherwise indicated.

IOP = intraocular pressure, MH = macular hole.

* analyzed using the Mann-Whitney U test for comparison between phakic and pseudophakic eyes.

https://doi.org/10.1371/journal.pone.0242567.t001

Results

A total of 130 patients (mean age, 67.43 ± 8.15 years; 53 male and 77 female) who were diagnosed with monocular idiopathic macular hole and underwent surgical treatment were enrolled in this study. Among the operated eyes, there was no significant difference in the preoperative axial length or IOP between phakic and pseudophakic eyes. However, patients with phakic eyes were younger than those with pseudophakic eyes (p = 0.035). Among the contralateral eyes, the preoperative axial length was significantly shorter in pseudophakic eyes (p = 0.019, Table 1).

On postoperative day 2, at least 80% of the vitreous cavity was found to be filled with gas in each patient and the mean IOP was increased compared with the preoperative values in both eyes: from 14.98±2.95 mmHg to 16.82±3.12 mmHg in operated eyes and from 14.78±3.15 mmHg to 16.27±1.87 mmHg in contralateral eyes. However, the difference was significant only in the operated eyes (p = 0.039). The IOP increase was significantly greater in patients who received anti-glaucoma eye drops than in those who did not receive an IOP-lowering drug, both in the contralateral (p = 0.045) and operated eyes (p = 0.031, Table 2).

Table 2. Comparison of IOP in both eyes between the untreated group and the IOP control group according to the chronological change after operation.

		Postoperative day 2 (mmHg)	Pos	toperative day 7 (mmHg)	ΔIOP (mmHg)	ΔIOP (%)	<i>p</i> -value*
Macular hole eye	Total	16.82±3.12		15.57±6.10			0.341
	Untreated $(n = 82)$	14.31±2.84		14.46±4.55	0.22±3.24	4.15±2.86	0.452
	Treated $(n = 48)$	19.04±3.11		18.94±8.62	1.05 ± 4.21	8.43±5.24	0.136
p-value [†]		0.031		0.005	0.067	0.124	
Contralateral eye	Total	16.27±1.87		$14.40{\pm}4.14$			0.021
	Untreated (n = 82)	14.12±2.85		13.82±3.31	-0.65±2.53	-4.84±2.19	0.084
	Treated $(n = 48)$	18.05±2.94		16.13±5.72	-0.89±5.05	-5.41±2.81	0.041
<i>p</i> -value [†]		0.045		0.033	0.549	0.588	

Values are presented as mean ± standard deviation, unless otherwise indicated.

IOP = intraocular pressure.

* determined by an independent student *t*-test for comparison between postoperative day 2 and postoperative day 7

[†] determined by paired *t*-test for comparison between treated eyes and untreated eyes based on the postoperative day.

https://doi.org/10.1371/journal.pone.0242567.t002

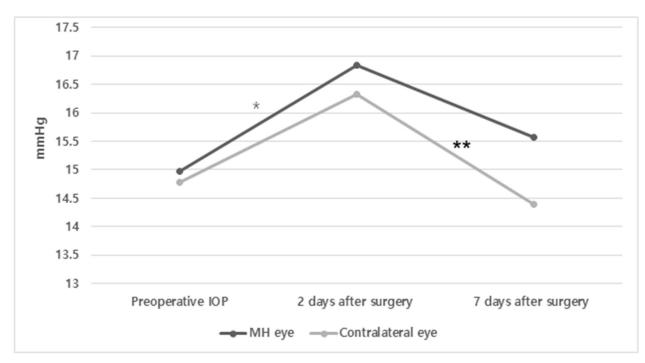

Fig 1. Comparison of the IOP in both eyes according to the chronological change after surgery. * There was a significant difference in the IOP between baseline and 2 days after surgery in operated eyes, paired *t*-test; p = 0.039. ** There was a significant difference in the IOP between 2 days and 7 days after surgery with FDP in contralateral eyes, paired *t*-test; p = 0.021. The IOP at 7 days after FDP was significantly different between operated and contralateral eyes (15.57±6.10 mmHg in operated eyes and 14.40±4.14 mmHg in contralateral eyes), paired *t*-test; p = 0.039. IOP = intraocular pressure; MH = macular hole; FDP = face-down positioning. Data are presented as the mean ± standard deviation.

https://doi.org/10.1371/journal.pone.0242567.g001

On postoperative day 7, every patient had sufficient gas volume to cover the macular hole; no one needed additional gas injection; there was a significant decrease in the IOP compared with that on postoperative day 2 in the contralateral eyes (p = 0.021, Fig 1). At this time point, the mean IOP was significantly lower in the contralateral than in the operated eyes (p = 0.039, Fig 1). In all patients who received anti-glaucoma treatment, the mean IOP decreased in both eyes, but the difference was significant only in the contralateral eyes (p = 0.041, Table 2).

Among contralateral eyes, compared with the preoperative values, the mean IOP was increased on postoperative day 7 in eyes with an axial length less than 23.0 mm, but there was no significant difference (p = 0.343), whereas in eyes with an axial length of 23.0 mm or more, there was a statistically significant decrease in the IOP after FDP (p = 0.042). Furthermore, the mean IOP in contralateral eyes on postoperative day 7 was increased in phakic eyes with an axial length less than 23.0 mm, but without a statistically significant difference (p = 0.582, Table 3). However, in phakic eyes with an axial length of 23.0 mm or more, the mean IOP statistically significantly decreased from 14.76±2.53 mmHg to 14.09±3.67 mmHg after FDP (p = 0.048). In phakic eyes, the preoperative IOP was not statistically lower when the axial length was 23.0 mm or longer (p = 0.039). The IOP of pseudophakic eyes with an axial length of 23.0 mm or more also decreased postoperatively, but there was no statistical difference (p = 0.621). In comparing the IOP in pseudophakic eyes according to the axial length, there was a significantly higher preoperative and postoperative IOP in eyes with an axial length of 23.0 mm or more than 23.0 mm (p = 0.003 and 0.005, respectively).

Among the 82 patients who did not receive anti-glaucoma eye drops, there was no significant difference between the preoperative and postoperative IOP values according to the axial

		Preoperative IOP (mmHg)	Postoperative IOP (mmHg)	ΔIOP (mmHg)	<i>p</i> -value
				ΔIOP (%)	
Total		14.78±3.15	14.40±4.14	-0.54±3.36	0.253
				-2.53±2.41	
Axial length					
<23 mm (n = 61)		14.61±3.21	14.69±4.87	-0.20±3.51	0.343
				-0.20±2.44	
≥23 mm (n = 69)		15.33±3.11	14.65±3.69	-0.68±3.18	0.042
				-3.44±2.25	
<i>p</i> -value [†]		0.231	0.846	0.576, 0.584	
Lens status					
Phakic (n = 78)		14.76±2.91	14.48±4.27	-0.50±3.35	0.065
				-2.49±2.49	
Pseudophakic (n = 52)		14.85±3.66	14.21±3.87	-0.64±3.42	0.356
				-2.61±2.50	
<i>p</i> -value [†]		0.998	0.990	0.735, 0.805	
Phakic (n = 78)	<23 mm (n = 36)	15.11±3.28	15.42±5.18	-0.08±3.73	0.582
				1.02±2.56	
	≥23 mm (n = 42)	14.76±2.53	14.09±3.67	-0.67±3.27	0.048
				-3.84±2.21	
<i>p</i> -value [†]		0.234	0.039	0.494, 0.358	
Pseudophakic (n = 52)	<23 mm (n = 32)	13.23±2.65	12.70±3.33	-0.54±2.90	0.474
				-3.13±2.31	
	≥23 mm (n = 20)	17.73±4.20	17.00±2.83	-0.73±2.94	0.621
				-1.78±1.68	
<i>p</i> -value [†]		0.003	0.005	0.995, 0.910	

Table 3. Comparison between preoperative and postoperative IOP values at 7 days after maintaining FDP in the contralateral eyes according to the lens status and axial length.

Values are presented as mean \pm standard deviation, unless otherwise indicated.

IOP = intraocular pressure, FDP = face down positioning.

* determined by an independent student *t*-test for comparison between preoperative and postoperative IOP.

[†] determined by a paired *t*-test for comparison based on axial length (23.0 mm) between phakic and pseudophakic eyes.

https://doi.org/10.1371/journal.pone.0242567.t003

length in both eyes. However, in the contralateral eyes, the IOP of pseudophakic eyes was significantly higher than that of phakic eyes when the axial length was 23.0 mm or more (p = 0.003, Table 4).

Discussion

In this study, we investigated the alterations in the IOP not only in the operated, but also in the contralateral eyes over 7 days after surgery followed by FDP, as well as the factors affecting the IOP change in the unoperated contralateral eyes. Maintaining FDP after gas injection can promote retinal adhesion and closure of the macular hole [12]. However, FDP may cause pupillary blockage due to anterior movement of the crystalline lens, which may lead to acute angle-clo-sure glaucoma [13]. Grant et al. [14] reported that an increase in the IOP of 5.2–7.6 mmHg could occur during FDP, while Han et al. [15] reported that the IOP increased to more than 30 mmHg in 35.6% of patients after PPV with intravitreal gas injection and that FDP introduces a possibility of IOP increase. Chen [16] noted that the IOP elevation is transient, with the highest mean values at 2–4 hours postoperatively, and lasts for up to 7 days after surgery. In agreement

		Preoperative IOP (mmHg)	Postoperative day 2	Postoperative day 7	p-value*	
			IOP (mmHg)	IOP (mmHg)		
Macular hole eye		15.01±3.12	16.82±3.12	14.93±4.58	0.425	
AL<23.0mm	Total	15.14±2.99	15.45±1.14	14.92±4.83	0.534	
	Phakic	14.40±3.06	14.62±2.88	13.88±3.07	0.124	
	Pseudophakic	13.75±4.27	16.28±5.26	13.00±1.83	0.088	
	p-value [†]	0.491	0.062	0.537		
AL≥23mm	Total	14.86±2.65	14.89±2.41	14.94±4.34	0.514	
	Phakic	14.76±2.66	14.21±2.35	14.80 ± 4.48	0.427	
	Pseudophakic	15.33±2.80	15.13±1.84	15.67±3.88	0.625	
	p-value [†]	0.493	0.354	0.756		
Contralateral eye		14.63±2.54	16.27±1.87	14.07±3.11	0.124	
AL<23.0mm	Total	14.38±3.15	14.35±4.23	13.89±3.05	0.262	
	Phakic	14.82±3.25	15.13±3.74	14.35±2.86	0.134	
	Pseudophakic	13.23±2.65	13.37±3.22	12.69±3.33	0.264	
	p-value [†]	0.138	0.084	0.141		
AL≥23mm	Total	14.87±2.72	15.11±2.14	14.24±3.62	0.221	
	Phakic	14.45±2.61	14.87±3.65	13.65±3.63	0.374	
	Pseudophakic	16.71±2.27	15.35±4.19	16.86±2.27	0.365	
	p-value [†]	0.053	0.093	0.003		

Table 4. Change in the intraocular pressure in both eyes in patients without anti-glaucoma treatment.

Values are presented as mean ± standard deviation, unless otherwise indicated.

IOP = intraocular pressure, AL = axial length.

*Kruskal-Wallis test for comparison of preoperative and 2- and 7-day postoperative intraocular pressure in phakic and pseudophakic eyes

[†]: Wilcoxon sign rank test for comparison between phakic and pseudophakic eyes.

https://doi.org/10.1371/journal.pone.0242567.t004

with these previous findings, in our study, there was an increase in the IOP in both eyes until 2 days after surgery.

In the present study, the IOP increased after surgery in both eyes; however, the degree of elevation was higher in the operated eyes. There was a significant increase in the IOP in operated eyes between baseline and postoperative day 2, which seems to be due to the effect of surgery itself, such as corneal edema or postoperative inflammation. In addition, as noted in previous studies [17–19], the IOP increase in surgically treated eyes could be attributed to the influence of FDP. Furthermore, the IOP significantly decreased between postoperative days 2 and 7 in both eyes, but the degree of descent was higher in the contralateral eyes. From postoperative day 2, anti-glaucoma eye drops were applied to operated eyes when the IOP exceeded 22 mmHg. Previous studies have reported that the beta-blocker used to control IOP elevation in operated eyes may regulate IOP not only in the operated, but also in the contralateral eyes [20, 21]. This is thought to be due to the anti-glaucoma effect of the eye drops, which manifests in both eyes when they are used on either unilateral eye [22].

Further, we found that the IOP was elevated at postoperative day 7 compared with the preoperative values in the operated eyes; however, there was no significant difference. Moreover, there was no IOP increase in the contralateral eyes. In addition, there was a significant difference in the IOP between the two eyes at 7 days after FDP, while there was no difference before surgery. In this study, IOP increase was not observed in the contralateral eyes at postoperative day 7, which differed from the findings of previous studies [23, 24] that reported that IOP changes were most affected by changes in the suprachoroidal pressure induced by changes in body position. However, the changes in the IOP according to the posture were not significantly greater in normal eyes compared with those in eyes with glaucoma [25]. In addition, in normal eyes, it has been reported that the difference in the IOP according to the posture was within the range of 0.3–6.0 mmHg on average [26], but this difference varies from study to study [27]. Therefore, the absence of elevated IOP even after 7 days after FDP in the treatment-naïve contralateral eyes shows that body positioning may not have a profound influence on the IOP in treatment-naïve eyes. However, we measured the IOP after patients remained in the sitting position for 5 minutes and included patients who used anti-glaucoma eye drops from 2 days after surgery, which might have affected the results. Furthermore, the reason why the IOP increased until 2 days after surgery and decreased thereafter was considered to be that FDP was well maintained until the second day after surgery. However, patients may find it difficult to maintain prone position as Ellis and Baines [28] reported that 54% of the patients had difficult position, as it has been reported in a previous study that the IOP rises less in such position [29].

We further investigated the factors affecting the IOP in the contralateral eyes by examining the difference in the IOP according to the axial length and lens status. In patients with an axial length less than 23.0 mm, which can cause angle-closure glaucoma [30, 31], the IOP was increased after FDP, but without a significant difference. In patients with an axial length of 23.0 mm or more, there was a significant decrease in the IOP 7 days after FDP. The possible reason for this reduction in IOP after FDP in the contralateral eyes with an axial length of 23.0 mm or more could be that the anterior chamber angle was reopened when the body position was changed to measure the IOP, resulting in a relatively increased anterior chamber depth, leading to the IOP being restored to its baseline values. Thus, the reason is thought to be the increase in space caused by the posture change, which may buffer the blood flow alteration. With respect to the lens status, in phakic eves, there was no statistical difference in the preoperative IOP according to the axial length, but the postoperative IOP was significantly lower in eves with an axial length of more than 23.0 mm. Likewise, when maintaining FDP, there might be an increase in IOP, even in the contralateral eyes, and the effect seemed to be greater when the axial length was shorter in this study. In addition, the change in the IOP between pre- and post-surgery was significantly greater in phakic contralateral eyes with an axial length longer than 23.0 mm. In this study, there was no significant difference in the IOP between phakic and pseudophakic eyes, both among the operated and the contralateral eyes.

We also found a significant decrease in the IOP after FDP in phakic eyes. The positional IOP change has been reported to be more significant in phakic than in pseudophakic eyes [32]. We observed no significant change according to the posture change in pseudophakic eyes, but there was a significant decrease of IOP in phakic eyes with an axial length of 23.0 mm or more. This might be due to the effect of lens vault on the anterior chamber depth, which causes a possibility for pupillary block, as reported previously [33]. However, the decreased IOP after FDP was thought to be due to the effects of the long axial length, which served as a buffer, and the anti-glaucoma eye drops. Although anti-glaucoma eye drops were applied only to the operated eyes, the IOP in the contralateral eyes was also significantly decreased at postoperative day 7 compared with that at postoperative day 2. This effect was thought to have contributed to lowering the contralateral IOP in cases where the axial length was longer than 23.0 mm, as well as to the absence of IOP elevation despite the FDP. After maintaining FDP, the IOP may be elevated. In the case of a long axial length, where there is a larger range of buffer action, and in phakic eyes within a larger range of IOP change, there was no IOP increase when in a sitting position and with the use of anti-glaucoma eye drops. On the other hand, in case of a short axial length, the FDP may lead to increased IOP.

The limitations in this study include the small number of enrolled patients and the lack of angle evaluation by using anterior segment OCT or gonioscopy. In addition, we could not confirm compliance with FDP, and the follow-up period was short. Further research regarding whether IOP can be used as indirect assessor of compliance to FDP is also warranted.

In conclusion, based on a short-term follow up, FDP after PPV with intravitreal gas tamponade for the treatment of idiopathic macular hole may cause IOP elevation not only in the operated, but also in the contralateral eyes; the IOP increase in contralateral eyes is temporary and less than that in operated eyes and is not maintained until 7 days after surgery; the IOP change seems to be affected by axial length and lens status.

Author Contributions

Conceptualization: Yu Cheol Kim.

Data curation: Sung Won Choi.

Formal analysis: Sung Won Choi.

Investigation: Sung Won Choi, Chong Eun Lee, Yu Cheol Kim.

Methodology: Chong Eun Lee, Yu Cheol Kim.

Project administration: Sung Won Choi, Yu Cheol Kim.

Resources: Sung Won Choi, Yu Cheol Kim.

Software: Yu Cheol Kim.

Supervision: Yu Cheol Kim.

Validation: Sung Won Choi, Chong Eun Lee.

Writing - original draft: Sung Won Choi, Chong Eun Lee.

Writing - review & editing: Chong Eun Lee, Yu Cheol Kim.

References

- Johnson RN, Gass JD. Idiopathic macular holes. Observations, stages of formation, and implications for surgical intervention. Ophthalmology. 1988; 95(7): 917–924. https://doi.org/10.1016/s0161-6420 (88)33075-7 PMID: 3174041
- Kelly NE, Wendel RT. Vitreous surgery for idiopathic macular holes. Results of a pilot study. Arch Ophthalmol. 1991; 109(5): 654–659. https://doi.org/10.1001/archopht.1991.01080050068031 PMID: 2025167
- Nadal J, Delas B, Pinero A. Vitrectomy without face-down posturing for idiopathic macular holes. Retina. 2012; 32: 918–921. https://doi.org/10.1097/IAE.0b013e318229b20e PMID: 22080914
- Iwase T, Sugiyama K. Additional gas injection after failed macular hole surgery with internal limiting membrane peeling. Clin Experiment Ophthalmol. 2007; 35: 214–219. https://doi.org/10.1111/j.1442-9071.2007.01455.x PMID: 17430506
- Ohana E, Blumenkranz MS. Treatment of reopened macular hole after vitrectomy by laser and outpatient fluid-gas exchange. Ophthalmology. 1998; 105: 1398–1403. https://doi.org/10.1016/S0161-6420 (98)98019-8 PMID: 9709749
- Holekamp NM, Meredith TA, Landers MB, Snyder WB, Thompson JT, Berman AJ, et al. Ulnar neuropathy as a complication of macular hole surgery. Arch Ophthalmol. 1999; 117(12): 1607–1610. Eub https://doi.org/10.1001/archopht.117.12.1607 PMID: 10604664
- Eckardt C, Eckert T, Eckardt U, Porkert U, Gesser C. Macular hole surgery with air tamponade and optical coherence tomography-based duration of face-down positioning. Retina. 2008; 28(8): 1087–1096. https://doi.org/10.1097/IAE.0b013e318185fb5f PMID: 18779715
- Mittra RA, Kim JE, Han DP, Pollack JS. Sustained postoperative face-down positioning is unnecessary for successful macular hole surgery. Br J Ophthalmol. 2009; 93(5): 664–666. https://doi.org/10.1136/ bjo.2008.148544 PMID: 19168466

- Tatham A, Banerjee S. Face-down posturing after macular hole surgery: a meta-analysis. Br J Ophthalmol. 2010; 94(5): 626–631. https://doi.org/10.1136/bjo.2009.163741 PMID: 19767335
- Harris LS, Galin MA. Prone provocative testing for narrow angle glaucoma. Arch Ophthalmol. 1972; 87 (5): 493–496. https://doi.org/10.1001/archopht.1972.01000020495001 PMID: 5028090
- Lee CE, Kim YC. Bilateral acute angle-closure glaucoma after macular hole surgery. Korean J Ophthalmol. 2019; 33(1): 101–102. https://doi.org/10.3341/kjo.2018.0061 PMID: 30746920
- Thompson JT, Smiddy WE, Glaser BM, Sjaarda RN, Flynn HW Jr., Intraocular tamponade duration and success of macular hole surgery. Retina. 1996; 16(5): 373–382. <u>https://doi.org/10.1097/00006982-199616050-00002 PMID: 8912962</u>
- Hyams SW, Friedman Z, Neumann E. Elevated intraocular pressure in the prone position. A new provocative test for angle-closure glaucoma. Am J Ophthalmol. 1968; 66(4): 661–672. <u>https://doi.org/10.1016/0002-9394(68)91287-7 PMID: 5729584</u>
- Grant GP, Szirth BC, Bennett HL, Huang SS, Thaker RS, Heary RF, et al. Effects of prone and reverse trendelenburg positioning on ocular parameters. Anesthesiology. 2010; 112(1): 57–65. https://doi.org/ 10.1097/ALN.0b013e3181c294e1 PMID: 19996956
- Han DP, Lewis H, Lambrou FH Jr., Mieler WF, Hartz A. Mechanisms of intraocular pressure elevation after pars plana vitrectomy. Ophthalmology. 1989; 96(9): 1357–1362. <u>https://doi.org/10.1016/s0161-6420(89)32715-1</u> PMID: 2780005
- Chen PP, Thompson JT. Risk factors for elevated intraocular pressure after the use of intraocular gases in vitreoretinal surgery. Ophthalmic Surg Lasers. 1997; 28(1): 37–42. PMID: 9031303
- Al-Jazzaf AM, Netland PA, Charles S. Incidence and management of elevated intraocular pressure after silicone oil injection. J Glaucoma. 2005; 14(1): 40–46. https://doi.org/10.1097/01.ijg.0000145811. 62095.fa PMID: 15650603
- Miele A, Govetto A, Fumagalli C, Donati S, Biagini I, Azzolini C, et al. Ocular hypertension and glaucom following vitrectomy: A Systematic review. Retina. 2018; 38(5): 883–890. <u>https://doi.org/10.1097/IAE.</u> 000000000001651 PMID: 28426628
- Chen X, Yao Y, Hao X, Liu X, Liu T. A comparative study of vitrectomy combined with internal limiting membrane peeling for the treatment of idiopathic macular hole with air or C3F8 intraocular tamponade. J Ophthalmol. 2018; 2018:1672501. https://doi.org/10.1155/2018/1672501 PMID: 30057803
- Zimmerman TJ, Kaufman HE. Timolol. A beta-adrenergic blocking agent for the treatment of glaucoma. Arch Ophthalmol. 1977; 95(4): 601–604. https://doi.org/10.1001/archopht.1977.04450040067008 PMID: 322648
- Dunham CN, Spaide RF, Dunham G. The contralateral reduction of intraocular pressure by timolol. Br J Ophthalmol. 1994; 78(1): 38–40. https://doi.org/10.1136/bjo.78.1.38 PMID: 8110696
- Piltz J, Gross R, Shin DH, Beiser JA, Dorr DA, Kass MA, et al. Contralateral effect of topical beta-adrenergic antagonists in initial one-eyed trials in the ocular hypertension treatment study. Am J Ophthalmol. 2000; 130(4): 441–453. https://doi.org/10.1016/s0002-9394(00)00527-4 PMID: 11024416
- Tsukahara S, Sasaki T. Postural change of IOP in normal persons and in patients with primary wide open-angle glaucoma and low-tension glaucoma. Br J Ophthalmol. 1984; 68(6): 389–392. <u>https://doi.org/10.1136/bjo.68.6.389</u> PMID: 6722071
- Carlson KH, McLaren JW, Topper JE, Brubaker RF. Effect of body position on intraocular pressure and aqueous flow. Invest Ophthalmol Vis Sci. 1987; 28(8): 1346–1352. PMID: 3610552
- Sawada A, Yamamoto T. Posture-induced intraocular pressure changes in eyes with open-angle glaucoma, primary angle closure with or without glaucoma medications, and control eyes. Invest Ophthalmol Vis Sci. 2012; 53(12): 7631–7635. https://doi.org/10.1167/iovs.12-10454 PMID: 23099489
- Blondeau P, Tétrault JP, Papamarkakis C. Diurnal variation of episcleral venous pressure in healthy patients: a pilot study. J Glaucoma. 2001; 10(1): 18–24. <u>https://doi.org/10.1097/00061198-200102000-00005</u> PMID: 11219634
- Jain MR, Marmion VJ. Rapid pneumatic and Mackey-Marg applanation tonometry to evaluate the postural effect on intraocular pressure. Br J Ophthalmol. 1976; 60(10): 687–693. <u>https://doi.org/10.1136/ bjo.60.10.687</u> PMID: 1009040
- Ellis JD, Baines PS. Patient perspectives on macular hole surgery. Ophthalmology. 2002; 109(4): 622– 623. https://doi.org/10.1016/s0161-6420(01)00957-5 PMID: 11927402
- Sedgewick JH, Sedgewick JA, Sedgewick BA, Ekmekci B. Effects of different sleeping positions on intraocular pressure in secondary open-angle glaucoma and glaucoma suspect patients. Clin Ophthalmol. 2018; 12: 1347–1357. https://doi.org/10.2147/OPTH.S163319 PMID: 30122886
- George R, Paul PG, Baskaran M, Ramesh SV, Raju P, Arvind H, et al. Ocular biometry in occludable angles and angle closure glaucoma: a population based survey. Br J Ophthalmol. 2003; 87(4): 399– 402. https://doi.org/10.1136/bjo.87.4.399 PMID: 12642298

- Sherpa D, Badhu BP. Association between axial length of the eye and primary angle closure glaucoma. Kathmandu Univ Med J (KUMJ). 2008; 6(23): 361–363. https://doi.org/10.3126/kumj.v6i3.1712 PMID: 20071819
- Kim KS, Kim JM, Park KH, Choi CY, Chang HR. The effect of cataract surgery on diurnal intraocular pressure fluctuation. J Glaucoma. 2009; 18(5): 399–402. https://doi.org/10.1097/IJG. 0b013e3181879e89 PMID: 19525732
- Li F, Li H, Yang J, Liu J, Aung T, Zhang X. Upside-down position leads to choroidal expansion and anterior chamber shallowing: OCT study. Br J Ophthalmol. 2020; 104(6): 790–794. https://doi.org/10.1136/ bjophthalmol-2019-314418 PMID: 31519546