World Journal of *Gastroenterology*

World J Gastroenterol 2022 March 28; 28(12): 1187-1287





Published by Baishideng Publishing Group Inc

JG \mathcal{N}

World Journal of VVoriu jour. Gastroenterology

Contents

Weekly Volume 28 Number 12 March 28, 2022

REVIEW

- 1187 Epidemiology of stomach cancer Ilic M, Ilic I
- 1204 Antibiotics, gut microbiota, and irritable bowel syndrome: What are the relations? Mamieva Z, Poluektova E, Svistushkin V, Sobolev V, Shifrin O, Guarner F, Ivashkin V

MINIREVIEWS

- 1220 Emerging role of colorectal mucus in gastroenterology diagnostics Nooredinvand HA, Poullis A
- 1226 Similarities, differences, and possible interactions between hepatitis E and hepatitis C viruses: Relevance for research and clinical practice

Marascio N, Rotundo S, Quirino A, Matera G, Liberto MC, Costa C, Russo A, Trecarichi EM, Torti C

ORIGINAL ARTICLE

Basic Study

- 1239 Spinal anesthesia alleviates dextran sodium sulfate-induced colitis by modulating the gut microbiota Hong Y, Zhao J, Chen YR, Huang ZH, Hou LD, Shen B, Xin Y
- 1257 Microbiologic risk factors of recurrent choledocholithiasis post-endoscopic sphincterotomy Li Y, Tan WH, Wu JC, Huang ZX, Shang YY, Liang B, Chen JH, Pang R, Xie XQ, Zhang JM, Ding Y, Xue L, Chen MT, Wang J, Wu QP

Retrospective Study

1272 Epidemiological, clinical, and histological presentation of celiac disease in Northwest China Wang M, Kong WJ, Feng Y, Lu JJ, Hui WJ, Liu WD, Li ZQ, Shi T, Cui M, Sun ZZ, Gao F

LETTER TO THE EDITOR

1284 Near-infrared fluorescence imaging guided surgery in colorectal surgery Bae SU



Contents

Weekly Volume 28 Number 12 March 28, 2022

ABOUT COVER

Editorial Board Member of World Journal of Gastroenterology, Saburo Matsubara, MD, PhD, Associate Professor, Department of Gastroenterology and Hepatology, Saitama Medical Center, Saitama Medical University, 1981, Kamoda, Kawagoe-shi, Saitama 350-8550, Japan. saburom@saitama-med.ac.jp

AIMS AND SCOPE

The primary aim of World Journal of Gastroenterology (WJG, World J Gastroenterol) is to provide scholars and readers from various fields of gastroenterology and hepatology with a platform to publish high-quality basic and clinical research articles and communicate their research findings online. WJG mainly publishes articles reporting research results and findings obtained in the field of gastroenterology and hepatology and covering a wide range of topics including gastroenterology, hepatology, gastrointestinal endoscopy, gastrointestinal surgery, gastrointestinal oncology, and pediatric gastroenterology.

INDEXING/ABSTRACTING

The WJG is now indexed in Current Contents®/Clinical Medicine, Science Citation Index Expanded (also known as SciSearch®), Journal Citation Reports®, Index Medicus, MEDLINE, PubMed, PubMed Central, and Scopus. The 2021 edition of Journal Citation Report® cites the 2020 impact factor (IF) for WJG as 5.742; Journal Citation Indicator: 0.79; IF without journal self cites: 5.590; 5-year IF: 5.044; Ranking: 28 among 92 journals in gastroenterology and hepatology; and Quartile category: Q2. The WJG's CiteScore for 2020 is 6.9 and Scopus CiteScore rank 2020: Gastroenterology is 19/136.

RESPONSIBLE EDITORS FOR THIS ISSUE

Production Editor: Hua-Ge Yu; Production Department Director: Xu Guo; Editorial Office Director: Ze-Mao Gong,

NAME OF JOURNAL	INSTRUCTIONS TO AUTHORS
World Journal of Gastroenterology	https://www.wjgnet.com/bpg/gerinfo/204
ISSN	GUIDELINES FOR ETHICS DOCUMENTS
ISSN 1007-9327 (print) ISSN 2219-2840 (online)	https://www.wignet.com/bpg/GerInfo/287
LAUNCH DATE	GUIDELINES FOR NON-NATIVE SPEAKERS OF ENGLISH
October 1, 1995	https://www.wignet.com/bpg/gerinfo/240
FREQUENCY	PUBLICATION ETHICS
Weekly	https://www.wignet.com/bpg/GerInfo/288
EDITORS-IN-CHIEF	PUBLICATION MISCONDUCT
Andrzej S Tarnawski	https://www.wignet.com/bpg/gerinfo/208
EDITORIAL BOARD MEMBERS	ARTICLE PROCESSING CHARGE
http://www.wjgnet.com/1007-9327/editorialboard.htm PUBLICATION DATE	https://www.wjgnet.com/bpg/gerinfo/242 STEPS FOR SUBMITTING MANUSCRIPTS
March 28, 2022 COPYRIGHT	https://www.wjgnet.com/bpg/GerInfo/239 ONLINE SUBMISSION
© 2022 Baishideng Publishing Group Inc	https://www.f6publishing.com

© 2022 Baishideng Publishing Group Inc. All rights reserved. 7041 Koll Center Parkway, Suite 160, Pleasanton, CA 94566, USA E-mail: bpgoffice@wjgnet.com https://www.wjgnet.com



WÜ

World Journal of *Gastroenterology*

Submit a Manuscript: https://www.f6publishing.com

World J Gastroenterol 2022 March 28; 28(12): 1284-1287

DOI: 10.3748/wjg.v28.i12.1284

ISSN 1007-9327 (print) ISSN 2219-2840 (online)

LETTER TO THE EDITOR

Near-infrared fluorescence imaging guided surgery in colorectal surgery

Sung Uk Bae

Specialty type: Gastroenterology and hepatology

Provenance and peer review: Invited article; Externally peer reviewed.

Peer-review model: Single blind

Peer-review report's scientific quality classification

Grade A (Excellent): 0 Grade B (Very good): B Grade C (Good): C Grade D (Fair): 0 Grade E (Poor): 0

P-Reviewer: Li M, Luo ZW

Received: March 28, 2022 Peer-review started: September 2, 2021 First decision: September 29, 2021 Revised: March 28, 2022 Accepted: February 23, 2022 Article in press: February 23, 2022 Published online: March 28, 2022



Sung Uk Bae, Department of Surgery, School of Medicine, Dongsan Medical Center, Keimyung University, Daegu 700-712, South Korea

Corresponding author: Sung Uk Bae, PhD, Professor, Department of Surgery, School of Medicine, Dongsan Medical Center, Keimyung University, 194 Dongsan-Dong, Jung-Gu, Daegu 700-712, South Korea. sabiston0000@hanmail.net

Abstract

Near infrared fluorescence using indocyanine green is beneficial for visual assessment of blood vessels, blood flow, and tissue perfusion, sentinel lymph node biopsy, lymph node road mapping, identification of the vascular system round the major vessels, and the detection of ureters in order to reduce the risk of iatrogenic ureteral lesions in colorectal surgery.

Key Words: Fluorescence; Enhanced reality; Anastomotic leak; Lymph node; Anastomosis

©The Author(s) 2022. Published by Baishideng Publishing Group Inc. All rights reserved.

Core Tip: Near infrared fluorescence technique using indocyanine green can be used in estimation of intestinal vascularization to detect areas of poor perfusion for preventing anastomotic leakage, the visualization of sentinel lymphatic drainage and peritoneal metastases, and the detection of ureters in order to reduce the risk of iatrogenic ureteral lesions in colorectal surgery. Additionally, this technique can be used in identifying suspected lymph nodes and preventing their incomplete dissection during lateral pelvic lymph node dissection and D3 Lymphadenectomy for rectal cancer and right-sided colon cancer, respectively, and in identification of the vascular system round the major vessels.

Citation: Bae SU. Near-infrared fluorescence imaging guided surgery in colorectal surgery. World J Gastroenterol 2022; 28(12): 1284-1287 URL: https://www.wjgnet.com/1007-9327/full/v28/i12/1284.htm DOI: https://dx.doi.org/10.3748/wjg.v28.i12.1284

Zaishidena® WJG | https://www.wjgnet.com

TO THE EDITOR

Indocyanine green (ICG) emits an infrared signal when excited by laser light in situ, which can be detected with near infrared fluorescence (NIF) camera. NIF imaging uses laser technology to activate an intravenously delivered agent, ICG, which rapidly binds to plasma proteins. This allows ICG to remain predominantly in visual assessment of blood vessels, blood flow, and tissue perfusion, sentinel lymph node biopsy and lymph node road mapping[1,2].

In this issue of World Journal of World Journal of Gastroenterology, the review article by Zocola et al [3] highlights the role of NIF in colorectal surgery. They reviewed the literature regarding NIF for three main indications including the estimation of intestinal vascularization to detect areas of poor perfusion for preventing anastomotic leakage, the visualization of sentinel lymphatic drainage and peritoneal metastases, and the detection of ureters in order to reduce the risk of iatrogenic ureteral lesions in colorectal surgery.

NIF in conjunction with ICG allows for visualization of the microcirculation before formation of the anastomosis, thereby allowing the surgeon to choose the point of transaction at an optimally perfused area (Figure 1). Zocola *et al*[3] intensively reviewed the role of NIF in the intraoperative bowel viability assessment to prevent anastomotic leaks. They divided the retrospective cohort study and prospective randomized controlled study and reviewed the effectiveness of NIF in reducing anastomotic leakage.

Regarding the role of NIF with ICG to detect metastatic lymph node, Zocola et al^[3] reviewed studies on the identification of sentinel lymph node and mapping additional lymph nodes outside of the proposed resection margins to achieve radical lymphadenectomy for curative surgery (Figure 2). In addition to the studies mentioned by Zocola et al[3], I would like to mention some recent studies related to this issue. One of the issues related to radical lymphadenectomy in colorectal cancer is lateral pelvic node dissection (LPND), and recent introductions and data on this procedure using NIF have been reported. Kim et al[4] demonstrated a novel application of NIF using ICG during robotic total mesorectal excision (TME) with LPND to identify suspected lateral pelvic lymph nodes and prevent their incomplete dissection. They injected ICG at a dose of 2.5 mg around the tumor transanally before surgery and NIF imaging-guided robotic TME with lateral pelvic lymphadenectomy allowed the surgeon to identify lymph nodes and lymphatic flow of rectal cance. Zhou et al[5] compared patients who underwent TME and LPND with NIF technique (n = 12) and patients who received conventional TME and LPND without NIF-guided imaging (n = 30). They reported that the NIF group had significantly lower intraoperative blood loss (55.8 \pm 37.5 mL vs 108.0 \pm 52.7 mL, P = 0.003) and a significantly larger number of lateral pelvic nodes harvested (11.5 \pm 5.9 vs 7.1 \pm 4.8, P = 0.017), and lateral pelvic lymph nodes from two patients in the NIF group remained during LPND. Additionally, Park et al[6] and Bae et al[7] used NIF technique for colorectal cancer surgery is D3 Lymphadenectomy, especially in right-sided colon cancer. Park et al[6] injected ICG around the tumor for visualization of lymphatic flow and lymph nodes and demonstrated the numbers of apical lymph nodes (14 vs 7, P < 0.001) and total harvested lymph nodes (39 vs 30, P = 0.003) were significantly higher in the NIF group than in the conventional group.

When injected intravenously, ICG rapidly binds to plasma proteins and remains predominantly in the vasculature. Although there was no mention in the review article, NIF angiography can be used in identification of the vascular system (Figure 3). ICG can be easily injected into the blood circulation during surgery, when the blood vessels are exposed, to allow direct visual observation. Bae et al[8,9] included 11 patients who underwent a robotic TME with preservation of the left colic artery for rectal cancer using NIF technique. The optimal point of division was then chosen by the surgeon under NIF imaging that facilitated the identification of the left colic branch of the inferior mesenteric artery (IMA). In addition, NIF imaging was used for the identification of the collateral vessels (Arc of Riolan) around the inferior mesenteric vein in their study. The left colic artery branches mainly at the Griffith point (watershed), which is located in the splenic bend where the left branch of the middle colic and the ascending branch of the left colic join. This area is vulnerable to injury and ischemia during surgery due to poor blood supply. For this reason, great care must be taken not to interfere with the bifurcation of the left colic artery. Real-time identification of collateral vessels using NIF technology can help implement safe low ligation of the IMA while preventing damage to these vessels. For now, it remains a linear graded outcome that requires subjective interpretation of the demarcation point between sufficient and insufficient perfusion and perfusion is assessed is based on a subjective qualitative impression of the surgeon. Quantitative analysis of NIF images is desirable but not currently available in robotic or laparoscopic systems. Son *et al*^[10] performed quantitative evaluation of colon perfusion patterns using NIF angiography to find the most reliable predictive factor of anastomotic complications after laparoscopic colorectal surgery. They found that the fluorescence slope, T1/2MAX, and time ratio were related with anastomotic complications and those complications were significantly correlated with the novel factor time ratio (> 0.6) as the most reliable predictor of perfusion and anastomotic complications. Recently, Han et al [11] compared the changes in perfusion status between high tie and low tie through quantitative evaluation of ICG using NIF technique. They demonstrated that T_max increased and Slope_max decreased significantly in the high tie group after IMA ligation, whereas the intensity of perfusion status (F_max), which indicates the intensity of perfusion, did not change according to the level of IMA ligation. They suggested that the speed of blood perfusion could be more delayed after



WJG | https://www.wjgnet.com

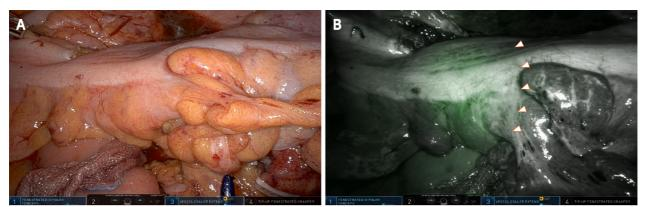

DOI: 10.3748/wjg.v28.i12.1284 Copyright © The Author(s) 2022.

Figure 1 Near infrared fluorescence in conjunction with indocyanine green allowing visualization of the microcirculation before development of the colorectal anastomosis. A: A white light image before visualizing the ischemic zone of the sigmoid colon using excited fluorescence; B: An intraoperative near infrared fluorescence image after visualizing the ischemic zone of the sigmoid colon using excited fluorescence.

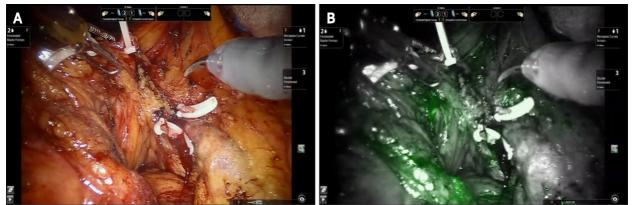

DOI: 10.3748/wjg.v28.i12.1284 Copyright © The Author(s) 2022.

Figure 2 Mapping of additional lymph nodes outside the proposed resection margins to achieve curative radical lymphadenectomy in robot-assisted right hemicolectomy. A: A white light image after D3 Lymphadenectomy around superior mesenteric vessels; B: A near infrared fluorescence image after visualizing the remained lymph nodes after lymphadenectomy using excited fluorescence.

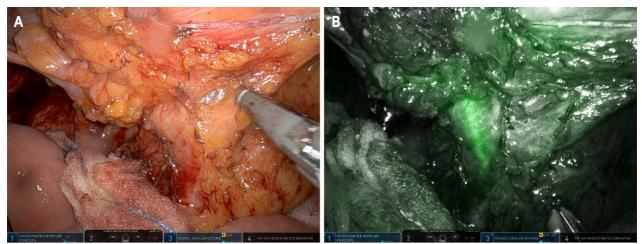

DOI: 10.3748/wjg.v28.i12.1284 Copyright © The Author(s) 2022.

Figure 3 Robot-assisted lymph node dissection around the inferior mesenteric artery with preservation of the left colic artery using near infrared fluorescence imaging. A: Dissection around the root of the inferior mesenteric artery (white light image); B: A near infrared fluorescence image visualizing the left colic artery using excited fluorescence.

Gaishideng® WJG | https://www.wjgnet.com

high tie than low tie, but the intensity of perfusion was similar between high and low ligation of IMA. There are still a lot of questions and debates to be discussed, but we believe that the NIF technique will play an important role in improving the clinical and oncologic outcomes of colorectal surgery.

FOOTNOTES

Author contributions: Bae SU conceived the manuscript, wrote the draft of the manuscript, reviewed and accepted the manuscript.

Conflict-of-interest statement: The authors declare no competing interests.

Open-Access: This article is an open-access article that was selected by an in-house editor and fully peer-reviewed by external reviewers. It is distributed in accordance with the Creative Commons Attribution NonCommercial (CC BY-NC 4.0) license, which permits others to distribute, remix, adapt, build upon this work non-commercially, and license their derivative works on different terms, provided the original work is properly cited and the use is non-commercial. See: http://creativecommons.org/Licenses/by-nc/4.0/

Country/Territory of origin: South Korea

ORCID number: Sung Uk Bae 0000-0002-7876-4196.

S-Editor: Fan JR L-Editor: A P-Editor: Fan JR

REFERENCES

- Bae SU, Baek SJ, Hur H, Baik SH, Kim NK, Min BS. Intraoperative near infrared fluorescence imaging in robotic low anterior resection: three case reports. *Yonsei Med J* 2013; 54: 1066-1069 [PMID: 23709448 DOI: 10.3349/ymj.2013.54.4.1066]
- 2 Son GM, Ahn HM, Lee IY, Ha GW. Multifunctional Indocyanine Green Applications for Fluorescence-Guided Laparoscopic Colorectal Surgery. Ann Coloproctol 2021; 37: 133-140 [PMID: 34102813 DOI: 10.3393/ac.2021.05.07]
- 3 Zocola E, Meyer J, Christou N, Liot E, Toso C, Buchs NC, Ris F. Role of near-infrared fluorescence in colorectal surgery. World J Gastroenterol 2021; 27: 5189-5200 [PMID: 34497444 DOI: 10.3748/wjg.v27.i31.5189]
- 4 Kim HJ, Park JS, Choi GS, Park SY, Lee HJ. Fluorescence-guided Robotic Total Mesorectal Excision with Lateral Pelvic Lymph Node Dissection in Locally Advanced Rectal Cancer: A Video Presentation. *Dis Colon Rectum* 2017; 60: 1332-1333 [PMID: 29112571 DOI: 10.1097/DCR.0000000000936]
- 5 Zhou SC, Tian YT, Wang XW, Zhao CD, Ma S, Jiang J, Li EN, Zhou HT, Liu Q, Liang JW, Zhou ZX, Wang XS. Application of indocyanine green-enhanced near-infrared fluorescence-guided imaging in laparoscopic lateral pelvic lymph node dissection for middle-low rectal cancer. *World J Gastroenterol* 2019; 25: 4502-4511 [PMID: 31496628 DOI: 10.3748/wjg.v25.i31.4502]
- 6 Park SY, Park JS, Kim HJ, Woo IT, Park IK, Choi GS. Indocyanine Green Fluorescence Imaging-Guided Laparoscopic Surgery Could Achieve Radical D3 Dissection in Patients With Advanced Right-Sided Colon Cancer. *Dis Colon Rectum* 2020; 63: 441-449 [PMID: 31996582 DOI: 10.1097/DCR.00000000001597]
- 7 Bae SU, Jeong WK, Baek SK. Intra-operative near-infrared fluorescence imaging for robotic complete mesocolic excision and central vascular ligation in right-sided colon cancer - a video vignette. *Colorectal Dis* 2019; 21: 1459 [PMID: 31398267 DOI: 10.1111/codi.14819]
- 8 Bae SU, Min BS, Kim NK. Robotic Low Ligation of the Inferior Mesenteric Artery for Rectal Cancer Using the Firefly Technique. *Yonsei Med J* 2015; 56: 1028-1035 [PMID: 26069127 DOI: 10.3349/ymj.2015.56.4.1028]
- 9 Bae SU, Min BS, Kim NK. Near infrared fluorescence imaging for real-time assessment of blood flow during totally robotic total mesorectal excision for rectal cancer--a video vignette. *Colorectal Dis* 2016; 18: 313 [PMID: 26663485 DOI: 10.1111/codi.13233]
- 10 Son GM, Kwon MS, Kim Y, Kim J, Kim SH, Lee JW. Quantitative analysis of colon perfusion pattern using indocyanine green (ICG) angiography in laparoscopic colorectal surgery. *Surg Endosc* 2019; 33: 1640-1649 [PMID: 30203201 DOI: 10.1007/s00464-018-6439-y]
- 11 Han SR, Lee CS, Bae JH, Lee HJ, Yoon MR, Al-Sawat A, Lee DS, Lee IK, Lee YS. Quantitative evaluation of colon perfusion after high versus low ligation in rectal surgery by indocyanine green: a pilot study. *Surg Endosc* 2021 [PMID: 34370125 DOI: 10.1007/s00464-021-08673-x]

WJG https://www.wjgnet.com



Published by Baishideng Publishing Group Inc 7041 Koll Center Parkway, Suite 160, Pleasanton, CA 94566, USA Telephone: +1-925-3991568 E-mail: bpgoffice@wjgnet.com Help Desk: https://www.f6publishing.com/helpdesk https://www.wjgnet.com

