



Crowned dens syndrome as a rare cause of anterior neck pain after transurethral resection of the prostate: a case report

Myeong Geun Jeong¹, Bum Soon Park¹, Eun-Seok Son², Jang Hyuk Cho³

¹Keimyung University School of Medicine, Daegu, Korea

²Department of Orthopedic Surgery, Keimyung University Dongsan Hospital, Keimyung University School of Medicine, Daegu, Korea

³Department of Rehabilitation Medicine, Keimyung University Dongsan Hospital, Keimyung University School of Medicine, Daegu, Korea

We describe the case of a 79-year-old man who presented with progressive aggravation of severe axial neck pain and fever 3 days after transurethral resection of the prostate (TURP), despite maintaining neutral neck posture during surgery. Laboratory examination revealed markedly elevated C-reactive protein levels and erythrocyte sedimentation rates. Computed tomography revealed crown-like calcifications surrounding the odontoid process. We diagnosed crowned dens syndrome (CDS) as the cause of acute-onset neck pain after TURP. The patient was treated with nonsteroidal anti-inflammatory drugs for 5 days, and his symptoms resolved completely. CDS is a rare disease characterized by calcific deposits around the odontoid process with acute onset of severe neck pain and restricted motion. Evidence of inflammation on serological testing and fever are typical of CDS. However, the prevalence and pathophysiology of CDS remain unclear. We hypothesized that systemic inflammation after prostate surgery may have induced a local inflammatory response involving calcification around the odontoid process.

Keywords: Inflammation; Neck pain; Odontoid process; Transurethral resection of prostate

Introduction

Crowned dens syndrome (CDS) is a rare condition that presents as acute onset of severe axial neck pain with restricted cervical motion in patients who are elderly [1]. It is characterized by calcific deposits around the odontoid process, creating the appearance of a half-ringed crown [2]. Clinicians tend to conduct many laboratory and imaging tests and even invasive diagnostic procedures before diagnosing CDS. The exact prevalence and pathophysiology of CDS remain unclear [3-5]. CDS resulting in severe axial neck pain with restriction of cervical motion after transure-

thral resection of the prostate (TURP) has not been reported previously.

Case

Ethical statements: This study was approved by the Institutional Review Board (IRB) of Keimyung University Dongsan Hospital (IRB No: DSMC 2021-06-006). Written informed consent was obtained from the patient to participate in the study.

Received: May 27, 2022 • Revised: June 18, 2022 • Accepted: June 26, 2022

Corresponding author: Jang Hyuk Cho, MD, PhD

Department of Rehabilitation Medicine, Keimyung University Dongsan Hospital, Keimyung University School of Medicine, 1095 Dalgubeol-daero, Dalseo-gu, Daegu 42601, Korea

Tel: +82-53-258-7912 • Fax: +82-53-258-7130 • E-mail: rehacho@hanmail.net, jangcho@kmu.ac.kr

Copyright © 2023 Yeungnam University College of Medicine, Yeungnam University Institute of Medical Science

This is an Open Access article distributed under the terms of the Creative Commons Attribution Non-Commercial License (<http://creativecommons.org/licenses/by-nc/4.0/>) which permits unrestricted non-commercial use, distribution, and reproduction in any medium, provided the original work is properly cited.

A 79-year-old man underwent TURP for benign prostate hypertrophy in the urology department of a tertiary hospital. He presented with acute-onset, unbearable, and intractable axial neck pain, which was accompanied by fever, 3 days after surgery. A neutral neck posture was maintained during the TURP, and no neck pain was observed for 2 days after surgery. The patient worked as a driver but had retired 10 years ago. He denied experiencing recent trauma and did not have a history of musculoskeletal illness. His medical history included chronic kidney disease and hypertension. His neck pain had progressively worsened, with marked restriction of neck motion. The patient's body temperature, systolic/diastolic blood pressure, and pulse rate were 38.7°C, 160/90 mmHg, and 100 beats/min, respectively. On physical examination, his cervical motion was found to be restricted in all directions. His laboratory test results were as follows: white blood cell count, 7,360/ μL (range, 4,000–10,000/ μL); neutrophils, 63.4% (range, 39%–73%); C-reactive protein (CRP), 10.6 mg/dL (range, 0–0.5 mg/dL); erythrocyte sedimentation rate (ESR), 59 mm/hr (range, 0–15 mm/hr); procalcitonin, 0.1 $\mu\text{g/L}$ (range, <0.1 $\mu\text{g/L}$); rheumatoid factor, 53.7 IU/mL (range, 0–14 IU/mL); and anticyclic citrullinated peptide, <8.0 U/mL (range, 0–17 U/mL). The patient did not have any neurological deficits but presented with severe neck pain and rigidity during Kernig test.

Cerebrospinal fluid was collected via lumbar puncture and examined for the differential diagnosis of central nervous system infections such as meningitis, but the findings were within the normal range. Although plain radiography revealed spondylosis, the atlantoaxial joint appeared normal, which could not explain the cause of the patient's condition. Computed tomography (CT) of the cervical spine revealed crown-shaped calcium deposits surrounding the odontoid process (Fig. 1). Degenerative osteoarthritis was excluded due to elevated ESR and CRP levels. By integrat-

ing the results of the examinations listed above, we diagnosed CDS as the cause of the acute neck pain after TURP. A short course of nonsteroidal anti-inflammatory medication (aceclofenac, 100 mg/day for 5 days) completely resolved the neck pain and fever. The results of a follow-up serological test performed 5 days after administration of aceclofenac showed no evidence of an inflammatory reaction suggestive of CDS.

Discussion

The calcifications in CDS have been postulated to be composed of calcium pyrophosphate dihydrate or hydroxyapatite [6]. Calcium pyrophosphate deposition disease affects 4% to 7% of the adult population in the United States and Europe [7]. A recent large cross-sectional study indicated a point prevalence of 5.2 per 1,000, an average patient age of 68 years, and 95% male prevalence in the United States [8]. Acute pain attacks often occur after trauma, acute illness, or during a postoperative period [7].

The diagnosis of CDS is based on a combination of clinical symptoms, biological inflammatory markers, radiologic findings, and therapeutic responses [9]. Patients with CDS typically present with acute attacks of severe axial pain and restriction of cervical motion [9]. The C1 and C2 segment includes the odontoid process and provides a large range of cervical rotation; therefore, it is presumed that periodontoid calcifications may provoke neck pain during rotation [10]. The acute inflammatory features of CDS are often accompanied by fever and increased levels of inflammatory markers such as ESR and CRP.

It may be difficult to differentially diagnose CDS from other diseases that present with similar clinical symptoms, such as meningitis, spondylodiscitis, epidural abscess, osteomyelitis, polymyalgia rheumatica, giant cell arteritis, metastatic bone disease, and tumors

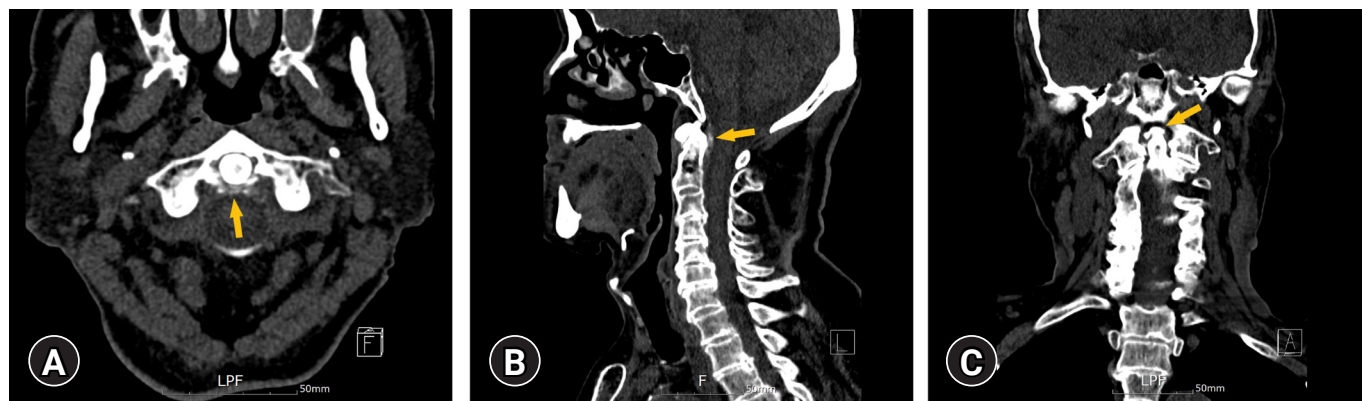

Fig. 1. (A) Axial, (B) sagittal, and (C) coronal computed tomography scans at the C1 and C2 level demonstrate crown-shaped calcium deposits (arrows) at the posterolateral side of the odontoid process.

[2,3]. CT is the gold standard imaging method for identifying periodontoid calcific deposits with a half-ringed appearance [6]. Magnetic resonance imaging (MRI) can reveal inflammatory changes; however, MRI is less effective in showing calcifications than CT imaging [1]. Single-photon emission CT (SPECT) can assist with differential diagnosis in cases with subacute or chronic features, such as degenerative pain [1]. The appropriate treatment for CDS remains debatable; however, its prognosis is generally good. In many cases, a short regimen of anti-inflammatory agents, including nonsteroidal anti-inflammatory drugs, corticosteroids, colchicine, or combination therapy, can alleviate symptoms [11].

The exact prevalence, cause, and pathophysiology of CDS remain unclear. CDS predominantly affects women over 60 years of age [3,4]. Possible risk factors include recent surgery, invasive procedures, trauma, serious illness, and electrolyte abnormalities due to the use of diuretics or from dehydration [4,5]. Some authors have hypothesized reasonable theories regarding the pathogenesis of CDS related to inflammatory reactions [4,6]. CDS may involve phagocytosis of calcifications by inflammatory cells, which can evoke inflammatory responses in the joint [4]. The periodontoid calcifications may mechanically damage nearby structures, which can cause an inflammatory reaction [6]. The production of prostaglandins induced by the calcification may also lead to clinical symptoms of CDS [1].

While recent surgery is known to be a risk factor for CDS, no study has reported CDS development after TURP [1,12]. In previous studies, the occurrence of CDS after surgery included drainage of the subdural hematoma and endoscopic submucosal dissection for gastric cancer [5,13]. We assume that systemic inflammation after TURP may have been the main etiology of CDS in this case. Systemic inflammation due to surgery can trigger CDS, inducing a local inflammatory response in periodontoid calcifications [4]. These inflammatory reactions can cause symptoms attributed to CDS, such as axial neck pain, restricted neck motion, and fever in patients who are elderly. More cases are needed to determine whether these factors are associated with the onset of CDS. Our patient presented with pain 3 days after surgery and denied experiencing any symptoms between the immediate postoperative period and 2 days after surgery. The patient had no specific findings related to his urological surgery; thus, his symptom relief may not have been related to his postoperative recovery.

To the best of our knowledge, this is the first case report of CDS causing severe axial neck pain and fever after TURP. CDS should be considered in the differential diagnosis of patients with unexplained fever and acute onset of axial neck pain after TURP in order to perform appropriate management without unnecessary and aggressive examinations, inappropriate management, or long-term

hospitalization. Although the patient was diagnosed with post-TURP-related CDS, he refused additional evaluations, such as MRI and SPECT, and the absence of such procedures is a limitation of this study. Clinicians should consider the possibility of CDS in patients with calcifications around the odontoid process even if they are asymptomatic at the time of examination after TURP. Appropriate recognition, accurate diagnosis, and prompt management are essential to minimize the impact of this condition and prevent postoperative neck pain in patients who are elderly.

Notes

Conflicts of interest

No potential conflict of interest relevant to this article was reported.

Funding

This research was funded by the Korea Institute of Machinery & Materials with a grant from the Basic Research Program (grant No. NK238D-03).

Author contributions

Conceptualization: MGJ, BSP, ESS; Data curation: MGJ, ESS; Resources: ESS; Software: MGJ; Investigation: BSP; Funding acquisition, JHC; Writing-original draft: MGJ, BSP; Writing-review & editing: JHC.

ORCID

Myeong Geun Jeong, <https://orcid.org/0000-0001-6468-5705>

Bum Soon Park, <https://orcid.org/0000-0003-4350-8229>

Eun-Seok Son, <https://orcid.org/0000-0002-8831-093X>

Jang Hyuk Cho, <https://orcid.org/0000-0001-7916-8428>

References

1. Ledingham D, Cappelen-Smith C, Cordato D. Crowned dens syndrome. *Pract Neurol* 2018;18:57–9.
2. Aouba A, Vuillemin-Bodaghi V, Mutschler C, De Bandt M. Crowned dens syndrome misdiagnosed as polymyalgia rheumatica, giant cell arteritis, meningitis or spondylitis: an analysis of eight cases. *Rheumatology (Oxford)* 2004;43:1508–12.
3. Kohno N, Kobori Y, Yamaguchi S. Crowned dens syndrome associated with bowel cleaning for colonoscopy. *Intern Med* 2017;56:2645–7.
4. Nakano H, Nakahara K, Michikawa Y, Suetani K, Morita R, Matsumoto N, et al. Crowned dens syndrome developed after an endoscopic retrograde cholangiopancreatography proce-

- dure. *World J Gastroenterol* 2016;22:8849–52.
5. Okamoto T, Ikeya T, Fukuda K. Crowned dens syndrome occurring after endoscopic submucosal dissection for early gastric cancer. *Case Rep Gastroenterol* 2021;15:22–7.
 6. Koda R, Tsuchida Y, Yoshizawa K, Suzuki K, Kasai A, Takeda T, et al. Crowned dens syndrome as an initial manifestation of crystalline deposition disease. *Intern Med* 2015;54:2405–8.
 7. Rosenthal AK, Ryan LM. Calcium pyrophosphate deposition disease. *N Engl J Med* 2016;374:2575–84.
 8. Kleiber Balderrama C, Rosenthal AK, Lans D, Singh JA, Bartels CM. Calcium pyrophosphate deposition disease and associated medical comorbidities: a national cross-sectional study of US veterans. *Arthritis Care Res (Hoboken)* 2017;69:1400–6.
 9. Salaffi F, Carotti M, Guglielmi G, Passarini G, Grassi W. The crowned dens syndrome as a cause of neck pain: clinical and computed tomography study in patients with calcium pyrophosphate dihydrate deposition disease. *Clin Exp Rheumatol* 2008;26:1040–6.
 10. Taniguchi A, Ogita K, Murata T, Kuzuhara S, Tomimoto H. Painful neck on rotation: diagnostic significance for crowned dens syndrome. *J Neurol* 2010;257:132–5.
 11. Goto S, Umehara J, Aizawa T, Kokubun S. Crowned dens syndrome. *J Bone Joint Surg Am* 2007;89:2732–6.
 12. Slostad JA, Wild EM, Anderson CM, Ingram C. Intractable neck pain in a patient with newly diagnosed AML: an under-recognized cause of a treatable syndrome. *J Pain Symptom Manage* 2019;57:e3–5.
 13. Tamura R, Takahashi S, Kamamoto D, Horikoshi T, Yoshida K. Crowned dens syndrome occurred in a patient after simple drainage for chronic subdural hematoma: a case report. *NMC Case Rep J* 2016;4:15–7.