



Kidney Research and Clinical Practice

journal homepage: <http://www.krcp-ksn.com>
Contents lists available at ScienceDirect



Case Report

Resolution of uremic tumoral calcinosis in a patient on peritoneal dialysis with long-term low-calcium dialysate treatment



Yaerim Kim, Eunah Hwang*, Sungbae Park

Department of Internal Medicine, Keimyung University School of Medicine, Kidney Institute, Daegu, Korea

ABSTRACT

Article history:

Received 25 May 2014

Received in revised form

12 August 2014

Accepted 3 September 2014

Available online 6 November 2014

Keywords:

Dialysate

Low calcium

Peritoneal dialysis

Phosphate

Uremic tumoral calcinosis

Tumoral calcinosis is a rare complication in uremic patients. An in-depth review of published literature suggests that most patients with uremic tumoral calcinosis do not respond to medical treatment. Here, we report the case of a patient on peritoneal dialysis who presented with infected multifocal masses on both hip joints and was successfully treated by medical intervention. The patient was diagnosed with uremic tumoral calcinosis by physical examination and radiologic imaging, and treated with low-calcium dialysis and a non-calcium phosphate binder, sevelamer, without increasing the dose of dialysis. At the 36-month follow-up, the majority of masses had disappeared and the patient was asymptomatic.

© 2014. The Korean Society of Nephrology. Published by Elsevier. This is an open access article under the CC BY-NC-ND license (<http://creativecommons.org/licenses/by-nc-nd/4.0/>).

Introduction

Tumoral calcinosis is a rare condition characterized by calcium phosphate deposits in subcutaneous soft tissues usually around the joints. The prevalence of uremic tumoral calcinosis in patients undergoing peritoneal dialysis (PD) was estimated by a Japanese study [1] to be 1.6%, roughly equivalent to its prevalence in hemodialysis patients. Although the pathogenesis of uremic tumoral calcinosis is not yet fully understood, it is commonly associated with a buildup of calcium-phosphate product and hyperparathyroidism.

Here, we present the case of a patient on PD in whom severe tumoral calcinosis with infection developed. Near-complete resolution of deposits was achieved following administration of antibiotics, low-calcium dialysate, and sevelamer treatment.

Case report

A 25-year-old man treated with PD for >9 years presented with painful masses on both buttocks and hip joints. The patient

had end-stage renal disease secondary to Schönlein–Henoch purpura, and underwent a kidney transplant 16 years previously. Following gradual deterioration of allograft function, PD had been initiated 7 years after transplantation. The PD schedule comprised four exchanges of 1.5 L dialysate (Perisis, Boryung, Korea) with 3.5 mEq/L calcium. A calcium acetate phosphate binder (2,130 mg) had been added during the past 5 years of PD, and active vitamin D₃ was administered intermittently. The patient was anuric with weekly Kt/V urea values of 1.633.

On admission, physical examination revealed painful nodular masses around both hip joints and buttocks. The masses were firm and lobular with signs of soft-tissue infection. Laboratory findings were as follows: hemoglobin, 7.5 g/dL; total calcium, 9.9 mg/dL; phosphate, 3.7 mg/dL; intact parathyroid hormone (iPTH), 417.6 pg/mL; and C-reactive protein (CRP), 31.2 mg/dL. Microbiologic blood culture results were positive for *Staphylococcus haemolyticus*. Pelvic radiography revealed tumoral calcinosis in both hip joints (Fig. 1). A technetium 99m scan showed increased uptake in both hip joints and shoulders (Fig. 2A).

First-generation cephalosporin was administered, and calcium acetate was replaced with sevelamer, a non-calcium containing phosphate binder. After 1 month, the serum calcium and ionized calcium levels were 10.7 mg/dL and 2.56 mEq/L, respectively. PD fluid was switched to low-calcium dialysate (2.5 mEq/L calcium).

* Corresponding author. Department of Internal Medicine, Keimyung University School of Medicine, 56 Dalsungro, Junggu, Daegu, Korea. E-mail address: eahwang@gmail.com (E Hwang).

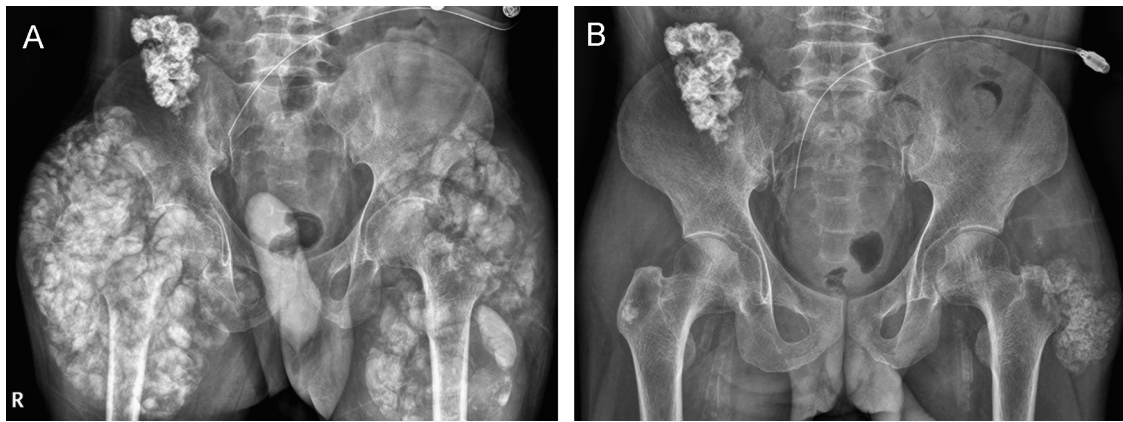

Figure 1. Radiographic images of the patient's pelvis. (A) Massive calcium deposition is evident around both hip joints at the time of admission. (B) Minimal calcium deposition has revealed after 36 months of treatment.

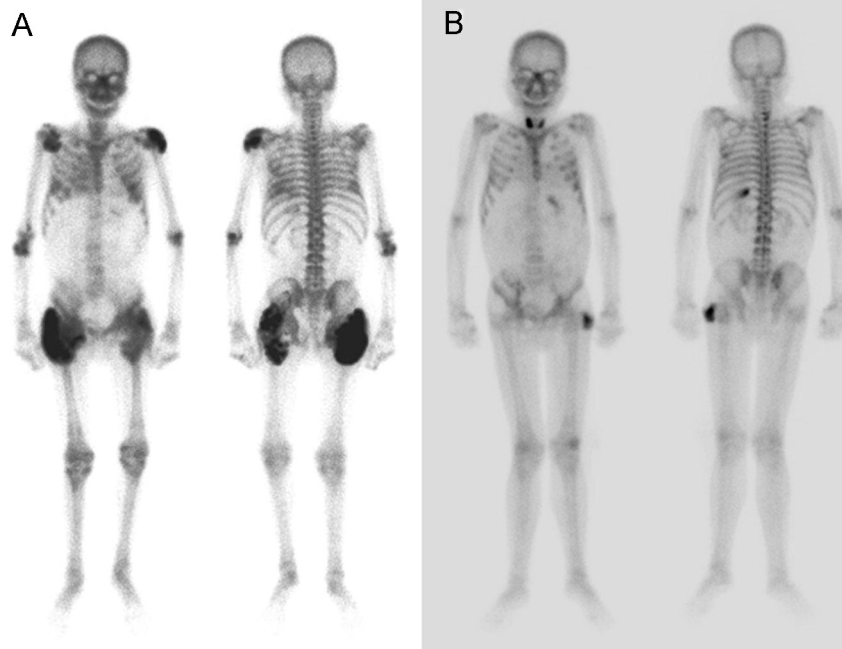

Figure 2. Technetium 99^m bone scans of the patient. (A) Tumoral calcinosis is evident in the left hip joint and both shoulders at the time of admission. (B) Tumoral calcinosis has resolved after 36 months of treatment.

After 12 months, the patient was symptom free and serum calcium levels reduced to 8.8 mg/dL. After 17 months, the patient remained asymptomatic, although serum calcium levels were reduced to 8.5 mg/dL, and iPTH levels were increased to 734.1 pg/mL. Active vitamin D₃ was readministered. Over the following 12 months, serum calcium level remained between 9.2 mg/dL and 10 mg/dL, phosphate level between 4.0 mg/dL and 6.0 mg/dL, and iPTH level < 350 pg/mL. By 36 months, a follow-up bone scan confirmed striking resolution of tumoral calcinosis, with only a small residual lesion near the left femoral head (Fig. 2B).

Currently, the patient is asymptomatic, with serum calcium level of 9.3 mg/dL, serum phosphate level of 5.6 mg/dL, and serum iPTH level of 226 pg/mL (Fig. 3).

Discussion

We presented a case of uremic tumoral calcinosis in a patient undergoing PD with moderate hyperparathyroidism.

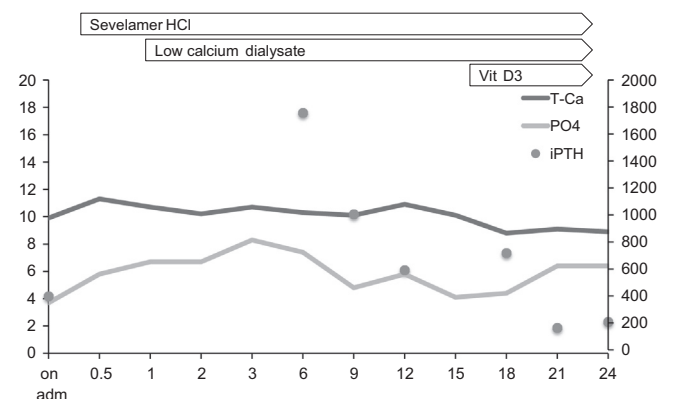

Figure 3. Changes in total calcium, phosphorus, and iPTH according to treatment with low calcium dialysate and sevelamer. adm, admission; Vit D₃, calcitriol; T-Ca, total calcium; PO₄, phosphorus.

In this study, PD was not substituted for, or combined with, hemodialysis. Treatment of tumoral calcinosis, comprising administration of low-calcium dialysate with a non-calcium-containing phosphate binder, resulted in near-complete resolution of pathology.

Uremic tumoral calcinosis is a rare complication in uremic patients. Its etiology is incompletely understood, although increased deposition of calcium-phosphate product secondary to hyperparathyroidism, dialysis vintage, and vitamin D intoxication have been implicated in its pathogenesis [2]. In the patient described here, iPTH level increased to 417.6 pg/mL without an increase in the calcium-phosphate product level beyond $36.6 \text{ mg}^2/\text{dL}^2$, contrary to previous reports by Chu et al [1], in which all of seven cases of uremic tumoral calcinosis were associated high calcium-phosphate product levels. In this instance, however, the dialysis vintage of > 9 years was longer than that previously reported.

Uremic tumoral calcinosis can be unifocal or multifocal, and patients may present with localized swelling, pain, pruritus, ulceration, and infection [3]. Lesions are typically observed around the weight-bearing joints particularly susceptible to excessive wear, such as the shoulders, elbows, and hips. In this case, the predominant manifestation was painful multifocal masses on both hip joints, although a bone scan revealed additional lesions in the patient's shoulders. Upon physical examination, signs of infection were observed around the masses. Hamada et al [3] previously reported that 25% of patients with uremic tumoral calcinosis present with infection.

Several medical and surgical strategies have been considered for the treatment of uremic tumoral calcinosis. Medical treatment consists of a non-calcium phosphate binder, low-calcium dialysate, or increased dose of dialysis. A thorough literature review identified 16 published cases of PD patients with uremic tumoral calcinosis. In all cases, medical treatment was unsuccessful [1]. Chu et al [1] reported that two of seven patients received only medical therapy including a phosphate-restricted diet, a calcium or non-calcium phosphate binder, and intensive dialysis with low-calcium dialysate (2 mEq/L). However, medical therapy was ineffective in all cases. In cases of hemodialysis patients with uremic tumoral calcinosis, daily hemodialysis with a low-calcium dialysate or daily nocturnal

dialysis has been found to effectively decrease and resolve massive tumoral calcinosis [4,5].

Kuriyama et al [6] suggested that combining hemodialysis with PD using a low-calcium dialysate can be effective in patients undergoing PD with tumoral calcinosis. Surgical treatment, including excision of calcific masses or parathyroidectomy in case of severe secondary hyperparathyroidism, is indicated in patients resistant to medical treatment. It is interesting that in the case presented here, near-complete resolution of uremic tumoral calcinosis was observed after 36 months of medical intervention with low-calcium dialysis and sevelamer, a non-calcium phosphate binder.

In conclusion, medical management with low-calcium dialysate and a non-calcium phosphate binder over a prolonged interval can resolve massive uremic tumoral calcinosis in patients with PD.

Conflict of interest

All authors declare no conflict of interest.

References

- [1] Chu HY, Chu P, Lin YF, Chou HK, Lin SH: Uremic tumoral calcinosis in patients on peritoneal dialysis: clinical, radiologic, and laboratory features. *Perit Dial Int* 31:430–439, 2011
- [2] Ibbels LS: The pathogenesis of metastatic calcification in uremia. *Prog Biochem Pharmacol* 17:242–250, 1980
- [3] Hamada J, Tamai K, Ono W, Saotome K: Uremic tumoral calcinosis in hemodialysis patients: clinicopathological findings and identification of calcific deposits. *J Rheumatol* 33:119–126, 2006
- [4] Fernandez E, Montoliu J: Successful treatment of massive uraemic tumoral calcinosis with daily haemodialysis and very low calcium dialysate. *Nephrol Dial Transplant* 9:1207–1209, 1994
- [5] Kim SJ, Goldstein M, Szabo T, Pierratos A: Resolution of massive uremic tumoral calcinosis with daily nocturnal home hemodialysis. *Am J Kidney Dis* 41:E12, 2003
- [6] Kuriyama S, Tomonari H, Nakayama M, Kawaguchi Y, Sakai O: Successful treatment of tumoral calcinosis using CAPD combined with hemodialysis with low-calcium dialysate. *Blood Purif* 16:43–48, 1998