

## Original Article

# Hepatoprotective Activity of Licorice Water Extract against Cadmium-induced Toxicity in Rats

Jong Rok Lee<sup>1</sup>, Sook Jahr Park<sup>1,2</sup>, Hyeung-Sik Lee<sup>3</sup>, Seon Young Jee<sup>1</sup>, Jungcheol Seo<sup>1,2</sup>, Young Kyu Kwon<sup>4</sup>, Taeg Kyu Kwon<sup>5</sup> and Sang Chan Kim<sup>1,2</sup>

<sup>1</sup>College of Oriental Medicine, <sup>2</sup>Research & Development Team for The New Drug of Oriental Medicine (BK21 Program), <sup>3</sup>Department of Clinical Laboratory Science, Daegu Haany University, Gyeongsan, <sup>4</sup>School of Oriental Medicine, Pusan National University, Pusan and <sup>5</sup>Department of Immunology, School of Medicine, Keimyung University, Daegu, Republic of Korea

Licorice is commonly used as a cure for digestive disorders and as a detoxification agent in East Asia. This study investigated the protective effect of licorice water extract against cadmium (CdCl<sub>2</sub>, Cd)-induced liver toxicity in rats. To induce acute toxicity, Cd (4 mg/kg body weight) was dissolved in normal saline and intravenously (i.v.) injected into rats. The rats then received either a vehicle or licorice water extract (50, 100 mg/kg/day) for 3 days, and were subsequently exposed to a single injection of Cd 24 h after the last licorice/vehicle treatment. Alanine aminotransferase (ALT), aspartate aminotransferase (AST) and lactate dehydrogenase (LDH) were significantly increased by Cd treatment. In contrast, pretreatment with licorice reduced ALT, AST and LDH. In histopathological analysis, licorice decreased the central necrosis around central veins, the peripheral hemorrhage around portal triads, the percentage of degenerative hepatic regions (%/mm<sup>2</sup> hepatic parenchyma) and the number of degenerative hepatic cells (N/100 hepatic cells). Licorice also inhibited the increment of Bad (a BH3 domain-containing protein) translocation by Cd in liver cells. These results demonstrate that licorice could have a hepatoprotective effect by inhibiting the translocation of Bad to the mitochondria in Cd-intoxicated rats.

**Keywords:** Licorice–Cadmium–Protective Effect–Liver Toxicity–Bad Translocation

## Introduction

Licorice (*Glycyrrhizae radix*) is one of the oldest and most frequently used botanical treatments in East Asia. Licorice has been recommended for its life-enhancing properties, detoxification and as a cure for digestive disorders and swelling (1). Herbal medicines containing licorice have shown stimulatory effects in immune systems (2,3). Licorice has also been reported to attenuate free radical-induced oxidative damage in the kidney (4)

and prevent carcinogenesis induced by toxicants or hormones (5). Licorice contains flavonoids and pentacyclic triterpene saponins including liquiritigenin, liquiritin, isoliquiritigenin, liquiritin apioside and glycyrrhizin (6). Among these components, glycyrrhizin, which is the major constituent, comprises 4% to 13% of the dried root weight (1). Glycyrrhizin has antiviral (7–9), anticarcinogenic (10,11) and hepatoprotective (12–16) effects. Liquiritigenin, an aglycone of liquiritin, shows cytoprotective effects against cadmium (Cd)-induced toxicity (17) in a rat-derived hepatocyte cell line and hepatoprotective effects against acute injuries induced by acetaminophen (18).

There are approximately 35 heavy metals in our environment. Heavy metals become toxic when they are

For reprints and all correspondence: Jong Rok Lee, College of Oriental Medicine, Daegu Haany University, 165 Sang-dong, Suseong-gu, Daegu 706-828, Republic of Korea. Tel: +82-53-770-2247; Fax: +82-53-768-6340; E-mail: sckim@dhu.ac.kr

© 2007 The Author(s).

This is an Open Access article distributed under the terms of the Creative Commons Attribution Non-Commercial License (<http://creativecommons.org/licenses/by-nc/2.0/uk/>) which permits unrestricted non-commercial use, distribution, and reproduction in any medium, provided the original work is properly cited.

not metabolized, which allows them to accumulate in many organs (19,20). Cd, a common toxic heavy metal, is widely distributed in the environment due to its use in industry (21,22). Acute exposure to Cd causes dysuria, polyuria, chest pain, fatigue and headache (23). Chronic intake of Cd in contaminated food or air produces organ dysfunction as a result of cell death, resulting in pulmonary, hepatic and renal tubular diseases (24). The liver is the most important target organ when considering Cd-induced toxicity because Cd primarily accumulates in the liver (25–27).

We previously reported that licorice-inhibited Cd-induced toxicity *in vitro*, therefore in this study, we tested the effects of licorice *in vivo* by examining its protective effects against Cd-induced toxicity in rats.

## Methods

### Preparation of Licorice Water Extract

Licorice water extract contains high levels of liquiritin, liquiritin apioside, liquiritigenin, isoliquiritin, isoliquiritin apioside and glycyrrhizin (6). Licorice water extract was prepared by boiling 600 g of licorice (Wolsung Pharm., Daegu, Korea) in 5 l of water for 3 h, then filtering the solution through a 0.2 µm syringe filter (Nalgene, USA) and storing it at –20°C until use. The amount of licorice water extract was estimated based on its dried weight after being lyophilized. The yield of lyophilized water extract from licorice was 13%.

### Rats

Rat studies were conducted in accordance with the institutional guidelines for the care and use of laboratory animals. Six-weeks-old Sprague-Dawley rats (140–160 g) were provided by Hyochang Science (Daegu, Korea) and acclimatized for 1 week. Rats were caged in an atmosphere of filtered, pathogen-free air, provided with commercial rat chow (Purina, Korea) and water *ad libitum* and maintained at a temperature between 20 and 23°C with a 12 h light/dark cycle and relative humidity of 50%. To induce acute liver injury, Cd (CdCl<sub>2</sub>, 4 mg/kg body weight) was dissolved in normal saline and intravenously (i.v.) injected into the rats. This dose was selected because it severely elevated plasma alanine aminotransferase (ALT) levels in a previous experiment that evaluated the hepatoprotective activity of GdCl<sub>3</sub>, (28). To evaluate the hepatoprotective effect of licorice, rats were administrated either a vehicle (tap water) or licorice water extract (50, 100 mg/kg) for 3 days and subsequently exposed to a single injection of Cd 24 h after the last licorice/vehicle treatment. Tissue and blood samples were obtained 24 h after Cd exposure.

### Blood Chemistry

At the end of the experimental period, blood was collected by means of a heart puncture and serum was separated by centrifugation. Alanine aminotransferase (ALT), aspartate aminotransferase (AST) and lactate dehydrogenase (LDH) in serum, were assayed using an analysis kit for each respective enzyme according to the manufacturer's instructions (Pointe Scientific Inc., Canton, MI, USA). Assays were read using an automated blood chemistry analyzer (Photometer 5010, Robert Riele GmbH & Co KG, Berlin, Germany).

### Histopathology

The left lateral lobe of the liver was sliced (three slices per rat), and tissue slices were fixed in 10% neutral buffered formalin for 6 h, embedded in a paraplast automatic tissue processor (Citadel 2000, Shandon Scientific, Cheshire, UK), sectioned (4 µm) and stained with hematoxylin and eosin (H&E) stain. The percentage of the degenerative liver region showing central necrosis and peripheral hemorrhage was calculated using image analysis (SIS, Germany) under microscopic examination at 50× magnification (Zeiss, Germany) with the results expressed as %/mm<sup>2</sup> of hepatic parenchyma. Additionally, the number of degenerative cells showing vacuolation or any necrotic process was also calculated using an automated image analysis under microscopic examination at 200× magnification and expressed as N/100 hepatic cells.

### Mitochondrial Bad Assay

Under death friendly condition, Bad (a BH3 domain-containing protein) translocates to mitochondria and induces apoptosis. To examine the effect of licorice on apoptosis in liver tissue, Bad protein in mitochondria was determined by western blot analysis. Mitochondria isolation was conducted using a mitochondria isolation kit (Pierce, USA) according to the manufacturer's instructions. Briefly, 150–200 mg of liver tissue was subjected to Dounce homogenization on ice, and then centrifuged after the addition of the mitochondria isolation reagent provided in the kit. The supernatant was then centrifuged again at 3000g for 15 min at 4°C. Next, the precipitated mitochondrial pellet was washed and the protein content analyzed by BCA protein assay. The expression of Bad was immunochemically monitored using antimouse Bad antibody (Santa Cruz, USA). Bands corresponding to Bad and actin were visualized using ECL western blotting detection reagents (Amersham Biosciences, USA) according to the manufacturer's instructions.

**Table 1.** Effects of licorice on the values of ALT, AST and LDH in serum of experimental animals

Treatment	Survival rate <sup>†</sup> (%)	Weight <sup>††</sup> (Liver/Body)	ALT (IU/L)	AST (IU/L)	LDH (IU/L)
Control	100	0.0510 ± 0.00244	111.9 ± 12.6 <sup>†††</sup>	228.7 ± 22.9	911.2 ± 229.8
Cd alone	60	0.0488 ± 0.00078	1536.0 ± 279.5*	2739.0 ± 346.0*	8564.0 ± 825.8*
Cd + licorice (50 mg/kg)	90	0.0508 ± 0.00141	845.0 ± 112.0**	2236.0 ± 276.8	4027.7 ± 922.3**
Cd + licorice (100 mg/kg)	100	0.0505 ± 0.00149	510.8 ± 144.9**	1253.5 ± 303.9**	3420.7 ± 1168.9**

<sup>†</sup>Survival was recorded 24 h after Cd exposure following the consecutive licorice pretreatment for 3 days. Ten rats per group were used at the beginning. <sup>††</sup>Each liver weight was divided by body weight. <sup>†††</sup>Values represent the mean ± SE (significantly different from vehicle-treated control, \* $p < 0.01$  and significantly different from Cd alone, \*\* $p < 0.01$ ).

## Data Analysis

A one-way analysis of variance procedure was used to assess significant differences among the treatment groups. The Newman–Keuls test was used for comparisons of multiple group means for each treatment for which a significant effect was observed. The criterion for statistical significance was set at  $p < 0.05$  or  $p < 0.01$ .

## Results

### Survival Rates

All control rats were maintained safely for the duration of the experiment. Rats in the licorice treated groups showed increased survival rates of 60%, 90% and 100% when treated with Cd alone, Cd plus 50 mg/kg of licorice and Cd plus 100 mg/kg of licorice, respectively (Table 1). The liver weights of the Cd-treated rats and licorice treated rats were not significantly different from the controls (Table 1).

### Clinical Chemistry

An increase in liver ALT, AST and LDH indicates liver damage. The blood biochemistry showed a protective effect of licorice on Cd-induced liver toxicity. The levels of ALT, AST and LDH activities in the plasma of rats were increased 24 h after a single Cd treatment. Licorice pretreatments at a dose of 50 mg/kg and 100 mg/kg for three consecutive days inhibited the plasma ALT and LDH activities in rats challenged with Cd (Table 1). Licorice at a dose of 100 mg/kg reduced the Cd-increased plasma AST activity (Table 1).

### Histopathological Evaluation

To verify the liver protective effects of licorice against Cd-induced toxicity, the extent of liver damage was examined histopathologically. Healthy control rats showed no pathological changes (Fig. 1A, a), however severe central lobular necrosis around central veins and peripheral hemorrhage around portal triads was observed in the livers of Cd-treated rats (Fig. 1A, b).

These Cd-induced histological changes were reduced by licorice treatment in a dose dependant manner (Fig. 1A, c and d). The percentage of degenerative hepatic regions (%/mm<sup>2</sup> hepatic parenchyma) following Cd treatment was increased to 83.30% compared with the vehicle-treated control rate of 1.42%. In contrast, these regions were decreased to 54.62% and 46.07% in the rats treated with 50 mg/kg and 100 mg/kg of licorice, respectively (Fig. 1B). An increased number of degenerative hepatic cells compared to that of the control samples were also detected after Cd treatment. The numbers of degenerative hepatic cells (*N*/100 hepatic cells) in the control and Cd treatment groups were 3.67 and 51.50, respectively, however, the number of cells in the Cd treatment group was reduced to 36.17 and 32.67 in rats pretreated with 50 mg/kg and 100 mg/kg of licorice, respectively (Fig. 1B).

### Inhibition of Bad Translocation into Mitochondria by Licorice

Bad is localized in the cytosol under normal conditions. In the presence of death-inducing stimuli, Bad translocates to mitochondria and binds to Bcl-2, Bcl-xL and Bcl-w inhibiting their antiapoptotic actions. It promotes apoptosis through the cytochrome *c* release from mitochondria (29,30). Thus, mitochondrial translocation of Bad is an important apoptotic regulatory mechanism. Previously we reported that cell death, as a result of Cd, occurred due to apoptosis involving Bad translocation, and licorice reduced apoptosis by inhibiting translocation of Bad in hepatocyte cell lines (17). To investigate this effect of licorice *in vivo*, we isolated the mitochondrial fraction and conducted western blot analysis. As shown in Fig. 2, we found that Bad translocation into mitochondria was reduced by licorice.

## Discussion

Many toxicants, including chemicals and drugs, induce liver injuries. Some components of licorice have been reported to exhibit hepatoprotective activities. CCl<sub>4</sub>-induced hepatotoxicity is a common model for screening hepatoprotective compounds (31). Glycyrrhizin, a major

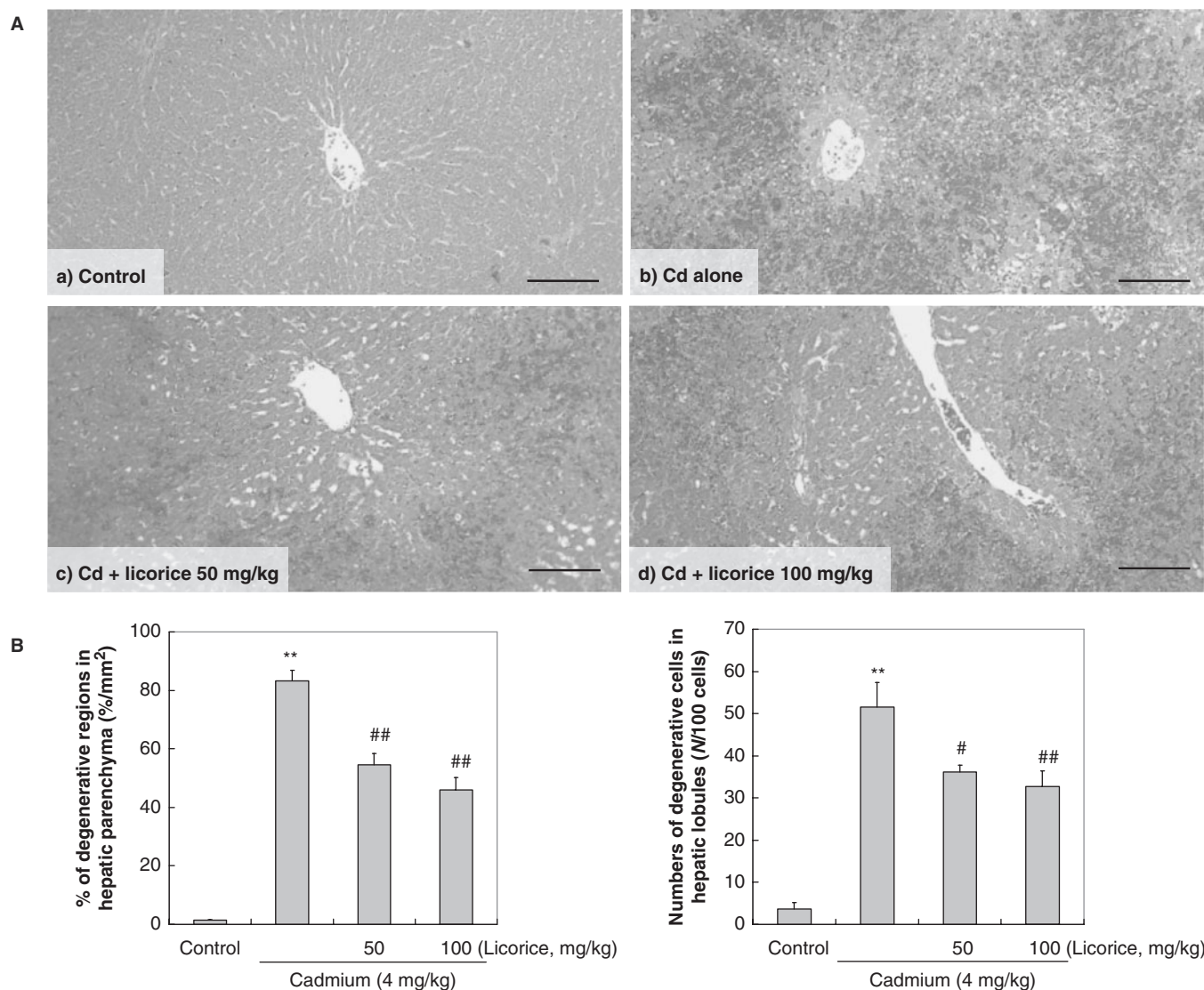

**Figure 1.** Inhibition of hepatic injuries in rats pretreated with licorice. Rats were orally pretreated with licorice (50, 100 mg/kg body weight for 3 days) and exposed to a single injection of Cd (i.v., 4 mg/kg body weight) 24 h after the last licorice/vehicle treatment. A) Hepatic histopathology: The liver sections from healthy control rats (a), Cd alone (b), Cd + licorice (50 mg/kg) (c) and Cd + licorice (100 mg/kg) (d) were stained with H&E (100× or 200×). Scale bars = 20 μm. B) Percentage of the liver degenerative region showing centrilobular necrosis and peripheral hemorrhage was calculated as %/mm² of hepatic parenchyma. The number of degenerative cells showing vacuolation or any necrotic process was calculated as N/100 hepatic cells. Values represent the mean ± SE ( $n=6$ , significantly different from vehicle-treated control, \*\* $p<0.01$  and significantly different from Cd alone, # $p<0.05$ , ## $p<0.01$ ).

component of licorice, is a well-known hepatoprotective compound against  $\text{CCl}_4$ -induced liver injury in rats (14–16).  $18\beta$ -Glycyrrhetic acid, the aglycone found in glycyrrhizin, is also a potent hepatoprotective compound in  $\text{CCl}_4$ -induced hepatotoxicity (12,16). Pretreatment with  $18\beta$ -Glycyrrhetic acid reduced ALT and AST in serum, and also reduced hepatic lipid peroxidation caused by  $\text{CCl}_4$ . Acetaminophen overdose can also induce liver toxicity through CYP2E1-mediated oxidative metabolism. Accumulation of acetaminophen with buthionine sulfoximine leads to severe liver injuries that result in death. Liquiritigenin pretreatment significantly reduced

ALT and LDH activities induced by acetaminophen with or without buthionine sulfoximine in plasma, and also reduced liver necrosis in rats (18).

Heavy metals such as cadmium and lead, which are liver toxicants, are widely distributed in the environment due to their use in industry. Oxidative stress, an important mechanism associated with toxic effects of lead, has been implicated in liver injury associated with lead (32,33). Cd, one of the most common toxic heavy metals, can induce and bind to metallothionein, which concentrates Cd up to 3000-fold (34). Free Cd, which has not complexed with metallothionein, changes the enzyme



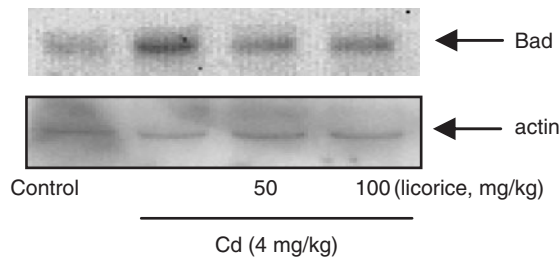

**Figure 2.** The effect of licorice on the levels of Bad protein associated with apoptosis in liver. Pretreatment with licorice inhibited Bad translocation induced by Cd in rats' livers. Rats were orally pretreated with licorice (50, 100 mg/kg body weight for 3 days) and exposed to a single injection of Cd (i.v., 4 mg/kg body weight) 24 h after the last licorice/vehicle treatment. The mitochondrial fractions were isolated using a kit and immunoblotted using Bad antibody.

activity and membrane structure by reacting with the sulfhydryl group of the membrane, resulting in liver injury (35). Liquiritigenin showed hepatoprotective effects against Cd-induced toxicity in a rat-derived hepatocyte cell line (17) and against acute injuries induced by acetaminophen (18). Glycyrrhizin is also beneficial against liver toxicity induced by CCl<sub>4</sub> (14–16), lead acetate (13) and acetaminophen (36). However, glycyrrhizin had no protective effects against Cd-induced hepatotoxicity in rats. Shaikh *et al.* reported that a Japanese drug containing glycine, glycyrrhizin and cysteine has hepatoprotective effects against Cd toxicity and the hepatoprotective effect of this drug is due to glycine not glycyrrhizin (37). In this study, we confirmed the hepatoprotective activity of licorice against Cd-induced toxicity. Based on previous studies, the reported beneficial effects of licorice may be partially due to liquiritigenin, not glycyrrhizin, therefore the protective effects of liquiritigenin on Cd-induced hepatotoxicity needs to be elucidated.

Upon clinical examination, the increase of ALT and AST levels in plasma is considered a biomarker of liver injury (38). When exposed to Cd, the levels of ALT and AST were usually increased, which indicated liver injury. LDH is another index of hepatotoxicity, although the plasma LDH level is relatively insensitive (39). In our study, licorice significantly reduced Cd-induced ALT, AST and LDH levels in plasma.

Generally, Cd-induced hepatopathy shows central lobular necrosis and peripheral hemorrhage (40–42) and the hepatoprotective effects of various agents have been evaluated based on these histopathological changes (43–45). In this study, we confirmed that licorice could dose-dependently inhibit the severe central lobular necrosis around central veins and peripheral hemorrhage around portal triads in Cd-treated rat livers. Licorice also reduced the percentage of degenerative hepatic regions (%/mm<sup>2</sup> hepatic parenchyma) and the number of Cd-increased, degenerative hepatic cells (N/100 hepatic cells).

Oxidative stress is a major cause of Cd-induced toxicity. Dong *et al.* reported that toxic metals, such as CdCl<sub>2</sub> and V<sub>2</sub>O<sub>5</sub>, stimulate inflammatory cytokines in hepatocytes through an oxidative stress mechanism (46). Exposure to CdCl<sub>2</sub> leads to a decrease in the activities of antioxidant enzymes, such as superoxide dismutase and catalase (47), and to an increase in the activity of glutathione *S*-transferase in the liver (48). At the cellular level, Cd depletes glutathione and protein-bound sulfhydryl groups, leading to increased lipid peroxidation and enhanced intracellular oxidized states (49).

In certain pathophysiologic situations, Cd also causes apoptosis and necrotic cell death. Micromolar Cd induces apoptosis irrespective of sulfhydryl deficiency, whereas submolecular Cd, in conjunction with sulfhydryl deficiency, causes non-apoptotic cell death (50). Licorice and liquiritigenin prevented both apoptotic and non-apoptotic cell death induced by Cd (10  $\mu$ M) only or Cd (0.3  $\mu$ M) coupled with buthionine sulfoximine treatments. Specifically, licorice reduced apoptosis via inhibition of Bad protein translocation from cytosol to the mitochondrial membrane (17).

Bad is a pro-apoptotic Bcl-2 protein. That protein locates in cytosol combined with 14–3–3 protein in live cells. When the cells go to death program, what we call apoptosis, the Bad protein is dephosphorylated and translocates into mitochondrial membrane (29,30). This translocation of Bad into mitochondria induces cytochrome *c* release into cytosol from mitochondria, and released cytochrome *c* activates caspase pathway, an important step in apoptotic cell death. In this study, mitochondrial Bad was intensively increased by Cd treatment *in vivo*, implicating the involvement of apoptosis in rat liver injuries. However, Bad translocation into the mitochondria was blocked by licorice.

In conclusion, we clearly confirmed the *in vivo* hepatoprotective effects of licorice against Cd-induced injuries. Inhibition of Bad translocation contributes to the liver protection afforded by licorice.

## Acknowledgements

This work was supported by the Regional Innovation Center Program of the Ministry of Commerce, Industry and Energy through the Research Center for Biomedical Resources of Oriental Medicines at Daegu Haany University, Korea.

## References

1. Wang ZY, Nixon DW. Licorice and cancer. *Nutr Cancer* 2001;39:1–11.
2. Kiyohara H, Matsumoto T, Yamada H. Combination effects of herbs in a multi-herbal formula: expression of Juzen-taiho- to's immuno-modulatory activity on the intestinal immune system. *Evid Based Complement Alternat Med* 2004;1:83–91.
3. Gao XK, Fuseda K, Shibata T, Tanaka H, Inagaki N, Nagai H. Kampo medicines for mite antigen-induced allergic dermatitis

- in NC/Nga Mice. *Evid Based Complement Alternat Med* 2005;2:191–9.
4. Yokozawa T, Cho EJ, Rhyu DY, Shibahara N, Aoyagi K. Glycyrrhizae radix attenuates peroxynitrite-induced renal oxidative damage through inhibition of protein nitration. *Free Radic Res* 2005;39:203–11.
5. Mori H, Niwa K, Zheng Q, Yamada Y, Sakata K, Yoshimi N. Cell proliferation in cancer prevention; effects of preventive agents on estrogen-related endometrial carcinogenesis model and on an *in vitro* model in human colorectal cells. *Mutat Res* 2001;480–1:201–07.
6. Kamei J, Nakamura R, Ichiki H, Kubo M. Antitussive principles of Glycyrrhizae radix, a main component of the Kampo preparations Bakumondo-to (Mai-men-dong-tang). *Eur J Pharmacol* 2003;469:159–63.
7. Crance JM, Scaramozzino N, Jouan A, Garin D. Interferone, ribavirin, 6-azauridine and glycyrrhizin: antiviral compounds active against pathogenic flaviviruses. *Antiviral Res* 2003;58:73–9.
8. Briolant S, Garin D, Scaramozzino N, Jouan A, Crance JM. *In vitro* inhibition of Chikungunya and Semliki Forest viruses replication by antiviral compounds: synergistic effect of interferon-alpha and ribavirin combination. *Antiviral Res* 2004;61:111–17.
9. Ikeda T, Yokomizo K, Okawa M, Tsuchihashi R, Kinjo J, Nohara T, et al. Anti-herpes virus type 1 activity of oleanane-type triterpenoids. *Biol Pharm Bull* 2005;28:1779–81.
10. Shiota G, Harada K, Ishida M, Tomie Y, Okubo M, Katayama S, et al. Inhibition of hepatocellular carcinoma by glycyrrhizin in diethylnitrosamine-treated mice. *Carcinogenesis* 1999;20:59–63.
11. Kobayashi M, Fujita K, Katakura T, Utsunomiya T, Pollard RB, Suzuki F. Inhibitory effect of glycyrrhizin on experimental pulmonary metastasis in mice inoculated with B16 melanoma. *Anticancer Res* 2002;22:4053–8.
12. Jeong HG, You HJ, Park SJ, Moon AR, Chung YC, Kang SK, et al. Hepatoprotective effects of 18beta-glycyrrhetic acid on carbon tetrachloride-induced liver injury: inhibition of cytochrome P450 2E1 expression. *Pharmacol Res* 2002;46:221–7.
13. Rahman S, Sultana S. Chemopreventive activity of glycyrrhizin on lead acetate mediated hepatic oxidative stress and hyperproliferative activity in Wistar rats. *Chem-Biol Interact* 2006;160:61–9.
14. Gumprich E, Dahl R, Devereaux MW, Sokol RJ. Licorice compounds glycyrrhizin and 18beta-glycyrrhetic acid are potent modulators of bile acid-induced cytotoxicity in rat hepatocytes. *J Biol Chem* 2005;280:10556–63.
15. Shibayama Y. Prevention of hepatotoxic responses to chemicals by glycyrrhizin in rats. *Exp Mol Pathol* 1989;51:48–55.
16. Nose M, Ito M, Kamimira K, Shimizu M, Ogihara Y. A comparison of the antihepatotoxic activity between glycyrrhizin and glycyrrhetic acid. *Planta Med* 1994;60:136–9.
17. Kim SC, Byun SH, Yang CH, Kim CY, Kim JW, Kim SG. Cytoprotective effects of Glycyrrhizae radix extract and its active component liquiritigenin against cadmium-induced toxicity (effects on bad translocation and cytochrome-c mediated PARP cleavage). *Toxicology* 2004;197:239–51.
18. Kim YW, Ki SH, Lee JR, Lee SJ, Kim CW, Kim SC, et al. Liquiritigenin, an aglycone of liquiritin in Glycyrrhizae radix, prevents acute liver injuries in rats induced by acetaminophen with or without buthionine sulfoximine. *Chem-Biol Interact* 2006;161:125–38.
19. Trinchella F, Riggio M, Filosa S, Volpe MG, Parisi E, Scudiero R. Cadmium distribution and metallothionein expression in lizard tissues following acute and chronic cadmium intoxication. *Comp Biochem Physiol C Toxicol Pharmacol* 2006;144:272–8.
20. Jarup L, Berglund M, Elinder CG, Nordberg G, Vahter M, Scand J. Health effects of cadmium exposure - a review of the literature and a risk estimate. *Work Environ Health* 1998;24:1–51.
21. Buchet JP, Lauwerys R, Roels H, Bernard A, Bruaux P, Claeys F, et al. Renal effects of cadmium body burden of the general population. *Lancet* 1990;336:699–702.
22. Hare L, Tessier A. Predicting animal cadmium concentrations in lakes. *Nature* 1996;380:430–2.
23. Wittman R, Hu H. Cadmium exposure and nephropathy in a 28-year-old female metals worker. *Environ Health Perspect* 2002;110:1261–6.
24. Patrick L. Toxic metals and antioxidants: part II. The role of antioxidants in arsenic and cadmium toxicity. *Altern Med Rev* 2003;8:106–28.
25. Swiergosz-Kowalewska R. Cadmium distribution and toxicity in tissues of small rodents. *Microsc Res Tech* 2001;55:208–22.
26. Theocharis SE, Margeli AP, Giannakou N, Drakopoulos DS, Mykoniatis MG. Cadmium-induced hepatotoxicity in three different rat strains. *Toxicol Lett* 1994;70:39–48.
27. Theocharis S, Margeli A, Fasitsas C, Loizidou M, Deliconstantinos G. Acute exposure to cadmium causes time-dependent liver injury in rats. *Comp Biochem Physiol C* 1991;99:127–30.
28. Sauer J-M, Waalkes MP, Hooser SB, Kuester RK, McQueen CA, Sipes IG. Suppression of Kupffer cell function prevents cadmium induced hepatocellular necrosis in the male Sprague-Dawley rat. *Toxicology* 1997;121:155–64.
29. Willis SN, Adams JM. Life in balance: how BH3-only proteins induce apoptosis. *Curr Opin Cell Biol* 2005;17:617–25.
30. Bae J, Hsu SY, Leo CP, Zell K, Hsueh AJ. Underphosphorylated Bad interacts with diverse antiapoptotic Bcl-2 family proteins to regulate apoptosis. *Apoptosis* 2001;6:319–30.
31. Recknagel RO, Glende EA Jr, Dolak JA, Waller RL. Mechanisms of carbon tetrachloride toxicity. *Pharmacol Ther* 1989;43:139–54.
32. Pande M, Flora SJS. Lead-induced oxidative damage and its response to combined administration of lipoic acid and Succimers in rats. *Toxicology* 2002;177:187–96.
33. Patra RC, Swarup D, Dwivedi SK. Antioxidant effects of alpha tocopherol, ascorbic acid and L-methionine on lead induced oxidative stress to the liver, kidney and brain in rats. *Toxicology* 2001;162:81–8.
34. Klassen CD, Liu J, Choudhuri S. Metallothionein: an intracellular protein to protect against cadmium toxicity. *Annu Rev Pharmacol Toxicol* 1999;39:267–94.
35. Foulkes EC. *Biological roles of metallothionein*. New York: Elsevier North Holland, 1982, 251–60.
36. Liu J, Liu Y, Mao Y, Klaassen CD. The effects of 10 triterpenoid compounds on experimental liver injury in mice. *Fundam Appl Toxicol* 1994;22:34–40.
37. Saikh ZA, Tang W. Protection against chronic cadmium toxicity by glycine. *Toxicology* 1999;132:139–46.
38. Scheig R. Evaluation of tests used to screen patients with liver disorders. *Prim Care* 1996;23:551–60.
39. Sherlock S, Dooley J. *Diseases of liver and biliary system*. London: Blackwell Science, 2002, 23.
40. Thophon S, Kruatrachue M, Upatham ES, Pokethitiyook P, Sahaphong S, Jaritkuan S. Histopathological alterations of white seabass, *Lates calcarifer*, in acute and subchronic cadmium exposure. *Environ Pollut* 2003;121:307–20.
41. Tzirogiannis KN, Panoutsopoulos GI, Demonakou MD, Hereti RI, Alexandropoulou KN, Mykoniatis MG. Effect of hepatic stimulator substance (HSS) on cadmium-induced acute hepatotoxicity in the rat liver. *Dig Dis Sci* 2004;49:1019–28.
42. Tzirogiannis KN, Panoutsopoulos GI, Demonakou MD, Papadimas GK, Kondyli VG, Kourentzi KT, et al. The hepatoprotective effect of putrescine against cadmium-induced acute liver injury. *Arch Toxicol* 2004;78:321–9.
43. El-Ashmawy IM, Youssef SA. The antagonistic effect of chlorpromazine on cadmium toxicity. *Toxicol Appl Pharmacol* 1999;161:34–9.
44. Horiguchi H, Oguma E, Kayama F, Sato M, Fukushima M. Dexamethasone prevents acute cadmium-induced hepatic injury but exacerbates kidney dysfunction in rabbits. *Toxicol Appl Pharmacol* 2001;174:225–34.
45. Shibasaki T, Matsumoto H, Gomi H, Ohno I, Ishimoto F, Sakai O. Effect of triethylenepentaminehexaacetic acid on the renal damage in cadmium-treated Syrian hamsters. *Biol Trace Elem Res* 1996;52:1–9.
46. Dong W, Simeonova PP, Gallucci R, Matheson J, Flood L, Wang S, et al. Toxic metals stimulate inflammatory cytokines in hepatocytes through oxidative stress mechanisms. *Toxicol Appl Pharmacol* 1998;151:359–66.

47. Jurczuk M, Brzoska MM, Moniuszko-Jakoniuk J, Galazyn-Sidorczuk M, Kulikowska-Karpinska E. Antioxidant enzymes activity and lipid peroxidation in liver and kidney of rats exposed to cadmium and ethanol. *Food Chem Toxicol* 2004;42:429–38.
48. Casalino E, Sblano C, Landriscina V, Calzaretto G, Landriscina C. Rat liver glutathione *S*-transferase activity stimulation following acute cadmium or manganese intoxication. *Toxicology* 2004;200:29–38.
49. Koyu A, Gokcimen A, Ozguner F, Bayram DS, Kocak A. Evaluation of the effects of cadmium on rat liver. *Mol Cell Biochem* 2006;284:81–5.
50. Kim SC, Cho MK, Kim SG. Cadmium-induced non-apoptotic cell death mediated by oxidative stress under the condition of sulfhydryl deficiency. *Toxicol Lett* 2003;144:325–36.

Received October 26, 2006; accepted April 27, 2007

Copyright of Evidence-based Complementary & Alternative Medicine (eCAM) is the property of Oxford University Press / UK and its content may not be copied or emailed to multiple sites or posted to a listserv without the copyright holder's express written permission. However, users may print, download, or email articles for individual use.